Alteration of mitochondrial membrane inner potential in three Italian patients with

megaconial congenital muscular dystrophy carrying new mutations in CHKB gene.

*Silvia Marchet, *Federica Invernizzi, °Flavia Blasevich, *Valentina Bruno, *Sabrina Dusi, *Paola Venco, §Chiara Fiorillo,

§§Giovanni Baranello, ^Francesco Pallotti, *Eleonora Lamantea, °Marina Mora, *Valeria Tiranti, *Costanza Lamperti.

*Medical Genetics-Neurogenetics IRCCS Foundation C. Besta Neurological Institute, Milan, Italy.

§ Department of Neurosciences, Rehabilitation, Ophthalmology, Genetics, Maternal and Child Health, University of Genoa, Italy and Pediatric Neurology and Muscular Disorders Institute Giannina Gaslini Genoa Italy.

^Dept. of Medicine and Surgery, Università degli Studi dell'Insubria Varese Italy.

° Neuromuscular Diseases and Neuroimmunology Unit, IRCCS Foundation C. Besta Neurological Institute, Milan, Italy. §§Infantile Neuropsychiatry Unit, Foundation IRCCS Neurological Institute Carlo Besta, Milan, Italy.

1 Abstract

2 Congenital Muscular Dystrophies (CMDs) are a heterogeneous group of autosomal recessive disorders presenting at birth 3 with psychomotor delay, cognitive impairment, muscle weakness and hypotonia. Here we described an alteration of 4 mitochondrial inner membrane potential and mitochondrial network in cells derived from Italian patients carrying three 5 novel mutations in CHKB gene, recently associated with "megaconial CMD". On the bases of our findings, we hypothesize 6 that the mitochondrial membrane potential alteration, presumably as a consequence of the altered biosynthesis of 7 phosphatidylcholine, could be responsible for the peculiar morphological aspect of mitochondria in this disease and might 8 be involved in the disease pathogenesis.

9 Keywords: CHKB, megaconial CMD, JC-1, mitochondria, membrane phospholipids

10 Abbreviations used in this paper: PI=patient 1, PII=patient 2, PIII=patient3, CMDs= Congenital Muscular Dystrophies,

11 $\Delta \Psi$ m=differential membrane potential, MRC=Mitochondrial Respiratory Chain.

12 1 Introduction

13 CMDs refer to a clinically and genetically wide group of muscular disorders, inherited both as autosomal dominant or 14 recessive trait (1,2), typically manifesting since birth or early infancy with muscle weakness and hypotonia, delay of gross 15 motor development, joint and/or spinal deformities or contractures. Heart involvement could be occasionally present. Three 16 major categories of CMDs are commonly recognized including collagenopathies, merosinopathies and dystroglycanopathies 17 even if a systematic and comprehensive classification is not available. Other rare CMDs do not fit into any of the above 18 reported categories (3). Muscle morphology might be helpful in diagnosis, recognizing quite variable signs of dystrophy or 19 myopathy in different stages of the disorder (4). In the last few years, the so-called "CHKB-related CMDs", rare CMDs 20 characterized by giant mitochondria (OMIM #602541), have been identified in about thirty patients. These disorders were 21 also called "megaconial type CMDs", a term derived from "megaconial myopathy", as reported in 1964 and 1966 by Shy 22 and Gonatas (5, 6) in myopatic children with giant (mega) mitochondria. More recently, Nishino and co-workers (7) 23 described megaconial CMDs in four patients with CMD and altered mitochondria, which were not only gigantic but also 24 peculiarly distributed toward the periphery of muscle fibers, leaving the center devoided of organelles. The authors 25 suggested that mitochondrial enlargement could represent a functional compensation for mitochondrial depletion in the 26 central sarcoplasm, where myofibrillar degeneration occurred. The gene associated to this disorder, identified in a cohort of 27 15 individuals by Mitsuhashi, was CHKB (8). To shed light on the pathogenesis of this disease, we investigated the 28 presence of mitochondrial alterations in myoblasts of our Italian patients cohort, collected from two unrelated families and 29 carrying three new mutations in CHKB gene.

30 2 Material and Methods

Informed consent for morphological, biochemical and genetic studies was obtained from patients' caregivers by the Neurological Institute C. Besta of Milan and the Pediatric Neurology and Muscular Disorders Institute G. Gaslini of Genoa. All procedures followed are in accordance with the ethical standards as formulated in the Helsinki Declaration of 1975 (revised 1983).

35 2.1 Case report

36 Patient 1. PI is an 11 years old girl born at 36 weeks by premature caesarean delivery from unrelated healthy parents. No 37 family history for muscle disease or neurological disorders was documented. The pregnancy was complicated by threat of 38 abortion in the first trimester. The weight at birth was 2350 gr. Since birth she presented psychomotor delay, she could stay 39 seated at 6 months, she could stand up at 16 months, she was able to walk at 30 months with a characteristic anserine gait. 40 Since the first month of life she showed ichtyosis associated with a light increase of IgE, obstinate constipation and 41 pollakiuria without urinary infections. The neurological examination at 14 months showed a global hypotonia associated 42 with hypotrophy in shoulder muscle and weakness. She presented an improvement in motor function without a substantial 43 acquisition of expressive speech since she could only vocalize. At 6 years old, the neurological evaluation showed pectus 44 excavatum, hypotrophic proximal upper limbs muscles, hyposthenic head flexors and lower limbs, diffuse hypotonia, 45 confirmed by computed tomography and by muscle MRI that documented diffused upper legs muscle tropism associated 46 with the increase of adipose tissue. Tendons reflexes of upper limbs were weak. She was not able to stand up from a chair 47 by herself, she could stand up and walk with wide base gait. ECG did not reveal any heart alterations. Brain MRI was 48 normal. EEG presented epileptic anomalies in right occipital lobe and in left frontoparietal lobes in *siesta* however she never 49 presented any crisis. Neuropsychic evaluations by Griffith's scale revealed an important psychomotor development delay

due to cognitive impairment, in fact she understood only simple orders and could not express intelligible words. Blood tests showed normal level of lactate, pyruvate and amino acids, while CK and LDH levels were mildly increased(CK 268 U/L; normal value of 24-150 U/L; LDH 597 U/L; normal value of 230-480 U/L). At present, her general conditions are stable.

53 Patient 2. PI had an older sister presenting the same clinical features. She was born at 40 weeks with uncomplicated 54 pregnancy and delivery. Since the first month of life she presented with ichthyosis, psychomotor delay, cognitive 55 impairment, muscle weakness and hypotonia. She started to walk at 18 months with an serine gait and frequent falls. A 56 difficult to speech was noticed. At 5 years of age a clinical examination demonstrated a global hypotonia, axial and 57 proximal arts hypostenia, swinging gait. She was unable to run and she needed help to stand up. The CK level was increased 58 (944 U/L with normal value of 24-150 U/L) but at 9 years of age she developed a severe dilated cardiomyopathy and died 59 one year later.

60 Patient 3. PIII was a 13 years old girl, born from non-consanguineous, healthy parents, from uneventful full-term 61 pregnancy, presented at birth with hypotonia and congenital neurosensorial deafness. She was able to sit at 1 year of age and 62 to walk at 2 years. She also had profound cognitive impairment with behavioral disturbance and severe speech delay, 63 pronouncing only few words at current age. At age 7 years she manifested first epileptic seizure characterized by vocal 64 spasm, face twitching and subsequent loss of consciousness for few minutes. After ten days a second episode with similar 65 features occurred but was followed by generalized hypertonia, upward gaze and vomiting. EEG recordings confirmed 66 epileptic discharges on left temporal lobe, boosted during sleep. Neurological examination at 9 years of age acknowledged 67 proximal weakness and wasting of limb muscles, waddling gait and hyperlordosis. Tendon reflexes were ubiquitously 68 reduced. She was able to rise from floor with Growers maneuver. Skin alterations were not detected. CK was mildly 69 elevated (180-250 U/L with normal value of 24-150U/L). Lactic acid was within normal range. Cardiac assessment 70 including ultrasound investigation revealed no alterations of heart morphology and function. Brainstem evoked potential 71 confirmed neurosensorial deafness. EMG revealed signs of myopathic involvement. Nerve conduction studies were normal. 72 Muscle MRI performed at age 9 detected generalized hypotrophy and fatty infiltration of lower limbs, particularly evident 73 in quadriceps and in gastrocnemii muscles.

74 **2.2** Laboratory analysis

Fibroblasts from skin biopsies and myoblasts from quadriceps muscular biopsies of patients and healthy controls were grown following standard laboratory procedures (9, 10). DNA was extracted from peripheral blood of PI and PII and from fibroblasts pellet from PIII, using standard methods (11). The coding sequence and flanking intronic regions of 11 exons of CHKB gene were analyzed by PCR amplification. Amplicons were stained with ethidium bromide and visualized on 2% 79 agarose gels, cycle-sequenced using BigDye chemistry 3.1, and run on an ABI 3130XL automatic sequencer (Applied 80 Biosystems). PCR primers and conditions are available upon request. Morphological analysis in skeletal muscle tissues 81 collected from all patients and in cardiac autoptic tissue of PII was carried out using standard histological techniques (12). 82 The reactions for COX and SDH were performed as previously described (13). For immunohistochemical evaluations 83 muscle and heart biopsy specimens were frozen and stored in isopentane cooled in liquid nitrogen. Immunohistochemical 84 staining was performed on 8-um thick cryosections by using primary antibodies direct against α -dystroglycan clone VIA4-85 1 (Merk), LAMP1 (Sigma-Aldrich), LAMP2 clone H4B4 (DSHB), LC3B (Cell Signalling) and p62/SOSTM1 (Sigma-86 Aldrich). For the specific detection and quantification of apoptotic cells, TUNEL assay (Roche) was carried out according 87 to the manufacturer's instructions on skeletal muscular sections of PI and PII and on cardiac sections of PII. Ultrastructural 88 analyses were achieved on glutaraldehyde-fixed muscles biopsies of PI and PII and on the autoptic heart specimen of PII, 89 post-embedded in epoxide resin, as previously described (13). Measurement of the MRC enzymes activity was 90 accomplished by standard spectrophotometric techniques in muscle homogenate of PI and PII (14). Mitochondrial network 91 staining was conducted on fibroblasts of PI and PIII using MitoTracker Red Mitochondrion-Selective probes (Invitrogen) 92 according to manufacturer's instruction. Morphometric analysis (Feret's diameter and circularity) were carried out using 93 ImageJ, an open source Java image processing program inspired by NIH Image. Detection of altered mitochondrial inner 94 $\Delta \Psi m$ in myoblasts of PI and PIII was performed using JC-1 staining kit (Mitochondria staining kit for mitochondrial 95 potential changes detection; Sigma) according to manufacturer's instruction. MitoTracker Red and JC-1 data were expressed 96 by means \pm S.D. Statistical significance of differences was determined by the Student's t test. All determinations were 97 performed in at least 3 replicates for each sample.

98 3 Results

99 We identified a homozygous mutation c.565 568delTTTG/p.Leu188Glyfr*7 in exon 4 in PI and PII inherited from 100 heterozygous parents (Fig.1A) and two different mutations: c.140 146del/p.Arg47Pro fs*21 in exon 1 inherited from the 101 father and c.1066_1067delTG/p.Trp356Val fs*72 in exon 10 inherited from the mother in PIII (Fig.1B). All three mutations 102 had never been described before according to ExAC, Exom variant server, gnomAD databases. Histological examination of 103 patients' muscles biopsies showed high variability of fibers size and increase of connective tissue, several 104 necrotic/regenerating fibers, multiple centralized nuclei and splitting. At histochemical analysis, the COX activity was 105 reduced at the centre of the muscle fibers. Enlarged mitochondria were present at the periphery of the fibers (Fig. 2A, 2C). 106 The same giant mitochondria were present in autoptic heart tissue (Fig. 2B, 2D). Immunohistochemical studies on muscle

107 samples did not show any abnormality. Antibodies directed against principal autophagic epitopes (LAMP1, LAMP2, LC3B

108 and p62) on skeletal and cardiac biopsies did not show any significant increase of tissue expression in patients compared to 109 controls. TUNEL reaction did not identify any apoptotic nuclei in skeletal and heart muscle biopsies. Electron microscopy 110 confirmed the presence of enlarged, vesicular, peripheral mitochondria with few altered cristae in the majority of fibers, 111 disorganized and rarefied myofibrillary apparatus, vesicled sarcoplasmic reticulum and loss of alignment of sarcomeres 112 (Figs.2E, 2F). Spectrophotometric biochemical assays of the respiratory chain complexes activities in the skeletal muscle 113 homogenate (Fig.2G) revealed an important defect in CI. This complex showed a residual activity of about 30% in PI and of 114 about 20% in PII as compared to the average of controls. Citrate synthase activity was normal. Utilizing MitoTracker Red 115 probes, fibroblasts from controls displayed a typical normal filamentous network (Fig 3A) while almost all the fibroblasts of 116 PI and PIII exhibited an altered mitochondrial network, characterized by an organization in extremely numerous small dots 117 (Fig. 3B, 3C). MitoTracker Red fluorescence quantification was performed on confocal images by ImageJ and both 118 circularity (p<0.001 both PII and PIII versus controls) and Feret's diameter (p<0.005 PII versus controls, p<0.001 PIII 119 versus controls) parameters were evaluated (Fig. 3D; 3E). Through the JC-1 dye the vast majority of the myoblasts from 120 controls showed a prevalent red fluorescence (Fig.3F), while there was a diffuse green fluorescence in a great percentage of 121 patients myoblasts (Figs. 3H, 3I). To validate the assay, we treated myoblasts from controls with uncoupling agent 122 valinomycin to induce $\Delta \Psi m$ loss; as expected, treated myoblasts displayed exclusively green fluorescent signals (Fig.3G). 123 Ratio red/green, both in PI and PIII, resulted statistically lower (p < 0.001) as compared to controls (Fig. 3L).

124 4 Discussion

125 We investigated the mitochondrial activities and morphological changes in cell lines and tissues (skeletal muscle and heart) 126 from patients affected by "megaconial CMD" harbouring a homozygous and two compound heterozygous frameshift 127 mutations in CHKB gene. One of the patients died for an acute and severe cardiomyopathy while cardiac assessments 128 revealed no alterations of heart morphology and function in the others two patients. Cardiac involvement is relatively 129 frequent (around 50%) in patients affected by megaconial CMD (15). One patient manifested epileptic seizures and the 130 other two presented with ichthyosis-like skin changes similarly the two siblings studied by Yis in which was underlined the 131 importance of this clinical aspect in the differential diagnosis of CMD (16). We observed a peculiar rearrangement of 132 mitochondrial network and alterations of the mitochondrial inner $\Delta \Psi m$ in patients' derived cells. These observations led us 133 to hypothesize that these findings could be related to an anomalous biosynthesis of phosphatidilcholine. In fact, it has been 134 recently described a new pathogenic pathway for CMDs involving phospholipids metabolism caused by mutation in CHKB. 135 In humans, choline kinase consists of three isoforms, CHKa1, CHKa2 and CHKb, encoded by two separate genes (CHKA 136 and CHKB). CHKB gene is located on chromosome 22 and encodes for a protein, which has a key role in phospholipids

137 biosynthesis. It catalyzes the first step in phosphatidylethanolamine biosynthesis, phosphorylating ethanolamine, and can 138 also act on choline *in vitro*. Nevertheless the pathogenesis of these diseases is still unknown. Some authors supposed a 139 pivotal role of mitophagy because of the decreased number of mitochondria in skeletal muscle that could be due to 140 increased mitochondrial clearance (17, 18). To explore this hypothesis, we tested the available tissues of the patients by 141 immunohistochemistry for P62, LAMP1, LC3 antibodies, validated markers for autophagy (19), but we could not identify 142 any relevant tissue expression. It is known that apoptosis starts with a redistribution of phospholipids in the plasma 143 membrane and that inhibition of phosphatidylcholine synthesis leads to cell cycle arrest at G2 and subsequent apoptosis 144 (20). Moreover, it seems that one cell reaction to metabolic stresses is the shift of the balance of mitochondrial fission and 145 fusion toward the development of mega-mitochondria to acquire resilience to apoptosis (21). Using TUNEL reaction we 146 searched for apoptosis in skeletal and cardiac muscles, but we didn't found any apoptotic nuclei, as previously demonstrated 147 in the mouse model *rmd/rmd* hind limb fresh-frozen muscle sections employing cleaved caspase-3 antibodies (20). The 148 peculiar morphological features characterized by enlarged mitochondria located at the periphery of the fibers strongly 149 suggest an active role of mitochondria in the pathogenesis of this type of dystrophy. We examined in depth this observation 150 evaluating the MRC complexes activity in two of our patients identifying a consistent reduction of CI in their skeletal 151 muscles. Single alterations in CI activity had just been described by Quinlivan et al (22) while other authors reported 152 combined deficiencies involving CI, CIII and CIV (23) or CII and CIV (24). Until now a mild decrease of all OXPHOS 153 complexes was found in the skeletal and cardiac muscles of only one individual (25). The profile of combined deficiencies 154 had been attributed to mtDNA depletion, however the activities of the MRC enzymes are also markedly influenced by the 155 composition of the phospholipids environment of the inner mitochondrial membrane. It had been proved that an increase of 156 mitochondrial membrane phospholipids content lowers the enzymatic activity of electron transport complexes (26). We 157 demonstrated an alteration of the $\Delta \Psi m$ and a consequent alteration of the mitochondrial network on cells of the patients. 158 Our experiments on myoblasts reported a modification in the distribution of the JC-1: the ratio green/red fluorescence signal 159 in myoblasts of patients, indicating an intact $\Delta \Psi m$, was statistically lower in respect to the controls one. MitoTracker Red 160 staining allowed to distinguish between live labelled fibroblasts presenting a preserved tubular mitochondrial network, from 161 that presenting an altered fragmented network. As expected, controls' fibroblasts were more tubular in respect to the 162 patients' fibroblasts that showed several small dots. MitoTracker Red dve is a cationic fluorophore that accumulates 163 electrophoretically into mitochondria in response to the highly negative $\Delta \Psi m$. Because of dissipation of $\Delta \Psi m$ usually leads 164 to mitochondrial fragmentation in healthy cells, we can deduce that network fragmentation observed in the patients' 165 fibroblasts could be consequence of a reduction of the $\Delta \Psi m$. Modifications of the mitochondrial membrane potential were 166 already described in some types of mitochondrial encephalomyopathies such as those due to mutation in TMEM 70, a 167 supposed assembling factors of complex V (27). Mitochondria are dynamic organelles, which continuously fuse and divide 168 and it had just been reported that membrane fusion defect could underlie some dystrophies types (20). We hypothesize that 169 also in fibroblasts and myoblasts from our patients with megaconial CMD the fission/fusion mitochondrial mechanism 170 could be malfunctioning. One of possible cause could be the alteration of the $\Delta\Psi$ m conducting to the formation of giant 171 mitochondria, as observed both by histochemistry and electron microscopy. We believe that our data could show the 172 fundamental role of the altered mitochondrial inner $\Delta \Psi m$, as a consequence of an anomalous biosynthesis of 173 phosphatidilcholine in the CHKB related-CMDs providing useful additional information in the comprehension of the 174 pathogenesis of the disease. The giant mitochondria present in muscle resemble the same scenario observed in the mouse 175 model and in the patients of another human disorder named PKAN (pantothenate kinase-associated neurodegeneration), 176 caused by mutations in the PANK2 gene, coding for the mitochondrial enzyme pantothenate kinase type 2, responsible for 177 the phosphorylation of pantothenate or vitamin B5 in the biosynthesis of co-enzyme A (28). It is an autosomal recessive 178 disorder characterized by dystonia, dysarthria, rigidity, pigmentary retinal degeneration and brain iron accumulation. The 179 hallmark of this disease is the eye of-the-tiger signal in the globus pallidus on T2-weighted MRI (28, 29). It may be possible 180 that the mitochondrial alterations visible both in patients' muscles affected by mutations in CHKB and in PANK2 genes, 181 even if belonging to different metabolic pathways, could be due to a dysfunction in the converging phospholipids 182 biosynthesis steps (30, 31).

183 5 Conclusions

Our data suggest that the mitochondrial alterations observed in three patients affected by megaconial CMDs with mutations in CHKB gene could play a relevant role in the pathogenic mechanism of the disease. The mitochondrial membrane potential alteration, most likely consequence of the altered biosynthesis pathway of phosphatidylcholine, one of the major membrane phospholipid, could be one of the reasons for the peculiar morphology and distribution of mitochondria.

188 Authors contribution

SM performed autophagic and apoptotic analysis, mitochondrial network staining, analyzed the data and drafted the paper. FI performed molecular analysis. FB performed histochemical, immunocitochemical and ultrastructural analysis. VB performed biochemical analysis. SD and PV performed JC-1 staining. CF performed clinical evaluations and provided laboratory documentation of one patient. GB and EL performed clinical evaluations on two patients. MM analyzed morphological data. VT and FP revised the manuscript. CL received funding, designed the research study, performed clinical evaluations, drafted the paper and carefully revised the manuscript.

195 Acknowledgement

- 196 This work was supported by the Pierfranco and Luisa Mariani Foundation of Italy and by the Italian Association Mitocon.
- 197 We acknowledge the "Cell lines and DNA Bank of Paediatric Movement Disorders and Neurodegenerative Diseases" of the
- 198 Telethon Network of Genetic Biobanks, and E-Rare, Genomit project.

199 Conflict of interest

200 Authors have no conflict of interests.

201 References

- 202 1) Pan TC, Zhang RZ, Sudano DG, Marie SK, Bönnemann CG, Chu ML. New molecular mechanism for Ullrich
 203 congenital muscular dystrophy: a heterozygous in-frame deletion in the COL6A1 gene causes a severe phenotype. Am J
 204 Hum Genet. 2003 Aug;73(2):355-69.
- 2) Quijano-Roy S, Mbieleu B, Bönnemann CG, Jeannet PY, Colomer J, Clarke NF, et al. De novo LMNA mutations
 206 cause a new form of congenital muscular dystrophy. Ann Neurol. 2008 Aug;64(2):177-86. doi: 10.1002/ana.21417.
- 3) <u>Kang PB, Morrison L, Iannaccone ST, Graham RJ, Bönnemann CG, Rutkowski A</u>, et al. *Evidence-based guideline* summary: evaluation, diagnosis, and management of congenital muscular dystrophy: report of the guideline development
- subcommittee of the American academy of neurology and the practice issues review panel of the American association of
 neuromuscular & electrodiagnosticmedicine. Neurology. 2015 Mar 31;84(13):1369-78. doi:
 10.1212/WNL.00000000001416.
- 4) Sparks SE, Quijano-Roy S, Harper A, Rutkowski A, Gordon E, Hoffman EP Pegoraro E. Congenital Muscular
- 213 *Dystrophy Overview*. GeneReviews[®]
- 5) Shy GM, Gonatas NK. *Human myopathy with giant abnormal mitochondria*. Science. 1964 Jul31;145(3631):493-6
- Shy GM, Gonatas NK, Perez M. *Two childhood myopathies with abnormal mitochondria*. *I. Megaconial myopathy*. *II. Pleoconial myopathy*. Brain. 1966 Mar;89(1):133-58.
- 7) Nishino<u>I, Kobayashi O, Goto Y, Kurihara M, Kumagai K, Fujita T</u>, et al. *A new congenital muscular dystrophy with mitochondrial structural abnormalities*. <u>Muscle Nerve</u>. 1998 Jan;21(1):40-7.
- 8) <u>Mitsuhashi S, Ohkuma A, Talim B, Karahashi M, Koumura T, Aoyama C</u>, et al. *A congenital muscular dystrophy with* mitochondrial structural abnormalities caused by defective de novo phosphatidylcholine biosynthesis. Am J Hum Genet.
 2011 Jun 10;88(6):845-851. doi: 10.1016/j.ajhg.2011.05.010.
- 222 9) McNeill N, Nasca A, Reyes A, Lemoine B, Cantarel B, Vanderver A, et al. *Functionally pathogenic EARS2 variants*
- 223 <u>in vitro may not manifest a phenotype in vivo.</u> Neurol Genet. 2017 Jul 14;3(4): e162. doi:
 224 10.1212/NXG.00000000000162.
- 225 10) Zanotti S, Gibertini S, Curcio M, Savadori P, Pasanisi B, Morandi L, et al. Opposing roles of miR-21 and miR-29 in
 226 the progression of fibrosis in Duchenne muscular dystrophy. Biochim Biophys Acta. 2015 Jul;1852(7):1451-64. doi:
 227 10.1016/j.bbadis.2015.04.013.
- 11) <u>Tiranti V, Chariot P, Carella F, Toscano A, Soliveri P, Girlanda P</u>, et al. *Maternally inherited hearing loss, ataxia and myoclonus associated with a novel point mutation in mitochondrial tRNASer(UCN) gene*. <u>Hum Mol Genet</u>. 1995
 Aug;4(8):1421-7.
- 231 12) Dubowiz, V. (1985). *Muscle Biopsy, a pratical approach.* 2nd ed. (London: Bail^{li}èreTindall)
- 232 13) <u>Sciacco M, Bonilla E</u>. Cytochemistry and immunocytochemistry of mitochondria in tissue sections. Methods Enzymol.
 233 1996;264:509-21.
- Bugiani M, Invernizzi F, Alberio S, Briem E, Lamantea E, Carrara F, et al. Clinical and molecular findings in children
 with complex I deficiency. Biochim Biophys Acta. 2004 Dec 6;1659(2-3):136-47.
- 236 15) Vanlande rAV, Muiño Mosquera L, Panzer J, Deconinck T, Smet J, Seneca S, et al. Megaconial muscular dystrophy
- 237 <u>caused by mitochondrial membrane homeostasis defect, new insights from skeletal and heart muscle analyses.</u>
- 238 Mitochondrion. 2016 Mar;27:32-8. doi: 10.1016/j.mito.2016.02.001.

- 239 16) Yis U, Baydan F, Karakaya M, HızKurul S, Cirak S. Importance of Skin Changes in the Differential Diagnosis of
- 240 <u>Congenital Muscular Dystrophies.</u> Biomed Res Int. 2016;2016:3128735. doi: 10.1155/2016/3128735.
- 17) <u>Mitsuhashi S</u>, <u>Nishino I</u>. *Phospholipid synthetic defect and mitophagy in muscle disease*. Autophagy.2011
 Dec;7(12):1559-61.
- 243 18) Nishino I. New congenital muscular dystrophy due to CHKB mutations. Rinsho Shinkeigaku. 2013;53(11):1112-3.
- 19) Lebovitz CB, DeVorkin L, Bosc D, Rothe K, Singh J, Bally M, et al. Precision autophagy: Will the next wave of
- selective autophagy markers and specific autophagy inhibitors feed clinical pipelines? Autophagy_2015;11(10):1949-52.
- doi: 10.1080/15548627.2015.1078962.
- 20) Sher RB, Aoyama C, Huebsch KA, Ji S, Kerner J, Yang Y, Frankel WN, et al. A rostrocaudal muscular dystrophy
 caused by a defect in choline kinase beta, the first enzyme in phosphatidylcholine biosynthesis. J Biol Chem. 2006 Feb
 249 24;281(8):4938-48.
- 250 21) Meeusen SL et Nunnari J. How mitochondria fuse. Curr Opin Cell Biol. 2005 Aug;17(4):389-94.
- 22) Quinlivan R, Mitsuahashi S, Sewry C,Cirak S, Aoyama C, Mooore D, t al. <u>Muscular dystrophy with large</u>
 mitochondria associated with mutations in the CHKB gene in three British patients: extending the clinical and pathological
 phenotype. Neuromuscul Disord. 2013 Jul;23(7):549-56. doi: 10.1016/j.nmd.2013.04.002.
- 254 23) Castro-Gago M, , Pintos-Martínez E, Beiras-Iglesias A, Arenas J, Martín MÁ, Martínez-Azorín F. Congenital
- *neurogenic muscular atrophy in megaconial myopathy due to a mutation in CHKB gene.* Brain Dev. 2016 Jan;38(1):167-72.
 doi: 10.1016/j.braindev.2015.05.008.
- 24) Gutiérrez Ríos P, Kalra AA, Wilson JD, Tanji K, Akman HO, Area Gómez E, et al. <u>Congenital megaconial myopathy</u>
 258 <u>due to a novel defect in the choline kinase Beta gene</u>. Arch Neurol. 2012 May;69(5):657-61. doi:
- 259 10.1001/archneurol.2011.2333
- 260 25) Ramírez de Molina A, Gallego-Ortega D, Sarmentero-Estrada J, Lagares D, Gómez Del Pulgar T, Bandrés E, García-
- Foncillas J, Lacal JC. *Choline kinase as a link connecting phospholipid metabolism and cell cycle regulation: implications in cancer therapy*. Int J Biochem Cell Biol. 2008;40(9):1753-63. doi: 10.1016/j.biocel.2008.01.013.
- 263 26) Shaikh SR, Sullivan EM, Alleman RJ, Brown DA, Zeczycki TN. Increasing mitochondrial membrane phospholipid
- *content lowers the enzymatic activity of electron transport complexes*.Biochemistry_2014 Sep 9;53(35):5589-91. doi:
 10.1021/bi500868g.
- 266 27) Diodato D, Invernizzi F, Lamantea E, Fagiolari G, Parini R, Menni F, et al. Common and novel TMEM70 mutations in
 267 a cohort of Italian patients with mitochondrial encephalocardiomyopathy. JIMD Rep. 2015;15:71-8. doi:
 268 10.1007/8904 2014 300.
- 269 28) <u>Hayflick SJ, Westaway SK, Levinson B, Zhou B, Johnson MA, Ching KH, Gitschier J</u>. *Genetic, clinical, and* 270 *radiographic delineation of Hallervorden-Spatz syndrome*. N Engl J Med_2003 Jan 2;348(1):33-40.
- 271 29) <u>Gregory A</u>, <u>Polster BJ</u>, <u>Hayflick SJ</u>. *Clinical and genetic delineation of neurodegeneration with brain iron* 272 *accumulation*. J Med Genet_2009 Feb;46(2):73-80. doi: 10.1136/jmg.2008.061929.
- 273 30) Lamari F, Mochel F, Sedel F, Saudubray JM. *Disorders of phospholipids, sphingolipids and fatty acids biosynthesis:*
- 274 toward a new category of inherited metabolic diseases. J Inherit Metab Dis. 2013 May;36(3):411-25. doi: 10.1007/s10545 275 012-9509-7. Review.
- 31) Brunetti D, Dusi S, Giordano C, Lamperti C, Morbin M, Fugnanesi V et al. <u>Pantethine treatment is effective in</u>
 <u>recovering the disease phenotype induced by ketogenic diet in a pantothenate kinase-associated neurodegeneration mouse</u>
- 278 *model.* Brain. 2014 Jan;137(Pt 1):57-68. doi: 10.1093/brain/awt325.
- 279

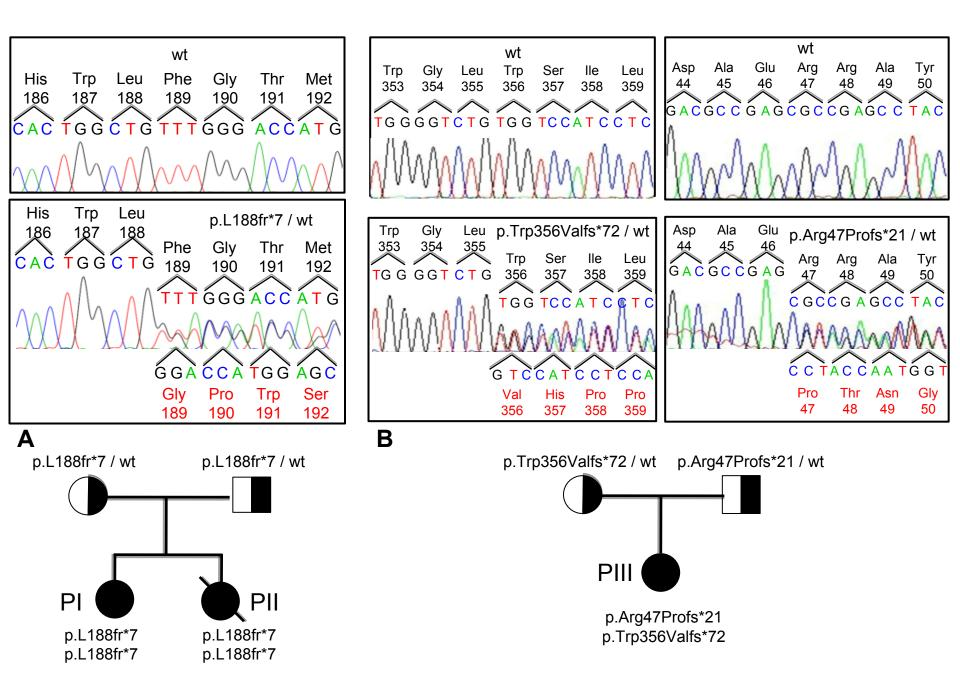

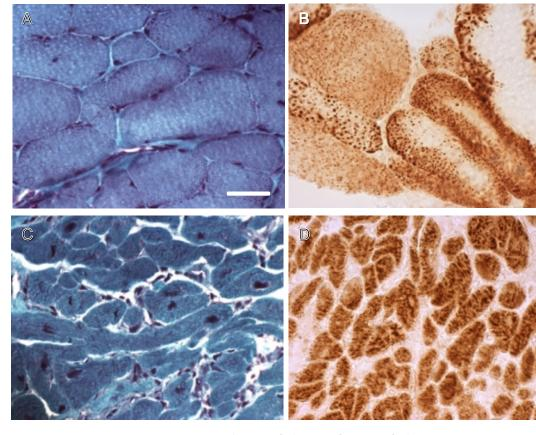

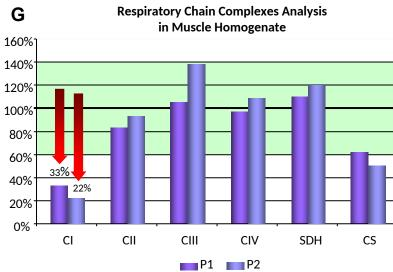



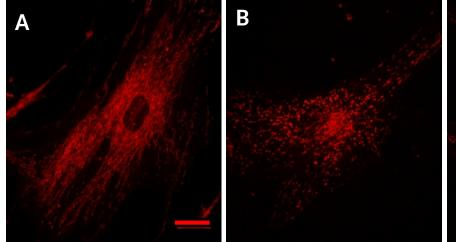

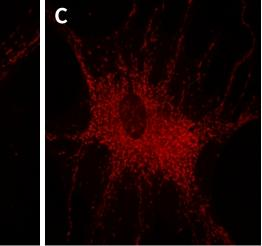

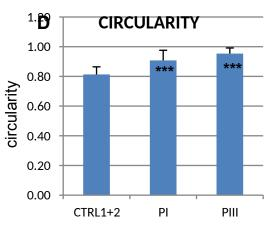

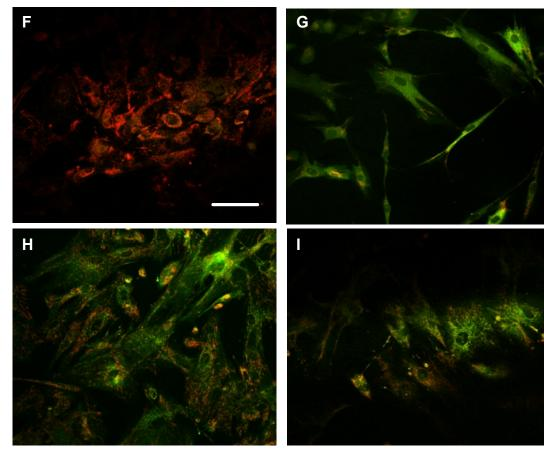

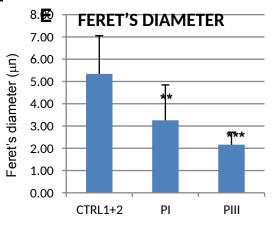

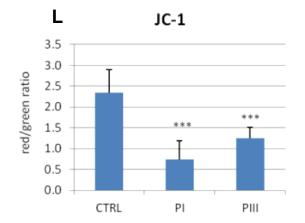

LEGENDS FOR FIGURES

Fig. 1.

Electropherograms of the DNA genomic region encompassing the CHKB gene mutations and pedigrees of PI, PII (Fig.A) and PIII (Fig.B). The mutation c.565_568delTTTG/p.Leu188Glyfr*7 in exon 4, homozygous in PI and PII, was heterozygous in both parents. PIII harbored two different mutations c.140_146del/p.Arg47Pro fs*21 in exon 1 inherited from the father and c.1066_1067delTG/p.Trp356Val fs*72 in exon 10 inherited from the mother .

Fig. 2.

Slides of muscle biopsy from PI and cardiac biopsy from PII stained for Gomori trichrome (Fig. A, Fig. C) and COX (Fig. B, Fig. D) showed large mitochondria. In the muscle, mitochondria were often at the periphery of the fibers with central areas devoid of activity. Scale bar 40 μ m. Electron microscopy on skeletal muscle of PII (Fig. E) and PI (Fig. F) showed enlarged mitochondria particularly at the periphery of fibers. In the insert (Fig,3) an example of normal mitochondria. Scale bar 1 μ m. Spectrophotometric biochemical assays of the MRC complexes activities in the skeletal muscle homogenate from both PI and PII (Fig.G) revealed an important defect in CI: CI in PI showed a residual activity of about 30%, in PII of about 20% in respect to the average of controls (more marked line in the graph, the green shaded area represents the normal range of activities calculated as mean±s.d.); the activities of the other complexes and of the enzyme citrate synthase (CS) were normal.

Figure 3

Mitochondrial network. MitoTracker Red staining underlined a normal threadlike mitochondrial network in fibroblasts from controls (Fig.3A), and an altered, fragmented network in fibroblasts from PI (Fig.3B) and PIII (Fig.3C). Scale bar 30 µn. Histograms displaying morphometric quantifications of circularity (Fig.3D) and Feret's diameter (Fig.3E) in fibroblasts stained with MitoTracker Red supported this observation. Student's T test was performed on 3 experiments' mean. ** p value<0,005, *** p value<0,001.

Mitochondrial membrane potential (\Delta \Psi m). Representative confocal immunofluorescence images of JC-1 staining on myoblasts from controls (F), PI (H), PIII (I) and on myoblasts from controls treated with valinomycin (G). Red fluorescence, sign of preserved $\Delta \Psi m$, was observed in almost all non-treated controls, whereas several myoblasts, as well as valinomycin treated cells, displayed green fluorescent signals, index of mitochondrial membrane depolarization. Scale bar 100 μm . (L) Histogram showing that myoblasts from patients presented a higher number of cells with green fluorescence than controls. Student's T test performed on 3 experiments' mean (CTRL vs PI; CTRL vs PIII). *** p value<0,001