## [For RESEARCH section]

# Summary justice or the King's will? The first case of formal facial mutilation from Anglo-Saxon England

Garrard Cole<sup>1,\*</sup>, Peter W. Ditchfield<sup>2</sup>, Katharina Dulias<sup>3,4</sup>, Ceiridwen J. Edwards<sup>2,3</sup>, Andrew Reynolds<sup>1</sup> & Tony Waldron<sup>1</sup>

Received: 17 October 2019; Revised: 17 January 2020; Accepted: 4 February 2020

#### **ABSTRACT**

Intentional facial disfigurement is documented in archaeological contexts around the world. Here, the authors present the first archaeological evidence for intentional facial mutilation from Anglo-Saxon England—comprising the removal of the nose, upper lip and possible scalping—inflicted upon a young adult female. The injuries are consistent with documented punishments for female offenders. Although such mutilations do not appear in the written record until the tenth century AD, the instance reported here suggests that the practice may have emerged a century earlier. This case is examined in the context of a wider consideration of the motivations and significance of facial disfigurement in past societies.

Keywords: Britain, Anglo Saxon, palaeopathology, facial mutilation, law codes

#### Introduction

There is extensive evidence for intentional and accidental mutilation of the human cranium in both past and modern societies. Archaeological traces of specific, pre-meditated injuries include decapitation—either pre-, peri- or post-mortem—modification of the teeth and trepanation, while unforeseen trauma can result from accidents and interpersonal violence (Mays 1996; Stuckert & Kricun 2011; Geldof 2015; Nikolić *et al.* 2017). This evidence covers a long timespan, from Dynastic Egypt to modern times, with locations spanning the

<sup>&</sup>lt;sup>1</sup> Institute of Archaeology, University College London, UK

<sup>&</sup>lt;sup>2</sup> Research Laboratory for Archaeology, School of Archaeology, University of Oxford, UK

<sup>&</sup>lt;sup>3</sup> Department of Biological and Geographical Sciences, University of Huddersfield, UK

<sup>&</sup>lt;sup>4</sup> Department of Archaeology, University of York, UK

<sup>\*</sup> Author for correspondence: \(\simeg \text{tcrngco@ucl.ac.uk}\)

Far East, Asia, North and South America, the Middle East, Africa and Europe (Sperati 2009, with qualifying comments from van der Graaf 2009). Sperati (2009) notes that while mutilation was commonly applied to the limb extremities and the head, the face served as a brutally obvious medium for marking out certain individuals. The human face is not only defined by the morphology of underlying bone, muscle and fat, but also by soft tissues, such as those forming the ears, nose and lips. These all serve to make each face distinct, facilitating social communication and allowing the expression of emotions.

The widespread and long-established practice of facial mutilation is also evidenced by early attempts at plastic surgery. Damage to the nose by whatever means—punishment, fighting, duelling or by accident—led to early attempts at both aesthetic and total reconstruction to try to restore the appearance of the face (Mazzolo & Marcus 1983; Lupo 1997; for a comprehensive review, see Arora *et al.* 2017). Documentary evidence suggests that the earliest such operations seem to have taken place in India (Brain 1988; Tewari & Shukla 2005), where, following the ideas of Sushruta recorded *c.* 600 BC, surgeons used flaps of cheek and forehead skin to reconstruct the nose. The success of the operation must have been variable, given the opportunity for infection. The first published account of the operation in the West—in 1794 in the *Gentleman's Magazine*—was accompanied by an illustration of a patient whose nose had been successfully restored (BL 1794).

While there is some archaeological evidence for the intentional mutilation of limbs (Brothwell & Møller-Christensen 1963; Fernandes *et al.* 2017), there is limited evidence for facial mutilation probably because it may have only affected soft tissues without leaving traces on the skeleton. Early twentieth-century excavations of a Romano-British site at Lowbury Hill in Berkshire (Atkinson 1916) revealed an individual with supposedly mutilated facial bones. This interpretation should, however, be treated with caution, as the taphonomic effects on skeletal material were not fully understood at this time. Possible evidence of scalping has been reported at the Romano-British sites of Wroxeter and St Albans (Barker 1981; Mays & Steele 1996). Although the former may be a potential example of frontal scalping, the latter is now considered to have resulted from post-mortem defleshing due to the large number (>90) of presumed cut marks over the surface of the skull (Niblett 1999). Anglo-Saxon examples of skulls with cuts to the head and face are also known; for example, from Eccles in Kent and Maiden Castle in Dorset. The random nature of these injuries, however, is best explained as the result of fighting with edged weapons, or as the result of an attack on a defenceless person (Brothwell 1971; Wenham 1989).

A post-AD 1600 mutilated skull from Eustace Street in Dublin exhibits probable traumatic loss of the nose (Carty 2015), but it appears to have been cleaved in more than one plane, and thus the example fits better into a 'non-specific' category of mutilation (Carty 2015: 3 & 11). Evidence for removal of the external ear is less forthcoming, probably because the pinnae could readily be removed by a sharp knife blade without leaving traces on the underlying bone. Although one example is reported in skeleton 171 from the Late Anglo-Saxon cemetery at North Elmham in Norfolk (Wade-Martins 1980: 365–67), the event seems to have comprised more than a simple ear removal by a sharp, bladed weapon, as part of the temporal bone had also been removed. This action would probably have been fatal due to damage to the middle meningeal blood vessels and exposure of brain tissue. Another putative case is reported at medieval Jewbury in York, in which multiple unhealed cuts using a heavy sharpbladed weapon are reported on the skull of a young female. The ears may have been cut through, but probably not through prime intent, as the location and distribution of the wounds suggest attempted decapitation (Lilley et al. 1994; McComish 2000). In contrast, this article considers the case of a human cranium that exhibits evidence for specific and intentional facial mutilation in the form of total removal of the nose and partial removal of the upper lip, along with possible frontal scalping.

## The Oakridge cranium: archaeological context and dating

The cranium under investigation was recovered in the 1960s during rescue excavations prior to housing development at Oakridge, in Basingstoke, England (Figure 1). Restricted archaeological intervention was permitted, with limited recording of archaeological features and the incomplete recovery of finds, with the exception of a carefully excavated well and a Romano-British burial. The presence of Iron Age pottery sherds and features consistent with hut circles suggest an extended period of occupation (Oliver 1993). The burial was discovered by accident during mechanical excavation of a drainage inspection pit. An additional cranium—our Oakridge individual—was recovered from the spoil, but was not analysed at the time. The unprovenanced nature of the cranium means that we do not know whether it derived from a complete body, or whether the head had been removed, perhaps for the purposes of display prior to burial.

Examination of the cranium for the present article showed that it had not been cleaned and its interior, orbits, nasal cavity and tooth sockets were filled with a distinctive fine, dark brown sandy silt, free of chalk or flint inclusions. This allowed the cranium to be associated with a specific feature exposed on the east side of the drainage pit. The parent chalk geology, with a

thin rendzina soil cover, resulted in variable sized chalk flecks/lumps in all other feature fills at the site (Oliver 1993), and Mary Oliver, the original excavator and site supervisor, is confident that the cranium derived from this feature (M. Oliver *pers. comm.*). Figure 2 shows the cleaned cranium. Radiocarbon dating of the cranium provides an uncalibrated date of 1173±24 years BP at 95.4 per cent confidence (OxA-26646: AD 776–899 (87.3 per cent confidence) and AD 920–946 (8.1 per cent confidence); see the online supplementary material (OSM) for full details), dating the individual to the middle to late Anglo-Saxon period.

## Osteological assessment: age at death, biological sex and evidence of trauma

Osteological analysis provides the following results (for full details, see the OSM). The cranium is generally well preserved, with the exception of the ectocranial surface of the occipital bone and both surfaces of the left and right parietals, in close proximity to the parieto-occipital suture. Here, there is widespread surface degradation, suggesting that this part of the cranium had been affected by different taphonomic conditions, possibly including water flow (Knüsel & Carr 1995).

The cranium is clearly that of a young person (Figure 3). The only *in situ* erupted tooth is a left first maxillary molar, which was lightly worn. The third molars are visible in the maxilla, partially erupting from their crypts; all other sockets are present, but with their associated teeth lost post-mortem. The baso-sphenoid suture was just starting to fuse, but the temporo-occipital and parieto-occipital sutures were completely unfused. In combination, these features indicate a developmental age of around 15–18 years (Al Qahtani 2008; Alhazmi *et al.* 2017).

The cranium has rounded features, with prominent frontal bossing, a gracile zygomatic arch and a sharply defined supra-orbital margin. Although these characteristics are typical of females, young males may also exhibit such features prior to full expression of sexually dimorphic traits. Given the young age of the individual, and the absence of the pelvis, it was not possible to estimate with confidence the sex of the individual based on morphological traits (Ferembach *et al.* 1980; Buikstra & Ubelaker 1994). Rather, ancient DNA analysis of the cranium reveals that the individual was female (see the OSM). Isotopic ratios of strontium (87Sr/86Sr) and oxygen (18O/16O) have become a widely used tool in archaeological and forensic sciences for provenancing skeletal tissues (Chenery *et al.* 2010; Makarewicz & Sealy 2015). Strontium and oxygen isotope analysis of the tooth enamel, along with carbon and

nitrogen isotopic analysis of dentine collagen, suggests that the woman was probably nonlocal, although it was not possible to identify a probable region of origin (see the OSM). The cranium exhibits clear evidence of peri-mortem trauma (Figure 2) in the facial region. First, there is a linear cut on the medial left frontal bone with a V-shaped profile, oriented obliquely to the right when facing the cranium. Second, the removal of sediment revealed exposed trabecular bone at the base of the nasal aperture, cutting through the cortical bone in front of the maxillary central incisor sockets. The anterior nasal spine is also missing. The trabecular zone is surrounded by a margin of sharply defined cortical bone, especially at the base of the nasal aperture. The lower left and right lateral margins of the nasal aperture are also truncated. Overall, there appear to be one or more straight cuts through the nasal margin from midway up the nasal aperture through the anterior nasal spine to the prosthion evidence consistent with slicing cuts from a knife (Lewis 2008). Close examination of the lateral aspect revealed a sharp, V-shaped nick on the left side of the nasal aperture. The cut through the lips was made at a slightly different angle to that through the nasal margins. This suggests that at least two cuts were made to inflict the injuries (Figure 4), indicating intent, rather than an accidental blow, and restraint while the injuries were inflicted. There can be little doubt that the victim died at the time—or soon after—the traumatic event.

The edges of the wound are sharp with no signs of remodelling that would indicate survival, for even a few days afterwards. The injury to the individual's nose could have been sufficient to cause her death, as the wound would probably have damaged the network of arteries in the back of her nose. Two plexuses of arteries supply the nose with blood (Pope & Hobbs 2005). The anterior one, known as Kiesselbach's plexus, is responsible for the majority of nose-bleeds, with bleeding easily controlled by applying pressure. Injury to the posterior, or Woodruff's, plexus tends to cause bleeding down the throat, and can only be controlled by packing the rear of the nasal structures above the soft palate—a procedure unlikely to have been known to Anglo-Saxon practitioners. In the present case, the nasal wound probably caused profuse bleeding from the posterior plexus, leading to death by choking. Whether her death resulted directly from the mutilation or from other injuries, however, is unknowable in the absence of the post-cranial skeleton. Alternatively, the wounds may have been inflicted during the interval between the victim's death and final deposition, while the bone was still in fresh condition.

The cut observed across the forehead may be related to the formal removal of the nose, to scalping, or to removal of the individual's hair. Elsewhere, archaeological evidence for scalping has been observed in the form of multiple small cuts circling the cranium (Axtell &

Sturtevant 1980), but both the skill of the person performing the operation and the nature of the blade used probably contribute to the presence, or otherwise, of skeletal traces. A long, narrow iron blade, for example, will likely leave a different trace to a shorter, broader flint blade (Greenfield 2002). Scalping may also be partial rather than complete.

In summary, the cranium presented here belongs to a young, female of around 18 years of age possibly of non-local origin. She exhibits a sharp force wound cut obliquely across her forehead—possibly caused by a knife—and two mutilating cuts on her face: one through the upper and lower parts of the bony nasal aperture, and the other through the bone alveolar bone anterior to the upper central incisors. The lateral and posterior aspects of the cranium have been damaged by post-depositional changes.

## Landscape context

The Oakridge cranium was located approximately 80m south of the boundary between a detached part of the parish of Basing in the Hundred (an Anglo-Saxon supra-local territory) of Basingstoke and the tithing of Chineham. The latter was itself a detached part of the parish of Monk Sherborne, which, as of 1831, was in the neighbouring Hundred of Chuteley (Page 1911: 113) (Figure 5). In the Domesday Survey of 1086 (DB Hampshire 23: 10; Williams & Martin 2002: 107), Chineham was an estate in its own right, and originally part of the Hundred of Basingstoke. Chineham's location in the centre of that district inspires confidence in the antiquity of the boundaries within.

Basing and Basingstoke were significant places by the time the Oakridge mutilation occurred, evidenced by the element common to both place-names. Basing is a name of so-called '-ingas' type, meaning 'people of Basa' (Ekwall 1960: 30). It is possible, using such evidence, to identify 'tribal' groupings and territories dating to at least the seventh or eighth century AD, if not earlier, particularly in this part of central southern England (Eagles 2018: 167–69). Such groups were probably headed by families who, by a process of competition and allegiance, formed the basis for the kingdom of Wessex. The important sixth- and seventh-century AD Anglo-Saxon elite centre at Cowdery's Down (Millett & James 1983) was situated only two kilometres to the south-east of Oakridge, also within Basingstoke Hundred. By at least the tenth century, Basing itself had become a royal manor. It featured in the will of King Eadred (AD 946–955), who bequeathed to his mother Queen Eadgifu (Tollerton 2011: 92). It is only by AD 1086, that Basingstoke appears to have succeeded Basing as the key settlement in the district (Hinton 1986: 162).

If the Oakridge Iron Age site was visible as an earthwork during the Anglo-Saxon period, then its use as a point of reference for setting out a local boundary can easily be envisaged—a phenomenon that has been commonly observed elsewhere. The placing of the cranium, if indeed it relates to the boundary, suggests that the boundary is of at least ninth- or tenth-century AD date, possibly earlier. This aspect broadly aligns with a series of boundary burials recorded elsewhere (Reynolds 2009a) that suggest the presence of defined local territories from the seventh and eighth centuries AD onwards, and offers an alternative view to that which considers local land units as being predominantly tenth- and eleventh-century formations (Hooke 1998: 68). We can be sure, on the basis of this evidence combined, that the Oakridge cranium lay very close to an ancient boundary.

## An Anglo-Saxon outcast?

The Oakridge cranium is perhaps best explained by considering the nature of the injuries sustained by the victim in combination with the topographical setting of the find. Although the radiocarbon date encompasses a documented battle at Basing between Vikings and Anglo-Saxons in AD 871, there is nothing to suggest that this isolated cranium relates to that event.

Isolated human interment forms a recognised category of burial in Anglo-Saxon England, and is a particular feature of the Christian period from the seventh century AD onwards. While pre-Christian (fifth to seventh centuries AD) communities in England appear to have buried individuals marked out by 'deviant' mortuary rites at the edges of their community cemeteries (Reynolds 2009b), it later became common practice to bury certain individuals in isolated locations away from 'normal' community cemeteries. This practice drew partly upon extant notions of liminal places as suitable repositories for social outcasts, but recognising the Christian binary notions of 'good' and 'evil' that were subsequently realised in a landscape setting. Large-scale execution cemeteries also emerge during the later seventh and eighth centuries AD (Reynolds 2009a), continuing into the twelfth century AD and indeed later (Walker *et al.* 2020). These sites therefore suggest that isolated burials are the result of local, rather than supra-local community actions.

Written descriptions of boundary markers (charters) and archaeological evidence both attest the practice of placing certain individuals on the boundaries of local land units. While textual sources allude to a tenth-century AD horizon for individual burials in England, radiocarbon dating of excavated examples suggest a late sixth- or seventh-century AD origin for the

practice (Reynolds 2009b: 209–18). Written descriptions of boundaries, however, only proliferate from the tenth century AD onwards.

It is notable that isolated burials are a long-lived phenomenon, with explicitly documented examples regarding suicides and other social outcasts in particular known from as late as the early modern period (Reynolds 2009b: 217). Although instances of the practice are widespread, two local examples illustrate the point. Approximately 10km south-east of Oakridge, an Anglo-Saxon charter from AD 1046 for an estate at Hoddington (Sawyer 1968: cat. no. 1013) records a 'heathen burial' as one of its boundary markers. An earlier (AD 973–974) charter for an estate at Crondall, 20km east of Oakridge, explicitly refers to the burial of a person marking the boundary, noting "where Ælfstan lieth in a heathen [i.e. outcast] burial" (Sawyer 1968: cat. no. 820). The Oakridge cranium is particularly significant as it uniquely exhibits evidence for formal trauma inflicted upon an individual, in combination with a liminal setting. Given that only the cranium was recovered, it may be that the head had been removed from the body as part of the punishment, perhaps for the purposes of display—as evidenced elsewhere in Anglo-Saxon England (Reynolds 2009b: 273–74).

## Mutilation in the Anglo-Saxon legal context

Anglo-Saxon written sources provide insights into the range of mutilations encountered in a judicial/punitive setting and, in some instances, their motivations. The removal of the hands and feet on account of theft is first noted in the seventh-century AD law code of King Ine of Wessex (AD 688–725) (I 18 and 37; Attenborough 1922). Amputation of the hand for theft, this time from the church, also appears in King Alfred's (AD 871–899) law code (Alf 6; Attenborough 1922), while the same code states that castration was the punishment for a slave who rapes another slave (Alf 25.1; Attenborough 1922). The second law code of Athelstan (AD 924–939) prescribed cutting off a moneyer's hand should he mint base or light coins (II Ath 14.1; Robertson 1925). The sources become more relevant to the Oakridge find, however, with King Edmund's (AD 921–946) third law code, which lists scourging, removal of the scalp and mutilation of the little finger in combination as the penalty for thieving slaves (III Edm 4; Robertson 1925). King Edgar's (AD 959–975) third law code lists removal of the tongue for making false accusations (III Edg 4; Robertson 1925). In relating the miracles of St Swithun of Winchester, the tenth- and eleventh-century AD writer Lantfred, however, recalls an otherwise unattested law of King Edgar for thieves, which required that the transgressor be

tortured at length by having his eyes put out, his hands cut off, his ears torn off, his nostrils carved open and his feet removed; and finally, with the skin and hair of his head shaved off, he would be abandoned in the open fields (Wormald 1999: 25).

The Laws of Edward and Guthrum (of probable late tenth century AD date) refer to unspecified mutilating and maiming of a criminal (E&G 10; Robertson 1925). King Aethelred's (AD 978–1016) first law code dictates branding for slaves found guilty at judicial ordeal (I Ath 2; Robertson 1925). His fourth code provides a further instance of hand amputation for striking false coins (IV Ath 5.3; Robertson 1925), as does King Cnut's (AD 1016–1035) second law code (II C 8.1; Robertson 1925), which also decrees the cutting out of the tongue for false accusation (II C 16; Robertson 1925) and removal of the hands or feet for theft (II C 30.4; Robertson 1925). Of particular relevance is a further clause in Cnut's second code that prescribes the removal of the eyes, nose, ears, upper lip and scalp for a 'greater crime' than theft (II C 30.5; Robertson 1925). Clause 32.1 goes on to decree branding for a slave guilty at trial by ordeal, clause 36 requires removal of the hand for swearing a false oath, while clause 53 stipulates the removal of the nose and ears in the case of a woman accused of adultery. With specific regard to the types of injury found on the Oakridge cranium, the legal corpus indicates that mutilation of the head was a particular punishment limited to slaves, adulteresses and those committing particularly heinous offences.

## **Concluding remarks**

Violent punishment is a gruesome means by which societies exercise power over their citizens (Amussen 1995), and ritual mutilation, like execution, has been a feature of many societies for millennia (Skinner 2014). Mutilation was intended not to kill, but rather to humiliate or disable, and was meted out as punishment for crimes that did not warrant the death penalty. Mutilation can involve amputation of a limb or cutting off parts of the face, the ears or the nose (Sperati 2009; Mavroforou *et al.* 2014). In the latter case, the victim would literally 'lose face' (Groebner 1995). In some cultures, mutilation of the nose was reserved for females as this destroyed their beauty (Skinner 2015); when practised on men, as an alternative to genital mutilation, it was seen as especially debasing (van Eickels 2004), although many may have preferred it to the alternative. There are even hagiographic reports of self-mutilation—usually by nuns—as a means of preventing sexual assault by invaders (Sperati 2009).

The nose itself is particularly significant, as it is the most prominent facial feature. When the nose is deliberately mutilated, or when social difficulties arise for people affected by diseases such as leishmaniasis, tumours and other conditions that may modify or destroy the normal appearance of the nose, concepts of dehumanisation or divine punishment may have been invoked (Ashmead 1903; Friedman 1972). The importance of the nose to human faces is reflected in the long-established practice of physically removing them from statues of people no longer in favour or power (Amussen 1995; Kyle 1998; Varner 2001, 2004). The significance of normal facial appearance is also reflected in ancient codes of law, which introduced many forms of bodily mutilation as punishment for various crimes, including amputation of one or both hands and the slicing or removal of noses, ears and lips. The young woman whose remains were found at Oakridge was probably not born or raised locally, but we can say no more about her place of origin, or how she came to be in this part of southern England. Although the skeletal evidence taken in isolation permits multiple possible explanations for the trauma, the combined strands of evidence discussed above lead us to conclude that this is a case of deliberate facial mutilation, with possible scalping or, more probably, removal of the hair. The specificity of the wounds strongly suggests that her mutilation was punitive, either at the hands of a local mob marking her perceived offence by established custom, or by local administrators applying legal prescription. In either scenario, the woman—or at least her head—was then outcast to the limit of the local territory. As noted above, the isolated nature of the cranium perhaps indicates punishment at the most local level.

In conclusion, this article presents new and early evidence for Anglo-Saxon facial mutilation. While injuries of the kind exhibited on the Oakridge cranium only appear in the written record in the tenth century AD, the case reported here suggests that the practice may have emerged a century earlier. Irrespective of the circumstances behind the incident, this case appears to be the first archaeological example of this particularly brutal form of facial disfigurement known from Anglo-Saxon England.

## Acknowledgements

The authors would like to thank David Allen, Curator of Archaeology, Hampshire Cultural Trust, for permitting destructive analysis of the specimen; Mary Oliver for discussing the original excavation; Tom Higham, Oxford University, for assistance with the radiocarbon sampling; Stuart Laidlaw, UCL, for photographic assistance; and the AEON EarthLAB,

University of Cape Town, South Africa, for strontium analysis. The authors would also like to thank the two anonymous reviewers for their helpful and constructive comments.

The authors would also like to acknowledge the contribution of Stuart Laidlaw, departmental

photographer and lecturer at the UCL Institute of Archaeology. Sadly, Stuart passed away in November 2019, having been a member of staff there since 1979.

## **Funding statement**

Funding was provided by The Leverhulme Trust via a Doctoral Scholarship Scheme entitled 'Genetic Journeys into History: the Next Generation' and grant RPG-388, and by the John Fell OUP Research Fund (112/247). The genetic research was funded by the NBAF Pilot Scheme, grant NBAF685, awarded to the Research Laboratory for Archaeology, University of Oxford.

## **Supplementary material**

To view supplementary material for this article, please visit XXXX

## References

Alhazmi, A., E. Vargas, J.M. Palomo, M. Hans, B. Latimer & S. Simpson. 2017.

Timing and rate of spheno-occipital synchondrosis closure and its relationship to puberty.

PloS ONE 12: e0183305. https://doi.org/10.1371/journal.pone.0183305

AL QAHTANI, S.J., M.P. HECTOR & H.M. LIVERSIDGE. 2014. Accuracy of dental age estimation charts: Schour and Massler, Ubelaker and the London Atlas. *American Journal of Physical Anthropology* 154: 70–78.

AMUSSEN, S.D. 1995. Punishment, discipline, and power: the social meaning of violence in early modern England. *Journal of British Studies* 34: 1–34.

Arora, D., C. Mohan, P. Bhardwaj, Sadhna & A. Srivastava. 2017. History of

Rhinoplasty. International Journal of Advanced & Integrated Medical Sciences 2: 40–43.

ASHMEAD, A.S. 1903. Testimony of the Huacos (mummy-grave) potteries of Old Peru.

Proceedings of the American Philosophical Society 42: 378–96.

ATKINSON, D. 1916. *The Romano-British site on Lowbury Hill in Berkshire*. Reading: University College Reading.

ATTENBOROUGH, F.L. 1922. *The laws of the earliest English kings*. Cambridge: Cambridge University Press.

AXTELL, J. & W.C. STURTEVANT. 1980. The unkindest cut, or who invented scalping. *The William and Mary Quarterly* 37: 451–72. https://doi.org/10.2307/1923812

BARKER, P. 1981. Wroxeter Roman city excavations 1966–1980. London: Department of the Environment.

BL. 1794. Hindu rhinoplasty. *The Gentleman's Magazine* 64: 891–92.

BRAIN, D.J. 1998. The early history of rhinoplasty. Facial Plastic Surgery 9: 81-88.

BROTHWELL, D. 1971. Forensic aspects of the so-called Neolithic skeleton Q1 from Maiden Castle, Dorset. *World Archaeology* 3: 233–41.

BROTHWELL, D. & V. MØLLER-CHRISTENSEN. 1963. Medico-historical aspects of a very early case of mutilation. *Danish Medical Bulletin* 10: 21–25.

BUIKSTRA, J.E. & D.H. UBELAKER. 1994. *Standards for data collection from human skeletal remains* (Arkansas Archeological Survey Research Series 44). Fayetteville: Arkansas Archaeological Society.

CAM, H. 1944. *Liberties and communities in medieval England*. Cambridge: Cambridge University Press.

CARTY, N. 2015. 'The halved heads': osteological evidence for decapitation in medieval Ireland. *Papers from the Institute of Archaeology* 25: 1–20.

CHENERY, C., G. MÜLDNER, J. EVANS, H. ECKARDT & M. LEWIS. 2010. Strontium and stable isotope evidence for diet and mobility in Roman Gloucester, UK. *Journal of Archaeological Science* 37: 150–63. https://doi.org/10.1016/j.jas.2009.09.025

EAGLES, B. 2018. From Roman civitas to Anglo-Saxon shire: topographical studies on the formation of Wessex. Oxford: Oxbow.

EKWALL, E. 1960. *The Oxford dictionary of English place-names* (4<sup>th</sup> edition). Oxford: Clarendon.

FEREMBACH, D., I. SCHWINDEZKY & M. STOUKAL. 1980. Recommendations for age and sex diagnoses of skeletons. *Journal of Human Evolution* 9: 517–49. https://doi.org/10.1016/0047-2484(80)90061-5

FERNANDES, T., M. LIBERATO, C. MARQUES & E. CUNHA. 2017. Three cases of feet and hand amputation from medieval Estremoz, Portugal. *International Journal of Palaeopathology* 18: 63–68.

FRIEDMAN, L.W. 1972. Amputations and prostheses in primitive cultures. *Bulletin of Prosthetics Research* 10: 105–38.

GELDOF, M.R. 2015. 'And describe the shapes of the dead': making sense of the archaeology of armed violence, in L. Tracy & K. deVries (ed.) *Wounds and wound repair in medieval culture*: 57–80. Leiden: Brill.

GREENFIELD, H.J. 2002. Distinguishing metal (steel and low-tin bronze) from stone (flint and obsidian) tool cut marks on bone: an experimental approach, in J.R. Mathieu (ed.) *Experimental archaeology: replicating past objects, behaviors and processes* (British Archaeological Reports International Series 1035): 35–54. Oxford: British Archaeological Reports.

GROEBNER, V. 1995. Losing face, saving face: noses and honour in the late medieval town. *History Workshop Journal* 40: 1–15.

HINTON, D. 1986. The place of Basing in mid-Saxon history. *Proceedings of the Hampshire Field Club and Archaeological Society* 42: 162–63.

HOOKE, D. 1998. *The landscape of Anglo-Saxon England*. Leicester: Leicester University Press.

KNÜSEL C.J. & G.C. CARR. 1995. On the significance of the crania from the River Thames and its tributaries with comment by Richard Bradley. *Antiquity* 69: 162.

https://doi.org/10.1017/S0003598X00064395

472: 3102–106.

KYLE, D.G. 1998. Spectacles of death in ancient Rome. London: Routledge.

LEWIS, J.E. 2008. Identifying sword marks on bone: criteria for distinguishing between cut marks made by different classes of bladed weapons. *Journal of Archaeological Science* 35: 2001–8.

LILLEY, J.M., G. STROUD, D.R. BROTHWELL & M.H. WILLIAMSON. 1994. *The Jewish burial ground at Jewbury*. York: Council for British Archaeology.

LUPO, G. 1997. The history of aesthetic rhinoplasty: special emphasis on the saddle nose. *Aesthetic Plastic Surgery* 21: 309–27.

MAKAREWICZ, C.A. & J. SEALY. 2015. Dietary reconstruction, mobility, and the analysis of ancient skeletal tissues: expanding the prospects of stable isotope research in archaeology. *Journal of Archaeological Science* 56: 146–58. https://doi.org/10.1016/j.jas.2015.02.035

MAVROFOROU, A., K. MALIZOS, T. KARACHIALOS, K. CHATZITHEOFILOU & A.D.

GIANNOUKAS. 2014. Punitive limb amputation. *Clinical Orthopaedics and Related Research* 

MAYS, S.A. 1996. Healed limb amputations in human osteoarchaeology and their causes: a case study from Ipswich, UK. *International Journal of Osteoarchaeology* 6: 101–13.

MAYS, S. & J. STEELE. 1996. A mutilated human skull from Roman St Albans, Hertfordshire, England. *Antiquity* 70: 155–61.

MAZZOLO, R.F. & S. MARCUS. 1983. History of total nasal reconstruction with particular emphasis on the folded forehead flap technique. *Plastic and Reconstructive Surgery* 72: 408–14.

MCCOMISH, J. 2000. The medieval Jewish cemetery at Jewbury, York. *Jewish Culture and History* 3: 21–30.

MILLETT, M. & S. JAMES. 1983. Excavations at Cowdery's Down, Basingstoke, Hampshire, 1978–81. *Archaeological Journal* 140: 151–279.

NIBLETT, R. 1999. *The excavation of a ceremonial site at Folly Lane, Verulamium* (Britannia Monograph Series 14). London: Society for the Promotion of Roman Studies.

NIKOLIĆ, V., S. SAVIĆ, V. ANTUNOVIĆ, S. MARINKOVIĆ, C. ANDRIEUX & I. TOMIĆ. 2017.

Decapitation in reality and fine art: a review. Forensic Science International 280: 103–12.

OLIVER, M. 1993. Excavation of an Iron Age and Romano-British settlement site at Oakridge, Basingstoke, Hampshire 1965–6. *Proceedings of the Hampshire Field Club and Archaeological Society* 48: 55–94.

PAGE, W. 1911. A history of the county of Hampshire volume 4. Oxford: Oxford University Press.

POPE, L.E.R. & C.G.L. HOBBS. 2005. Epistaxis: an update on current management. *Postgraduate Medical Journal* 81: 309–14. https://doi.org/10.1136/pgmj.2004.025007

REYNOLDS, A. 2009a. *The emergence of Anglo-Saxon judicial practice: the message of the gallows*. Aberdeen: The Centre for Anglo-Saxon Studies University of Aberdeen.

– 2009b. *Anglo-Saxon deviant burial customs*. Oxford: Oxford University Press.

ROBERTSON, A.J. 1925. *The laws of the kings of England from Edmund to Henry I.* Cambridge: Cambridge University Press.

SAWYER, P.H. 1968. *Anglo-Saxon charters: an annotated list and bibliography* (Royal Historical Society Guides and Handbooks 8). London: Royal Historical Society.

SKINNER, P. 2014. The gendered nose and its lack: 'medieval' nose-cutting and its modern manifestations. *Journal of Women's History* 26: 45–67.

– 2015. Marking the face, curing the soul? Reading the disfigurement of women in the later Middle Ages, in N.K. Yoshikawa (ed.) *Medicine, religion and gender in medieval culture*: 181–201. Suffolk: Boydell & Brewer.

SPERATI, G. 2009. Amputation of the nose through history. *Acta Otorhinolaryngologica Italica* 29: 44–50.

STUCKERT, C.A. & M.E. KRICUN. 2011. Case study: a case of bilateral forefoot amputation from the Romano-British cemetery of Lankhills, Winchester, UK. *International Journal of Paleopathology* 1: 111–16.

TEWARI, M. & H.S. SHUKLA. 2005. Shushruta: 'the father of Indian surgery'. *Indian Journal of Surgery* 67: 229–30.

TOLLERTON, L. 2011. Wills and will-making in Anglo-Saxon England. Woodbridge: Boydell & Brewer.

VAN DE GRAAF, R.C. 2009. Some remarks on the revival of rhinoplasty in Europe in the early nineteenth century. *Acta Otorhinolaryngolica Italica* 29: 226–27.

VAN EICKELS, K. 2004. Gendered violence: castration and blinding as punishment for treason in Normandy and Anglo-Norman England. *Gender & History* 16: 588–602.

VARNER, E.R. 2001. Punishment after death: mutilation of images and corpse abuse in ancient Rome. *Mortality* 6: 45–64.

2004. Mutilation and transformation: damnatio memoriae and Roman imperial portraiture.
 Leiden: Brill.

WADE-MARTINS, P. 1980. *Excavations at North Elmham Park*. Gressenhall: Norfolk Archaeological Unit.

WALKER, K.E., S. CLOUGH & J. CLUTTERBUCK. 2020. *A medieval punishment cemetery at Weyhill Road, Andover, Hampshire*. Andover: Cotswold Archaeology.

WENHAM, S.J. 1989. Anatomical interpretations of Anglo-Saxon weapon injuries, in S.C.

Hawkes (ed.) *Weapons and warfare in Anglo-Saxon England* (Oxford University Committee for Archaeology Monographs 21): 123–39. Oxford: Oxford University Press.

WILLIAMS, A. & G.B. MARTIN. 2002. *Domesday Book: a complete translation*. London: Penguin.

WORMALD, P. 1999. The making of English law: King Alfred to the twelfth century. Volume 1: legislation and its limits. Oxford: Blackwell.

YORKE, B. 1995. Wessex in the early Middle Ages. Leicester: Leicester University Press.

## Figure captions

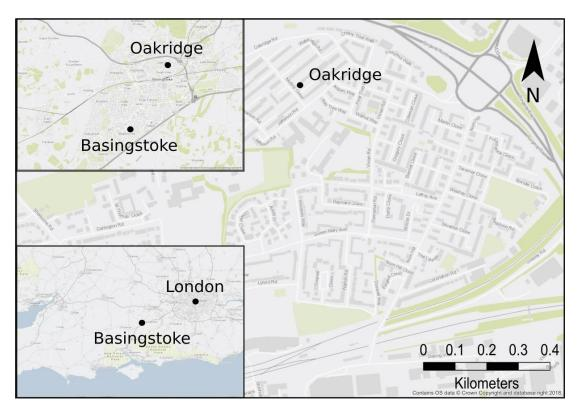

Figure 1. Location of Oakridge at Basingstoke, Hampshire, England (figure by G. Cole).

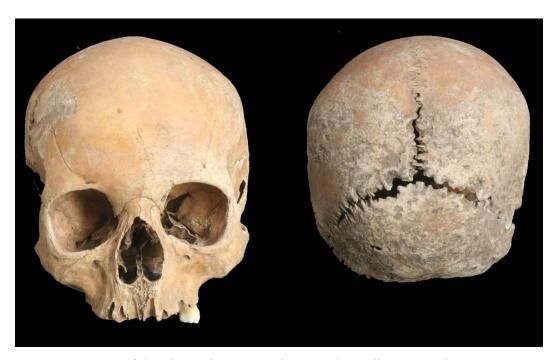

Figure 2. Views of the cleaned cranium showing the well preserved anterior aspect and the degraded posterior aspect (photograph by G. Cole).

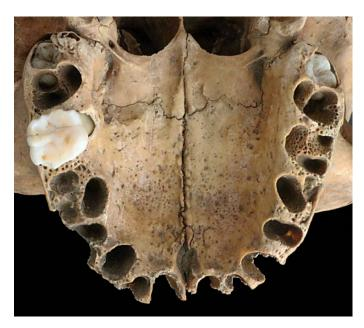

Figure 3. Occlusal view of the maxilla, showing the erupted left first molar. The third molars are visible in their crypts (photograph by G. Cole).



Figure 4. Close-up views of the facial trauma: a) the oblique frontal cut; the obliquely angled cuts through the lower margin of the nasal aperture; b) from the front; c) from above; d) the anterior of the maxilla; e) the linear cut through the lateral margin of the nasal aperture; f) the sharp nick on the right side. The cuts and nicks are marked by arrows (photographs by G. Cole).

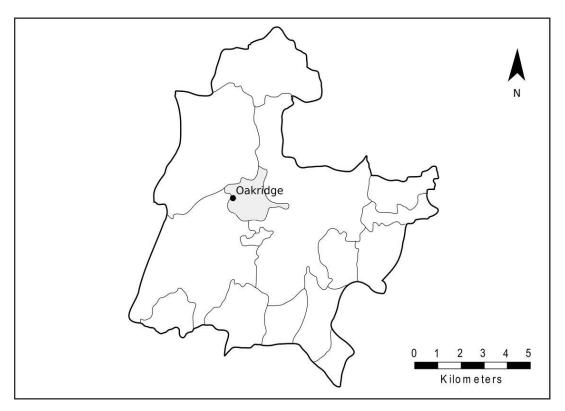

Figure 5. The territorial context of the Oakridge burial: the site is located on the western boundary of the Anglo-Saxon estate of Chineham (highlighted in light grey) in Basingstoke Hundred (figure by G. Cole based on data provided by A. Reynolds).