

# Neurology<sup>®</sup>

## ***ALS2* mutations: Juvenile amyotrophic lateral sclerosis and generalized dystonia**

Una-Marie Sheerin, Susanne A. Schneider, Lucinda Carr, et al.

*Neurology* 2014;82;1065-1067 Published Online before print February 21, 2014

DOI 10.1212/WNL.0000000000000254

**This information is current as of February 21, 2014**

The online version of this article, along with updated information and services, is located on the World Wide Web at:

<http://www.neurology.org/content/82/12/1065.full.html>

*Neurology*® is the official journal of the American Academy of Neurology. Published continuously since 1951, it is now a weekly with 48 issues per year. Copyright © 2014 American Academy of Neurology. All rights reserved. Print ISSN: 0028-3878. Online ISSN: 1526-632X.



# ALS2 mutations

## Juvenile amyotrophic lateral sclerosis and generalized dystonia

OPEN 

Una-Marie Sheerin,  
MRCP\*  
Susanne A. Schneider,  
MD\*  
Lucinda Carr, MD  
Guenther Deuschl, MD  
Franziska Hopfner, MD  
Maria Stamelou, MD  
Nicholas W. Wood,  
FRCP‡  
Kailash P. Bhatia, FRCP‡

Correspondence to  
Dr. Sheerin:  
u.sheerin@ucl.ac.uk

### ABSTRACT

**Objective:** To determine the genetic etiology in 2 consanguineous families who presented a novel phenotype of autosomal recessive juvenile amyotrophic lateral sclerosis associated with generalized dystonia.

**Methods:** A combination of homozygosity mapping and whole-exome sequencing in the first family and Sanger sequencing of candidate genes in the second family were used.

**Results:** Both families were found to have homozygous loss-of-function mutations in the amyotrophic lateral sclerosis 2 (juvenile) (*ALS2*) gene.

**Conclusions:** We report generalized dystonia and cerebellar signs in association with *ALS2*-related disease. We suggest that the *ALS2* gene should be screened for mutations in patients who present with a similar phenotype. *Neurology*® 2014;82:1065-1067

### GLOSSARY

**ALS2** = amyotrophic lateral sclerosis 2 (juvenile); **JALS** = juvenile-onset amyotrophic lateral sclerosis; **NHLBI** = National Heart, Lung, and Blood Institute.

Mutations in the amyotrophic lateral sclerosis 2 (juvenile) (*ALS2*) gene (Online Mendelian Inheritance in Man \*606352) cause autosomal recessive motor neuron diseases, including juvenile-onset amyotrophic lateral sclerosis (JALS),<sup>1</sup> juvenile-onset primary lateral sclerosis, and infantile-onset ascending hereditary spastic paraplegia.<sup>2,3</sup> In JALS, both upper and lower motor neurons are affected, whereas neurodegeneration involves only upper motor neurons in juvenile-onset primary lateral sclerosis and infantile-onset ascending hereditary spastic paraplegia. Despite these differences in neuropathology, almost all mutations in *ALS2* described to date result in a clinical phenotype of infantile onset of limb and facial muscle weakness, accompanied by bulbar symptoms, which generally progresses to paraplegia during childhood. Rarely, patients with JALS have been reported with lower motor neuron involvement.<sup>4</sup> *ALS2* mutations are distributed widely across the entire coding sequence and mostly result in loss of protein function.<sup>4-6</sup>

Using exome sequencing and a candidate gene sequencing approach, we identified mutations in *ALS2* in 2 consanguineous families with a novel phenotype of generalized dystonia and a spastic quadriplegia.

**METHODS Standard protocol approvals, registrations, and patient consents.** Study approval was given by each local ethics committee, and both families gave informed consent.

**Subjects.** Pedigrees for the families are presented in the figure. The clinical characteristics of the patients are described in the results section.

**Genetic methodology. Family 1.** Homozygosity mapping (in II:1–II:3) and exome sequencing (in II:2) was performed (figure, A). Only variants within regions of homozygosity, shared only by the affected siblings, were used for filtering. We filtered out synonymous variants and any variant present in a range of publicly available databases of sequence variation (dbSNP, 1000

\*These authors contributed equally to this work.

‡These authors contributed equally to this work.

From the Department of Molecular Neuroscience (U.-M.S.) and Sobell Department of Motor Neuroscience and Movement Disorders (M.S., K.P.B.), UCL Institute of Neurology, London, UK; University of Kiel (S.A.S., G.D., F.H.), Movement Disorders Clinic, Germany; Department of Paediatrics (L.C.), Great Ormond Street Hospital, London, UK; Second Department of Neurology (M.S.), University of Athens, Greece; and UCL Department of Molecular Neuroscience and UCL Genetics Institute (N.W.W.), University College London, UK.

Go to [Neurology.org](http://Neurology.org) for full disclosures. Funding information and disclosures deemed relevant by the authors, if any, are provided at the end of the article.

This is an open access article distributed under the Creative Commons Attribution License, which permits unrestricted use, distribution, and reproduction in any medium, provided the original work is properly cited.

Supplemental data  
at [Neurology.org](http://Neurology.org)

**Figure** Pedigree for family 1 (A) and family 2 (B)



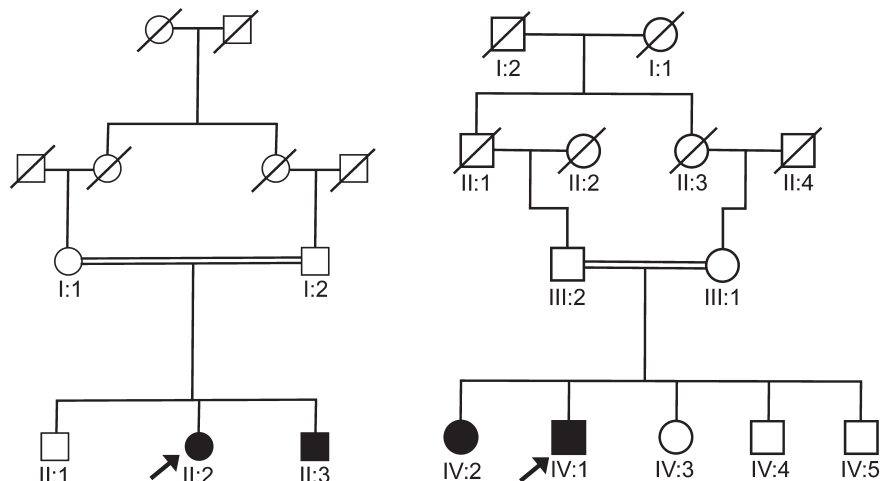

An arrow indicates the proband in each family.

Genomes, Complete Genomic 69 Database, and National Heart, Lung, and Blood Institute [NHLBI] Exome Sequencing Project database).

**Family 2.** A candidate gene sequencing approach was used in this family for the following genes: *SPG11*, *Spastizin*, and *ALS2* (figure, B). All coding exons and flanking intronic sequences were amplified by touchdown PCR and Sanger sequenced.

**RESULTS Clinical features. Family 1.** The index case (figure, A [II:2]) is of Bangladeshi descent. Early motor milestones were normal; however, she failed to walk independently, prompting assessment at age 2 years. Assessment at this time revealed a mild spastic diplegia with global developmental delay and microcephaly (below 2nd percentile). She presented to our center at age 13 years; her examination revealed a few beats of nystagmus, a facetious smile, and anarthria. There was marked spasticity and contractures in the limbs with dystonic posturing of the hands. Global muscle weakness was present with distal lower limb wasting suggesting lower motor neuron involvement. She required a motorized wheelchair. Subsequently, surgical intervention was required for a rapidly progressive scoliosis. A trial of L-dopa was not helpful.

Individual II:3 achieved normal motor milestones up until 12 months of age when he started toe-walking. Examination at age 7 years revealed microcephaly (2nd to 9th percentile), nystagmoid jerks, and intermittent head titubation. In the upper and lower limbs, there was spasticity with clonus and dystonic posturing of the arms and trunk. Gait examination showed truncal sway, suggestive of ataxia. Neck flexors were weak as were proximal and distal muscle groups. Reflexes were pathologically brisk with bilateral extensor plantars. There was a mild scoliosis.

Brain MRI in patient II:2 showed mild lack of white matter bulk and some immaturity of the white matter signal. CSF and an extensive metabolic screen

were normal. A muscle biopsy showed angular atrophic fibers with grouping of fast and slow fibers in keeping with a neurogenic component.

**Family 2.** The index case (figure, B [IV:1]), a 32-year-old man of Turkish descent (with a similarly affected sister, IV:2), has a complicated dystonia syndrome. Birth and early milestones were normal: he crawled at the age of 8 months and sat at the age of 9 months. Symptom onset was at approximately age 2 to 3 years when he developed an increased tone and difficulty walking. He required a wheelchair from age 8. Speech impairment was observed at age 4 years, which progressed to anarthria at age 15. When he first presented to our hospital at age 18 years, he had a combination of profound weakness, spasticity, and generalized dystonia with dystonic grimacing, intermittent retrocollis, and severe opisthotonus. He is of small stature. Neuraxis MRI, electrophysiology (nerve conduction studies, somatosensory evoked potentials, and blink reflex), and neuropsychological testing were normal at age 18. The patient underwent deep brain stimulation surgery at age 25 years with an unsatisfactory response and further progressive decline. Presently, he is in a cachectic state and lives in a home. He is anarthric and communicates with his eyes. Cognitive function appears relatively intact. Vision is normal. He has dysphagia requiring a percutaneous endoscopic gastrostomy and is incontinent of urine. He has profound muscle atrophy with severe weakness and contractures in both upper and lower limbs. He is on baclofen, tizanidine, and tetrazepam, and receives focal botulinum toxin injections.

See videos 1 and 2 on the *Neurology*<sup>®</sup> Web site at [Neurology.org](http://Neurology.org), which show affected individuals from families 1 and 2.

**Genetic results. Family 1.** After exome variant filtering, one novel homozygous variant remained, c.G2002T:p.G668X in *ALS2* (ENST00000264276). Sanger

sequencing revealed that both affected siblings (II:2 and II:3) are homozygous for the mutation. Their parents (I:1 and I:2) are heterozygous carriers and the unaffected sibling (II:1) does not carry the mutation.

**Family 2.** Sanger sequencing of *SPG11* and *Spastizin* did not reveal any pathogenic mutations. A homozygous frameshift mutation, c.4573dupG; p.V1525fs (ENST00000264276), was identified in the *ALS2* gene in both IV:1 and IV:2, but was not present in the unaffected siblings. The parents were confirmed to be heterozygous carriers of the mutation. Three stop-gain, 1 frameshift, and no splicing *ALS2* variants are recorded in the NHLBI Exome Variant Server in approximately 11,840 alleles. The *ALS2* mutations in family 1 and 2 are absent from this database.

**DISCUSSION** The differential diagnosis of autosomal recessive dystonia-spasticity syndromes is wide. Tyrosine hydroxylase deficiency may be complicated by additional signs, such as ptosis or oculogyric crises, and is important to exclude as a differential because early treatment with L-dopa can influence outcome. Patients with *parkin* mutations can present with foot dystonia, parkinsonism, and brisk reflexes. *FBXO7* mutations are associated with a parkinsonian-pyramidal phenotype sometimes accompanied by dystonia. Several of the autosomal recessive spastic paraparesis syndromes can be complicated by dystonia, among other signs (e.g., thinning of the corpus callosum occurs in *SPG11* while retinal degeneration and mental retardation can occur in *SPG15*). Finally, several neurometabolic conditions can present with a young-onset dystonia-spasticity-ataxia syndrome (e.g., GM1 gangliosidosis, Kufs disease type B, and Niemann-Pick disease type C). The prioritization of genetic testing in patients is guided by the presence or absence of additional signs.

We report generalized dystonia, poorly responsive to deep brain stimulation, in association with *ALS2*-related disease. Other novel clinical findings in family 1 include microcephaly and cerebellar signs. It is not clear whether microcephaly or cerebellar signs are a result of the *ALS2* mutation. Additional detailed clinical descriptions of patients with *ALS2* mutations will help to clarify this. In a wild-type mice model of the disease, *ALS2* was highly expressed in the granular and Purkinje layers of the cerebellum, and *ALS2*-null mice have been found to develop an age-dependent slowly progressive loss of cerebellar Purkinje cells.<sup>7</sup> The *ALS2* protein binds to a small guanosine triphosphatase RAB5 and functions as a guanine nucleotide exchange factor for RAB5 and has a role in intracellular endosomal trafficking,<sup>7</sup> highlighting that this may be an important biological pathway or mechanism through which dystonia may occur.

This report adds to the growing literature widening the phenotypic spectrum of genetic disorders using next-generation sequencing. We propose that

the *ALS2* gene should be screened for mutations in patients who present with a similar phenotype.

## AUTHOR CONTRIBUTIONS

Una-Marie Sheerin and Susanne A. Schneider: drafting/revising the manuscript for content, including medical writing for content, study design, analysis or interpretation of data. Franziska Hopfner, Guenther Deuschl, Lucinda Carr, and Maria Stamelou: drafting/revising the manuscript for content, including medical writing for content. Nicholas W. Wood and Kailash P. Bhatia: drafting/revising the manuscript for content, including medical writing for content, study concept or design.

## STUDY FUNDING

Supported in part by the Wellcome Trust/Medical Research Council (MRC) Joint Call in Neurodegeneration award (WT089698) to the UK Parkinson's Disease Consortium whose members are from the UCL/Institute of Neurology, the University of Sheffield, and the MRC Protein Phosphorylation Unit at the University of Dundee. This work was undertaken at UCLH/UCL, who received a proportion of funding from the Department of Health's NIHR Biomedical Research Centre's funding scheme.

## DISCLOSURE

U. Sheerin is funded by an MRC fellowship grant. S. Schneider was the recipient of a Bosch fast-track stipend. She holds grants from the Eva Luise and Horst Köhler Foundation for rare diseases and the Novartis Foundation. She has received financial support to attend meetings from Teva and Ipsen Pharma. L. Carr reports no disclosures relevant to the manuscript. G. Deuschl is a consultant for Medtronic, Sapiens, and Britannica. He holds grants from the German Research Council, German Ministry of Education and Research, and Medtronic. He received honoraria from Medtronic and Desitin. He receives royalties from Thieme Publishers. F. Hopfner received a grant from the Braun Foundation, intramural funding from the Christian-Albrechts-University Kiel, and is a government employee. M. Stamelou received travel and speaker honoraria from Ipsen, Novartis, and the Movement Disorders Society. N. Wood holds grants from the Bachmann-Strauss Dystonia Parkinson Foundation, the MRC, and the Wellcome Trust. K. Bhatia has received honoraria/financial support to speak/attend meetings from GSK, Boehringer Ingelheim, Ipsen, Merz, and Orion Pharma companies. He holds grants from the Bachmann-Strauss Dystonia Parkinson Foundation, the Dystonia Society UK, and the Halley Stewart Trust. Go to Neurology.org for full disclosures.

Received October 10, 2013. Accepted in final form December 9, 2013.

## REFERENCES

1. Yang Y, Hentati A, Deng HX, et al. The gene encoding alsin, a protein with three guanine-nucleotide exchange factor domains, is mutated in a form of recessive amyotrophic lateral sclerosis. *Nat Genet* 2001;29:160–165.
2. Eymard-Pierre E, Lesca G, Dollet S, et al. Infantile-onset ascending hereditary spastic paralysis is associated with mutations in the alsin gene. *Am J Hum Genet* 2002;71:518–527.
3. Gros-Louis F, Meijer IA, Hand CK, et al. An ALS2 gene mutation causes hereditary spastic paraplegia in a Pakistani kindred. *Ann Neurol* 2003;53:144–145.
4. Shirakawa K, Suzuki H, Ito M, et al. Novel compound heterozygous ALS2 mutations cause juvenile amyotrophic lateral sclerosis in Japan. *Neurology* 2009;73:2124–2126.
5. Lesca G, Eymard-Pierre E, Santorelli FM, et al. Infantile ascending hereditary spastic paralysis (IAHSP): clinical features in 11 families. *Neurology* 2003;60:674–682.
6. Mintchev N, Zamba-Papanicolaou E, Kleopa KA, Christodoulou K. A novel ALS2 splice-site mutation in a Cypriot juvenile-onset primary lateral sclerosis family. *Neurology* 2009;72:28–32.
7. Hadano S, Benn SC, Kakuta S, et al. Mice deficient in the Rab5 guanine nucleotide exchange factor ALS2/alsin exhibit age-dependent neurological deficits and altered endosome trafficking. *Hum Mol Genet* 2006;15:233–250.

**ALS2 mutations: Juvenile amyotrophic lateral sclerosis and generalized dystonia**

Una-Marie Sheerin, Susanne A. Schneider, Lucinda Carr, et al.

*Neurology* 2014;82;1065-1067 Published Online before print February 21, 2014

DOI 10.1212/WNL.0000000000000254

**This information is current as of February 21, 2014**

<b>Updated Information &amp; Services</b>	including high resolution figures, can be found at: <a href="http://www.neurology.org/content/82/12/1065.full.html">http://www.neurology.org/content/82/12/1065.full.html</a>
<b>Supplementary Material</b>	Supplementary material can be found at: <a href="http://www.neurology.org/content/suppl/2014/02/21/WNL.00000000000254.DC1.html">http://www.neurology.org/content/suppl/2014/02/21/WNL.00000000000254.DC1.html</a>
<b>References</b>	This article cites 7 articles, 4 of which you can access for free at: <a href="http://www.neurology.org/content/82/12/1065.full.html##ref-list-1">http://www.neurology.org/content/82/12/1065.full.html##ref-list-1</a>
<b>Subspecialty Collections</b>	This article, along with others on similar topics, appears in the following collection(s): <b>All Genetics</b> <a href="http://www.neurology.org/cgi/collection/all_genetics">http://www.neurology.org/cgi/collection/all_genetics</a> <b>Dystonia</b> <a href="http://www.neurology.org/cgi/collection/dystonia">http://www.neurology.org/cgi/collection/dystonia</a>
<b>Permissions &amp; Licensing</b>	Information about reproducing this article in parts (figures, tables) or in its entirety can be found online at: <a href="http://www.neurology.org/misc/about.xhtml#permissions">http://www.neurology.org/misc/about.xhtml#permissions</a>
<b>Reprints</b>	Information about ordering reprints can be found online: <a href="http://www.neurology.org/misc/addir.xhtml#reprintsus">http://www.neurology.org/misc/addir.xhtml#reprintsus</a>

