Identification of clinical target areas in the brainstem of prion-infected mice

I. Mirabile, P. S. Jat, S. Brandner and J. Collinge

MRC Prion Unit, Department of Neurodegenerative Disease, UCL Institute of Neurology, London, UK

I. Mirabile, P. S. Jat, S. Brandner and J. Collinge (2015) *Neuropathology and Applied Neurobiology* **Identification of clinical target areas in the brainstem of prion-infected mice**

Aims: While prion infection ultimately involves the entire brain, it has long been thought that the abrupt clinical onset and rapid neurological decline in laboratory rodents relates to involvement of specific critical neuroanatomical target areas. The severity and type of clinical signs, together with the rapid progression, suggest the brainstem as a candidate location for such critical areas. In this study we aimed to correlate prion pathology with clinical phenotype in order to identify clinical target areas. **Method:** We conducted a comprehensive survey of brainstem pathology in mice infected with two distinct prion strains, which produce different patterns of pathology, in mice overexpressing prion protein (with accelerated clinical onset) and in mice in which neuronal expression was reduced by gene targeting (which greatly delays clinical onset). **Results:** We identified specific brainstem areas that are affected by prion pathology during the progression of the disease. In the early phase of disease the locus coeruleus, the nucleus of the solitary tract, and the pre-Bötzinger complex were affected by prion protein deposition. This was followed by involvement of the motor and autonomic centres of the brainstem. **Conclusions:** Neurodegeneration in the locus coeruleus, the nucleus of the solitary tract and the pre-Bötzinger complex predominated and corresponded to the manifestation of the clinical phenotype. Because of their fundamental role in controlling autonomic function and the overlap with clinical signs in sporadic Creutzfeldt–Jakob disease, we suggest that these nuclei represent key clinical target areas in prion diseases.

Keywords: brainstem, clinical target areas, cre-lox system, locus coeruleus, neurodegeneration, prions

Introduction

The most frequent form of human prion disease, sporadic Creutzfeldt–Jakob disease (sCJD) typically presents as a rapidly progressive multifocal dementia. Typically, patients progress to akinetic mutism and death within 4 months. Frequent neurological features include myoclonus, extrapyramidal signs, cerebellar ataxia, pyramidal signs and cortical blindness. Some of the clinical signs suggest brainstem involvement, for example dysphagia,

Correspondence: John Collinge, MRC Prion Unit, Department of Neurodegenerative Disease, UCL Institute of Neurology, National Hospital for Neurology and Neurosurgery, Queen Square, London WC1N 3BG, UK. Tel: +44 20 7837 4888; Fax: +44 20 7837 8047; E-mail: j.collinge@prion.ucl.ac.uk dysarthria, respiratory failure and ophthalmoplegia. Histologically, affected areas show evidence of neurodegeneration with vacuolation (spongiosis) [1–3], the pathogenesis of which is still debated. It may arise from abnormal membrane permeability and increased water content in the neurones [4], from autophagy [5], or may be due to production of abnormal prion protein (PrP) within the lysosomal compartment, which would cause disruption of the lysosomal membrane, destruction of the neuronal cytoskeleton and initiation of vacuolation [6]. Other histological features are loss of neurones, invariably accompanied by astrocytic proliferation (gliosis) and microglial activation. Usually these findings correlate with the deposition of abnormal (disease-associated) prion protein. According to the protein-only hypothesis [7,8],

© 2014 The Authors. Neuropathology and Applied Neurobiology published by John Wiley & Sons Ltd on behalf of British Neuropathological Society.

This is an open access article under the terms of the Creative Commons Attribution License, which permits use, distribution and reproduction in any medium, provided the original work is properly cited.

prions consist of multichain forms of misfolded hostencoded cellular prion protein (PrP^c), referred to as PrP^{sc}, and propagate by an autocatalytic process of seeded fibrillization [9,10]. It is still unclear how prion propagation results in neurodegeneration and clinical onset. Prion propagation and neurotoxicity can be uncoupled in animal models; prions themselves may not be directly neurotoxic [11,12], and neurotoxicity may relate to production of toxic species distinct from the propagating infectious species but catalysed by them [9]. Infection with a defined prion strain in a distinct inbred mouse line is associated with prolonged but remarkably consistent incubation periods followed by a very rapid clinical phase. Recent work measuring the kinetics of prion propagation in mice with different levels of PrP^c expression described two distinct mechanistic phases during the clinically silent incubation period.

In the first phase, prions propagate exponentially, not rate-limited by PrP^c concentration, until a defined maximal titre is reached, arguing that infectious prions comprise a small minority of available PrP. In the second plateau phase, there is a linear rise in Proteinase K (PK) sensitive disease-related PrP isoforms, a mechanistically distinct process rate limited by, and directly proportional to, PrP^c concentration. Clinical onset occurs at a similar level of PK-sensitive disease-related PrP isoforms, irrespective of PrP^c expression level. Prion titres are essentially constant, and the length of this plateau to clinical onset is inversely proportional to PrP^c expression level [13,14]. It is argued that a toxic species PrP lethal (PrP^L) [12,15] is formed in this second phase by a process linearly related to PrP^c concentration, and neurodegenerative changes occur when PrP^L reaches a local toxic threshold. The histopathological correlate of the preclinical phase is a mild accumulation of abnormal PrP, activation and proliferation of astrocytes [16-18] and microglia cells [19,20]. The progression to the clinical phase is characterized by additional synaptic loss and increasing spongiform degeneration, followed by neuronal death [21].

However, it is still not clear how the distribution of prion disease-related pathology in different brain regions relates to the onset and progression of disease. Earlier studies focused on the effect of different routes of infection on the clinical phase of prion disease. It was reported that the scrapie replication phase in the brain was shorter after peripheral administration of prions (intraperitoneal, or i.p.), than after direct intracerebral inoculation (i.c.) in the forebrain [22–24]. This observation led to the postulation that the development of clinical prion disease depends on prion infection spreading to specific 'clinical target areas' resulting in cell dysfunction and cell death. It was therefore speculated that the duration of the 'neural' phase of pathogenesis is determined by the complexity of the pathways between the entry site of infection (injection site) and the postulated clinical target areas in which scrapie should replicate for the disease to develop [22]. Clinical signs highly suggestive of brainstem involvement are seen in experimental rodent models of prion disease: brainstem nuclei control essential body functions such as motor control, generation of the respiratory rhythm and regulation of the blood pressure, and indeed, unsteady gait is an early clinical manifestation and abnormal respiration is a key late feature.

In humans, widespread PrP deposition in the brainstem has been reported as an early pathologic event in sCJD [25]. This study correlated clinical signs and histopathological changes in 33 sCJD brainstems. It showed high variability among samples and was unable to determine a correlation between clinical signs and brainstem lesions. However, brainstem atrophy, neuronal loss, pyramidal tract degeneration and PrP deposition were reported, particularly in patients with prolonged disease. The authors speculated that a conclusive evaluation on the relation between clinical signs and brainstem impairment is difficult because the same symptoms could derive from overlapping involvement of basal ganglia or cortex [25].

Mouse models have the advantage of avoiding the variability of human pathology and to directly correlate the temporal relationship between onset of clinical signs and brainstem involvement. In previous studies, mice in which neuronal PrP^c expression was ablated during established CNS infection with the Rocky Mountain Laboratories (RML) prion strain were significantly protected against onset of clinical disease [26]. We repeated these studies using both RML and ME7 prion strains in single transgenic mice with overexpression of PrP^c (MloxP line) and double transgenic mice in which the PrP transgene can be deleted by Cre-mediated excision (NFH-Cre/MloxP line), to see if we could relate onset of brainstem pathology to clinical onset in these models with different pathogenesis and incubation periods. Previous studies have shown that the first manifestation of prion pathology occurs in the thalamus and brainstem in PrP^c overexpressing RML prion-inoculated [27] and ME7

prion-inoculated mice (Figure S3). Double transgenic mice are particularly useful for this study as they have a mild and significantly protracted disease progression, which will allows us to study the localized accumulation of abnormal PrP and the developing pathological changes at a higher temporal resolution [26,28,29]. Also, we aimed at a comparison with previously characterized models and their kinetics [26].

Here, we set out to systematically investigate the putative clinical target areas of prion disease by a comprehensive analysis of the evolution of brainstem pathology in these models [27]. We observed early colonization of specific nuclei in the brainstem and followed the disease progression in these areas. Although the thalamus showed early signs of prion protein deposition, we specifically investigated the brainstem, where the nuclei play a role in controlling autonomic functions and survival. We propose that loss of neuronal tissue within the brainstem nuclei may explain some of the clinical symptoms in terminal prion disease and suggest that they may represent specific clinical target areas for prion disease. The critical role of these nuclei in maintenance of essential neurological function may explain the rapidity of clinical decline in some animal models and human prion diseases.

Materials and methods

Experimental animals

All animal experiments conformed to United Kingdom regulations and institutional guidelines and were performed under Home Office project license (PPL70/6454).

MloxP and NFH-Cre/MloxP transgenic mice were generated as described in detail previously [26,29] on a $Prnp^{0/0}$ background where PrP is expressed under the control of a hemizygous PrP (MloxP) transgene, on an inbred FVB/N background. These mice show a decreasing expression of PrP^c at 8–10 weeks due to a late onset NFH-cre mediated removal of PrP expression. ROSA26 reporter mice for cre activity (ROSA26^{Lox}) were used to detect Cre-mediated recombination [30]. ROSA26^{Lox} homozygous mice were crossed to homozygous NFH-Cre mice, to obtain hemizygous mice for both transgenes (LacZ and NFH-Cre) to be used for β-galactosidase immunohistochemistry.

NFH-Cre/MloxP mice result from the cross of MloxP mice and NFH-Cre mice, expressing Cre recombinase under control of Neurofilament Heavy Chain promoter

[31], which targets expression to adult neurones [29]. In double transgenic mice, the Cre enzyme excises the PrP coding sequences placed within the two loxP sites, effectively eliminating PrP expression in the recombined cells [29]. Thus, double transgenic NFH-Cre/MloxP mice express PrP in neurones and non-neuronal cells until 8-12 weeks of age, when they undergo Cre-mediated depletion of neuronal PrP^c. Also the efficacy of recombination varies between brain regions, explaining the sustained production of PrP^{SC} while survival is significantly prolonged [26]. These transgenic animals were chosen over wild type strains as they allow for a detailed, anatomically selective functional and anatomical-pathological analysis and correlation. Mice were individually tagged with subcutaneous transponders for unequivocal identification and housed in a temperature- and light-controlled mouse room (12 h light/dark cycles) in groups of four to six mice. All mice had free access to food and water.

Mice were examined daily for early signs of prion disease and culled when defined diagnostic clinical signs occurred, or time-culled at 6 and 12 (RML infection) or 8 and 16 (ME7 infection) weeks post-inoculation (wpi). All brains were collected and processed for histology, of which three or more mice per group were analysed in detail histologically. Cohorts of at least 10 mice of the genotypes *MloxP* and NFH-Cre/*MloxP* were inoculated with RML or ME7 and were observed until scrapie end stage to determine survival curves or were time culled. Mice dying within 4 weeks of the inoculation were excluded from the analysis.

Neurological observation

Following inoculation with RML or ME7 prions, mice were examined daily for appearance of scrapie symptoms or other signs of illness. Early indicators of prion disease include erect ears, rigid tail, piloerection and ungroomed appearance; slightly hunched posture; and clasping of hind limbs when lifted; confirmatory signs include ataxia, generalized tremor, impaired breathing activity, loss of righting reflex or limb paralysis. The clinical signs that defined an experimental mouse as terminally ill are suggestive of brainstem malfunction affecting both motor control (unsteady gate, tremor and ataxia) and respiratory control (abnormal breathing rate). For endpoint experiments, animals were culled as soon as clinical prion disease was confirmed or if they showed signs of distress or loss of 20% of body weight. All symptoms

were recorded on videotape prior to culling of the animal.

Preparation of prion inocula and inoculation of animals

Hemizygous MloxP and NFH-Cre/MloxP mice were inoculated with Rocky Mountain Laboratories (RML) or ME7 prion strains. RML (MRC Prion Unit Inoculum reference I8700) and ME7 (I9458) prion inocula were prepared as a 10% (w/v) brain homogenate in Dulbecco's phosphate buffered saline lacking Ca²⁺ or Mg²⁺ ions (D-PBS) and titred by bioassay in Tg20 mice (19). Prion titres were calculated using the Reed–Muench formula (I8700 titre = 8.2 LogLD50/g brain; I9458 titre = 9 Log LD50/g brain). I8700 and I9458 were diluted to 1% (w/v) with D-PBS and 20 µl of 1% brain homogenate were inoculated intracerebrally into the right parietal lobe of anesthetized 1-week-old mice. The inoculation at this early time point was necessary to allow for development of prion disease before the onset of recombination and loss of PrP expression in the CNS as described previously [26,28,29]. Following intracerebral inoculation, prions are distributed widely in the CNS rather than in a specific location [24,27,32], but eventually pathological changes appear in specific areas. In the mouse strains used here, the first two areas of prion replication and detection of abnormal prion protein, independent of the precise inoculation site, are the thalamus and the dorsal brainstem.

Histology

Brains from time-culled or terminally ill mice were fixed in 10 % buffered formal saline. Brains were dissected on the level of the striatum, the anterior hippocampus/ thalamus and the midbrain with the rostral end of the cerebellum. Each of the slices was processed separately and embedded in paraffin wax. Serial coronal sections from the most caudal block, corresponding to the brainstem and the cerebellum, were cut at a nominal thickness of $3 \mu m$, with five consecutive serial sections, followed by a 50 µm gap between levels, to allow a reproducible and consistent analysis of all brainstem regions. Brain sections were stained with haematoxylin-eosin and prepared for immunohistochemical staining. Antibodies or antisera against the following antigens were used: PrP (ICSM35, D-Gen London UK), glial fibrillary acidic protein (GFAP) (DAKO Z0334 Ely, UK), β-galactosidase (Abcam Ab616 Cambridge, UK), ionized calcium-binding adapter molecule 1 (Iba-1) (Abcam 5076) and Neurokinin 1 (NK1) receptor (Pierce PA1-32229 Hemel Hempstead, UK). All immunostainings were carried out on the automated Ventana Benchmark XT or Discovery XT (Roche Burgess Hill, UK) staining instrument, using biotinylated secondary antibodies and a horseradish peroxidase-conjugated streptavidin complex and diaminobenzidine as a chromogen.

Semi-quantitative neuropathological analysis and region mapping

Sections of brains from time-culled mice and from those succumbing to scrapie were examined blind by the same person. Sections from prion-infected mice were semiquantitatively assessed for spongiosis, abnormal PrP accumulation and gliosis, on a scale from 0 to 3, but intermediate scores were given when appropriate (Figure S1). Spongiform changes were scored as follows: 'mild' corresponds to occasional vacuoles, not exceeding two large vacuoles in a high power field (HPF: 40× objective), and generally absent or minimal microvacuolation in the same field (Figure S1A), 'moderate' or 'intermediate' indicates up to five large vacuoles, often accompanied by a mild microvacuolation in the same field (Figure S1B) and 'severe' indicates more than five vacuoles, often accompanied by a more widespread microvacuolation in the same field (Figure S1C). Scoring of the deposition of prion protein, included in addition to the overall density and intensity, the quality of the stain that is synaptic (Figure S1D–F) or granular (Figure S1G–I). 'Synaptic' deposition was defined by a fine, diffuse and homogenous immunolabelling with no formation of granules, irregularities or aggregates. A score of 'mild' was given when the immunolabelling showed a fine, homogenous labelling as shown in Figure S1D. A stronger labelling with a slight accentuation of neuronal bodies was graded as 'intermediate' or moderate (Figure S1E) and a robust labelling reaching saturation of immunostaining was graded as 'strong' (Figure S1F). ME7 inoculum was associated with the formation of coarse granules, and therefore a separate scoring was applied. A 'mild' score was given when occasional granules were seen against a mild synaptic background, as shown in Figure S1G. A more widespread presence of granules, which often increased in size, associated with a stronger synaptic background were scored as 'intermediate', as shown in Figure S1H. Strong

immunolabelling, with frequent coarse grains, decorating the majority of neurones in the area, sometimes nearly confluent were scored as 'strong' (Figure S1I). Gliosis, assessed by immunolabelling of GFAP was scored 'mild' if reactive astrocytes, separated by non-reactive neural parenchyma, were identified as shown in Figure S1J. A more dense labelling, with immunoreactivity covering most or all of the intervening neural parenchyma, was scored as intermediate (Figure S1K), and the presence of severely immunoreactive, hypertrophic astrocytes was scored as 'severe' gliosis (Figure S1L). The intensity and density of microglia staining, carried out on a subset of sections, matched that of GFAP immunolabelled astrocytes. Because it did not provide additional information, the scoring and correlation with other features was therefore not carried out.

Identification of brainstem nuclei was carried out by using corresponding tables of the Paxinos and Franklyn mouse atlas based on stereotaxic coordinates. The following areas were consistently identified and scored for spongiosis, PrP load and quality and gliosis: vestibular nuclei (VN), prepositus nucleus (PRN), olive, cerebellum, latero-dorsal tegmental nuclei, locus coeruleus (LC), parabrachial nuclei (PBN), gigantocellular reticular nucleus (GIG), nuclei of the solitary tract (NTS), ventrolateral reticular medulla (VLRM), pre-Bötzinger nucleus (PBC) and the nucleus of the sensory portion of the trigeminal nerve (N CN5). Scoring results of at least three animals were collated on a spreadsheet (MS Excel 2010; Figure 4). Scores were averaged and crossreferenced on a separate worksheet in the same file and visually enhanced by colour codes using the conditional formatting function. To calculate the intensity variance between spongiosis, gliosis and prion protein deposition, standard deviation (SD) was calculated. A small value indicates a parallel development of the three pathologies while a high value indicates a discrepancy between the different features. Again, for visual enhancement this was colour coded using the conditional formatting function. Similarly, variability of each of the pathologies (e.g. prion protein intensity) across different regions was estimated by calculating the SD across all regions (Figure 1, Figure 4 Column **Q**). Photographs were taken with a ColorView II digital camera (http://www.soft-imaging.de Olympus Soft Imaging Solutions GmbH Münster, Germany) mounted on a ZEISS Axioplan microscope (Carl ZEISS ltd, Cambridge, UK) and composed with Adobe Photoshop (Adobe Systems Europe Ltd, Maidenhead UK).

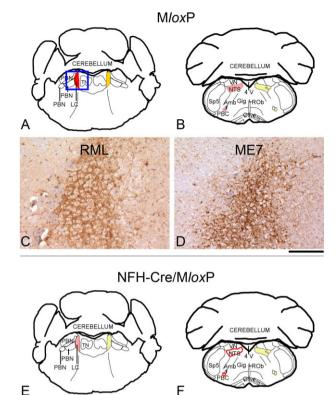

Figure 1. Abnormal PrP accumulation in the locus coeruleus of RML- and ME7-inoculated MloxP and NFH-Cre/MloxP mice. Early prion pathology in the brainstem of RML and ME7 prion-inoculated MloxP (A-D) and NFH-Cre/MloxP (E,F) mice, time-culled at an early asymptomatic stage (RML, 6 wpi; ME7, 8 wpi), manifested with deposition of disease-associated prion protein (red = intermediate, pink = mild, red outline = very mild) and reactive gliosis [dark yellow = intermediate (A); light yellow = mild (B,E,F)] in the locus coeruleus (LC), the nucleus of the solitary tract (NTS) and the pre-Bötzinger complex (PBC). No spongiform changes were observed at this time point. (A,B,E,F) Schematic representations adapted from the Paxinos Mouse Atlas, -5.34 mm (A,E) and -6.84 (B,F) from Bregma. (C.D) Synaptic PrP deposition in the LC, in RML-inoculated MloxP mice (A), and granular deposits in ME7-inoculated MloxP mice (D). 4 V, fourth ventricle; Amb, nucleus ambiguous; LC, locus coeruleus; NTS, nucleus of the solitary tract; PBC, pre-Bötzinger complex; PBN, parabrachial nuclei; ROb, raphe obscurus; Sp5, spinal nucleus of the V nerve; TN, tegmental nuclei; VN, vestibular nuclei. Scale bar below $D = 160 \mu m$.

Results

Clinical signs suggestive of brainstem involvement, incubation times and survival of mice

Brainstem nuclei control essential body functions, such as motor control, generation of respiratory rhythm and regulation of blood pressure. In keeping, typical signs that were observed and monitored in mice with preterminal and terminal illness were unsteady gate, tremor, ataxia and abnormal breathing rate. In early and midprogression phases, stimulus sensitive cloni and/or startle reactions could also be evoked. Towards the final disease stage, animals presented with signs of a spastic paraplegia, often accompanied by sustained irregular motor hyperactivity, interrupted by unresponsive and akinetic intervals and the development of a slight disturbance that progressed to a complete loss of the animal's natural resting-activity cycle, indicative of impairment of the reticular formation. RML-inoculated MloxP mice (n = 10)survived 12.6 weeks (range 12-14 weeks, median 12 weeks), ME7-inoculated MloxP mice (n = 9) survived 16.2 weeks (range 15-17, median 16 weeks), whereas the 'recombined' counterparts, NFH-Cre/MloxP mice, survived for 34.7 weeks after RML inoculation (median 35. range 30-38 weeks) and 28.9 weeks after ME7 inoculation (median 28, range 29-30 weeks). The survival difference between RML and ME7 inoculum was statistically highly significant for both genotypes (RML in NFH-Cre/ MloxP vs. MloxP and ME7 NFH-Cre/MloxP vs. MloxP P < 0.001), indicating that Cre-mediated PrP recombination significantly prolonged the incubation time of prioninfected mice (Figure 2).

Areas of pathology in asymptomatic prion-infected mice (6–8 wpi)

Detailed analysis of pathological changes in the brainstem of PrP overexpressing (MloxP) and PrP-depleted (NFH-Cre/MloxP) mice at early asymptomatic stages (RML, 6 wpi; ME7, 8 wpi) was done on coordinates ranging from -5.34 mm to -7.64 mm, and included brainstem nuclei involved in gait and balance (VN, PRN and olive); and autonomic activity (LC, latero-dorsal TN, PBN, GIG, NTS, VLRM and PBC). These areas were chosen because motor activity and autonomic functions (that is respiration) are usually impaired in terminally ill mice. The cerebellum is

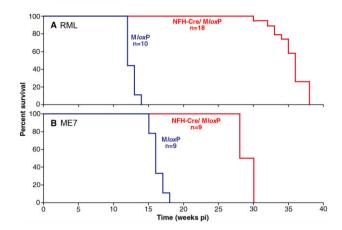

Figure 2. Survival of RML- and ME7- inoculated MloxP and NFH-Cre/MloxP mice. Mice were inoculated with RML or ME7 prions at 1 week of age. MloxP mice (blue line) became terminally ill at approximately 12 wpi (RML, A) or at approximately 17 wpi (ME7, B). In contrast to previous experiments, recombined NFH-Cre/MloxP mice (red) ultimately developed prion disease at approximately 35 weeks (A) or approximately 29 weeks (B) but both showed significant delay of their incubation time (*P* < 0.001).

connected with the brainstem through the olivocerebellar pathway, and was analysed to confirm and characterize in greater detail a previous, unpublished observation of late cerebellar pathology in longer surviving terminally ill ME7-infected NFH-Cre/*MloxP* mice.

In MloxP mice at 6 wpi (RML) or 8 wpi (ME7), PrP accumulation (Figure 3C,D) and gliosis, but no spongiosis were seen in the LC, the NTS and the PBC, identified by NK1 receptor immunoreactivity. At this stage a subtle prion deposition pattern difference between ME7-inoculated (coarse granular) and RML-inoculated mice (fine synaptic) was seen (Figure 3C,D). Also in NFH-Cre/MloxP mice, the LC, NTS and PBC were the only nuclei showing prion pathology but at a reduced intensity compared with the non-recombined MloxP mice (Figure 3E,F). Cre-mediated recombination prolongs survival of prion-infected mice and slows disease progression in the LC, the nucleus of the solitary tract and the PBC. To understand the progression of brainstem pathology, we analysed RML- and ME7inoculated MloxP mice at late stages of prion disease (RML, 12 wpi; ME7, 16 wpi); and NFH-Cre/MloxP mice at intermediate (RML, 12 wpi; ME7, 16 wpi) or late (RML, 35 wpi; ME7, 28 wpi) stages of prion disease (Figure 4).

Prion pathology in terminally ill, non-recombined M*lox*P mice

Clinically ill MloxP mice (RML, 12 wpi; ME7, 16 wpi) showed an extensive deposition of abnormal PrP in the

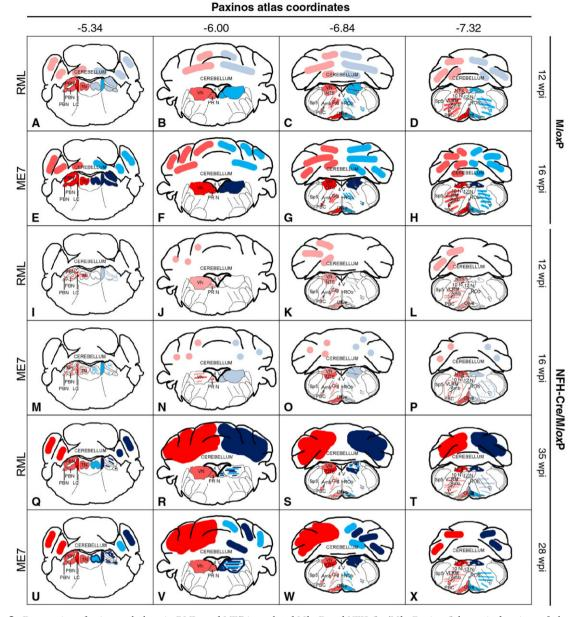

Figure 3. Progression of prion pathology in RML- and ME7-inoculated MloxP and NFH-Cre/MloxP mice. Schematic drawings of abnormal PrP deposition (pink = mild, red = intermediate, dark red = severe) and spongiosis (pale blue = mild, blue = intermediate, dark blue = severe) of the brainstem nuclei analysed, at four representative levels from coordinates -5.34 mm to -7.64 mm caudal from bregma. The inoculum is shown on the left margin. Genotype and incubation times on the right margin. (A-D) In terminally ill RML-inoculated MloxP mice (12 wpi) PrP deposition is seen in different areas of the brainstem, including the locus coeruleus and the olive; prepositus nuclei and tegmental nuclei; and pre-Bötzinger complex; spongiosis corresponds to PrP deposition in most areas. (E-H) In terminally ill ME7 inoculated MloxP mice (16 wpi), abnormal PrP deposition was severe in all the nuclei examined, except the gigantocellular nucleus, the ventral medulla and the cerebellum, where it was intermediate. Spongiosis pattern corresponds to PrP deposition in most areas. (I-L) RML-inoculated NFH-Cre/MloxP mice show a significantly lower overall accumulation at 12 wpi, and spongiosis was nearly absent everywhere, except for the locus coeruleus, where it was mild (pale blue), (M–P) In ME7-inoculated NFH-Cre/MloxP mice culled at 16 wpi, abnormal PrP accumulation was slightly stronger than in RML-inoculated animals and more heterogeneous. Spongiosis was reduced everywhere compared with ME7-inoculated MloxP mice at end stage of prion disease. Strong PrP deposition and spongiosis was observed in terminally ill RML-inoculated NFH-Cre/MloxP mice (35 wpi, Q-T), or in terminally ill ME7-inoculated NFH-Cre/MloxP mice (28 wpi) (U-X). 10 N, nucleus of the X nerve; 12 N, nucleus of the XII nerve; 4 V, forth ventricle; Amb, nucleus ambiguous; LC, locus coeruleus; NTS, nucleus of the solitary tract; PBC, pre-Bötzinger complex; PBN, parabrachial nuclei; PR N, prepositus nucleus; ROb, raphe obscurus; Sp5, Spinal nucleus of the V nerve; TN, tegmental nuclei; VLRM, ventro-lateral reticular medulla; VN, vestibular nuclei; VN, vestibular nuclei.

			Functions	Balance & motor control				Attention & stress response			Respiratory & cardiac activity							
				Anatomical region	Vestibular nuclei	Prepositus nucleus	Olive	Cerebellum	Latero-dorsal tegmental nudei	Locus coeruleus	Parabrachial nuclei	Gigantocellular reticular nu deus	Nuclei of the solitary tract	Ventrolateral reticular medulla	Pre-Botzinger	Nuc CN 5	Average score all areas	SD of scores of all areas
	Inoculum	Genotype			VN	PRN	Olive	CER	ΤN	LC	PBN	GIG	NTS	VLRM	PBC	N CN5	AVG	SD
	A	В	С	D	E	F	G	н	I	J	К	L	м	Ν	0	Р	Q	R
A	ME7	NFH-Cre/ M <i>lox</i> P	16wpi	Spongiosis	0.8	1.0	0.7	0.7	1.3	2.0	1.5	0.7	1.0	0.7	0.5	0.2	0.9	0.49
				PrP	1.3	1.3	2.3	0.5	2.0	2.5	1.8	1.3	2.3	0.7	1.0	0.7	1.5	0.70
				Gliosis	0.5	1.3	0.7	0.5	1.5	2.0	1.0	1.2	1.8	1.3	1.2	0.5	1.1	0.51
				AVG	0.9	1.2	1.2	0.6	1.6	2.2	1.4	1.1	1.7	0.9	0.9	0.4	1.2	
				STDV	0.42	0.19	0.96	0.10	0.35	0.29	0.38	0.35	0.67	0.38	0.35	0.4	0.39	
-				Spongiosis	2.5	2.8	2.0	2.5	2.5	3.0	2.8	1.8	2.7	2.0	1.2	1.5	2.3	0.57
В	ME7	NFH-Cre/ M <i>lox</i> P	End Stage	PrP														0.75
					1.8	1.8	2.0	3.0	2.3	3.0	2.3	1.2	3.0	1.2	1.3	1.0	2.0	
				Gliosis	1.8	2.0	2.5	2.2	2.0	2.8	2.3	1.5	2.8	1.8	1.2	1.7	2.1	0.51
				AVG	2.2	2.3	2.0	2.8	2.4	3.0	2.6	1.5	2.8	1.6	1.3	1.3	2.1	
				STDV	0.38	0.54	0.29	0.42	0.25	0.10	0.29	0.33	0.17	0.44	0.10	0.35	0.30	
								-					-					
С	ME7	M <i>lox</i> P	End Stage	Spongiosis	2.8	2.8	2.2	2.0	3.0	3.0	3.0	2.3	2.8	2.2	1.8	2.3	2.5	0.44
				PrP	2.8	2.8	3.0	1.8	2.8	3.0	2.8	2.2	3.0	2.2	3.0	3.0	2.7	0.41
				Gliosis	2.3	2.7	2.5	2.0	2.3	2.7	2.0	2.0	2.3	2.0	2.3	2.3	2.3	0.25
				A) (C	2.0	2.0	2.6	4.0	2.0	2.0	2.0	2.2	2.0		2.4		2.6	
				AVG	2.8	2.8	2.6	1.9	2.9	3.0	2.9	2.3	2.9	2.2	2.4	2.7	2.6	
				STDV	0.29	0.10	0.42	0.10	0.35	0.19	0.54	0.17	0.35	0.10	0.63	0.38	0.30	
D	RML	NFH-Cre/ M <i>lox</i> P	12wpi	Spongiosis	0.0	0.0	0.2	0.0	0.0	0.7	0.3	0.2	0.0	0.0	0.0	0.0	0.1	0.21
				PrP														
					1.0	1.5	1.2	1.0	1.7	2.5	1.7	1.0	0.8	1.0	0.5	0.8	1.2	0.53
				Gliosis	0.5	1.0	1.0	1.0	0.8	0.8	0.8	1.0	1.0	0.8	1.0	0.5	0.9	0.19
				AVG	0.5	0.8	0.8	0.7	0.8	1.3	0.9	0.7	0.6	0.6	0.5	0.4	0.7	
				STDV	0.50	0.76	0.54	0.58	0.83	1.01	0.67	0.48	0.54	0.54	0.50	0.42	0.61	
								_										
E		NFH-Cre/ M <i>lox</i> P	End Stage	Spongiosis	2.6	2.5	2.5	2.8	2.1	3.0	2.6	1.0	2.8	1.0	1.1	1.4	2.1	0.77
				PrP	1.9	2.3	1.5	3.0	2.3	3.0	2.3	1.0	3.0	0.8	1.4	1.1	1.9	0.81
	RML			Gliosis	2.0	2.4	2.0	3.0	1.9	3.0	2.0	1.3	2.6	1.5	1.2	1.3	2.0	0.65
				AVG	2.3	2.4	2.0	2.9	2.2	3.0	2.4	1.0	2.9	0.9	1.3	1.3	2.0	
				STDV	0.40	0.13	-	0.10	0.19	0.00	0.31	0.14	0.19	0.38	0.13	0.13	0.22	
				3100	0.40	0.13	0.50	0.10	0.19	0.00	0.31	0.14	0.19	0.38	0.13	0.13	0.22	
F	RML	M <i>lox</i> P	End Stage	Spongiosis	2.0	2.0	1.5	1.1	1.3	1.4	1.3	1.5	1.7	1.5	1.3	1.5	1.5	0.27
•				PrP	2.0	2.3	3.0	1.0	2.0	3.0	1.7	1.5	1.3	1.3	1.5	2.1	1.9	0.63
				gliosis	2.0	2.3	2.0	0.7	0.8	1.0	0.6	1.5	0.5	1.5	1.3	2.4	1.4	0.68
				AVG	2.0	2.1	2.3	1.1	1.7	2.2	1.5	1.5	1.5	1.4	1.4	1.8	1.7	
														0.10	0.14			
				STDV	0.00	0.17	0.76	0.22	0.63	1.06	0.54	0.00	0.60	0.10	0.14	0.46	0.39	Щ
	Legend	Mild	Moderate	Severe														
	Spongiosis																	
	PrP																	
	Gliosis																	

Figure 4. Summary scores from multiple individual experiments. The top two rows (unlabelled) show the anatomical brainstem regions and their function. Rows A–F show the experimental groups, by inoculum, genotype and incubation time. Above row A, columns A–R provide reference points for the in text citations of anatomical regions. Each of the rows A–F display the summary scores for spongiosis (blue), PrP deposition (red) and gliosis (orange), averaged from at least three experimental animals. The colour intensity is directly proportional to the average scores and was computed with the 'conditional formatting' in MS Excel. Below the individual pathology scores, an average of these values is formed to inform about the overall (average or aggregated) pathology. In addition, the row below this average, the standard deviation is calculated to indicate low or high variation between the three scores. A low score (light grey) indicates that all three pathologies develop synchronously in a given region, whereas a high score (dark grey) indicate that the three pathologies develop asynchronously. On the right, columns Q and R indicate the average and standard deviation across all regions. A low value indicates that all regions show similar pathology across the entire brainstem (homogenous) and a high value indicates that some areas show a stronger deposition than others. The legend on the bottom indicates the colours corresponding to scores mild (value 1), moderate (2) and severe (3).

brainstem. RML-inoculated mice showed more variation across the different areas (SD 0.63) than those inoculated with ME7 [(SD = 0.41), Figure 1C,F]. RML inoculation caused strong deposition in the LC and the olive; followed by intermediate intensity in the parabrachial, vestibular, prepositus, tegmental, nuclei, NTS and PBC; and mild accumulation in the CER and the VLRM (Figure 4A-D and 4F). Instead, ME7-inoculated mice showed a more uniform deposition in these areas of the brainstem (Figures 4E-H and 4C). Both groups showed prominent spongiform changes and gliosis, which was proportional to the degree of PrP deposition. However, RML inoculation resulted in a finer vacuolation pattern (scored as 'intermediate'), whereas in ME7-inoculated brains the vacuoles were considerably larger (scored as 'severe') (Figures 4A-D,E-H and S1).

Prion pathology in recombined NFH-Cre/MloxP mice: Differences between RML and ME7 inocula

At the time points when the MloxP mice succumb to disease (RML, 12 wpi; ME7, 17 wpi) recombined NFH-Cre/MloxP mice showed very mild prion pathology, which extended to most grey matter areas in the brainstem (Figure 4I-L,M-P, Figure 1, Rows A,D). In both RML- and ME7-inoculated NFH-Cre/MloxP mice, the LC showed the most intense abnormal PrP deposition (Figure 1, Column I), followed by the olive, PBN and TN (Figure 1, Columns G.I.K). RML produced minimal spongiform degeneration (average score 0.1), and gliosis (average score 0.9) (Figure 1, Row D, Column O) while ME7-infected mice showed mild spongiosis and gliosis in almost all nuclei (scores 0.9 and 1.1 (Figure 1, Row A, Column Q), with only the LC and PBN being more affected (Figure 1, Row A, Column J; Figure 4I-P). In terminally ill NFH-Cre/ MloxP mice (ME7, 28 wpi; RML, 35 wpi; (Figure 1, Rows C,F), where pathology was most severe, the pattern of abnormal PrP deposition was very similar in both groups (Figure 4O-X). In comparison with non-recombined mice (Figure 1, Rows C,F), NFH-Cre/MloxP mice (Figure 1, Rows B.E) showed less intense deposition of abnormal prion protein, except in the LC, the NTS and the cerebellum, where more abnormal PrP accumulated (Figure 1, Columns J,M,H). Spongiosis and gliosis were widespread but with different degrees in different brainstem nuclei. We also observed abnormal PrP deposition in the tracts of the cranial nerves (Figure S2C,D) and in the Virchow-Robin spaces and in the brain parenchyma directly surrounding them (Figure S2E,F). This feature was absent in terminally ill *MloxP* mice, raising the possibility that it was an effect of prolonged production of abnormal prion protein due to increased survival in (recombined) NFH-Cre/*MloxP* mice.

Semi-quantitative cross-regional assessment of spongiosis, gliosis and PrP deposits reveals differential patterns of prion pathology progression in brainstem nuclei

The LC, the NTS and the PBC, identified as first areas of prion protein accumulation, have an important role in the control of respiratory and cardiac activity. We hypothesized that their cellular impairment may correlate with clinical onset and they could indeed be relevant candidates for clinical target areas of prion disease. Following this initial phase, the kinetics of pathology progression in these nuclei in ME7-inoculated MloxP and NFH-Cre/ MloxP shows a sharp rise in PrP deposition in the LC, olive and the NTS initially, followed by other areas 'catching up' with prion protein deposition towards the late disease stage. In RML-inoculated animals, the LC is most affected, followed by TN and PBN. To generate a comprehensive map (Figure 1) of the pathologies 'spongiosis, PrP deposition and gliosis', we computed the average scores of all nuclei in at least three experimental animals. Visualization using a 'heatmap' algorithm reveals early onsets and regional differences that are in addition quantified by forming average values and their standard deviations. We show here that in early stages spongiosis, gliosis and PrP develop more synchronously in ME7 (SD of scores 0.39) than in RML-inoculated animals (SD of scores 0.61) (Figure 1A,D). Later during disease progression, the overall SD equalizes between the two inoculum groups, confirming the visual impression that the spongiosis, gliosis and PrP deposition 'saturate'.

The LC (Figure 1, Column J; Figure 5)

At 6 wpi, the deposition in the LC of RML-inoculated *MloxP* mice was of intermediate intensity (Figure 5A), whereas in the PrP-depleted NFH-Cre/*MloxP* mice, it was less pronounced (Figure 5D). At 12 wpi, the LC of terminally ill *MloxP* mice showed strong PrP accumulation (Figure 1F, Column J; Figure 5D) and mild spongiosis (Figure 5I) while at the same time the asymptomatic recombined NFH-Cre/*MloxP* mice showed intermediate

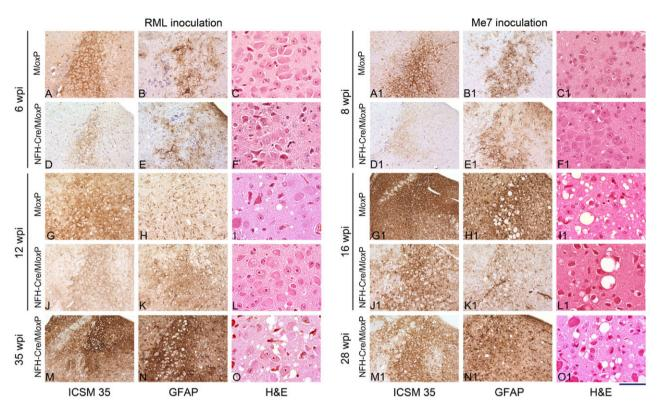

Figure 5. Progression of prion pathology in the locus coeruleus of RML- and ME7-inoculated *MloxP* and NFH-Cre/*MloxP* mice. Sections were immunostained with ICSM35 antibody for abnormal PrP deposition (left column; RML: A,D,G,J,M; ME7: A1,D1,G1,J1,M1), anti-GFAP antibody for detection of astrocytosis (middle column; RML: B,E,H,K,N; ME7: B1,E1,H1,K1,N1), and stained with haematoxylin and eosin (H&E) to assess spongiform changes (right column; RML: C,F,I,L,O; ME7: C1,F1,I1,L1,O1). A–O Pathology in RML inoculated brains: at 6 wpi, there is synaptic PrP^{Sc} deposition in *MloxP* mice (A), or a mild granular deposition in depleted NFH-Cre/*MloxP* mice (D). No difference in gliosis (B,E) and no spongiosis (C,F). At 12 wpi (G–L), strong accumulation in the LC of terminally ill *MloxP* mice (G), but not in NFH-Cre/*MloxP* mice (I) but not in NFH-Cre/*MloxP* mice (L). **M–O** terminally ill NFH-Cre/*MloxP* mice (H). Spongiform changes in *MloxP* mice (I) but not in NFH-Cre/*MloxP* mice (L). **M–O** terminally ill NFH-Cre/*MloxP* mice was intermediate (A1) and less intense in NFH-Cre-*MloxP* mice (D1) and there was mild gliosis and no spongiosis (B1,C1,E1,F1). At 16 wpi, *MloxP* mice were terminally ill and showed strong PrP accumulation, gliosis and spongiosis in and beyond the LC (G1,H1,I1), whereas asymptomatic NFH-Cre-*MloxP* were less affected (J1,K1,L1). In terminally ill NFH-Cre-*MloxP* mice, there was severe LC pathology (M1,N1,O1). Scale bar = 160 µm in all immunostained sections and 80 µm in the H&E stained sections.

levels of PrP accumulation (Figure 1**D**, Column **J**; Figure 5**J**) and little spongiosis (Figure 5**L**), due to the depletion of host PrP^c. Terminally ill NFH-Cre/*Mlox*P showed severe spongiosis, gliosis and prion protein accumulation (Figure 1**F**; Figure 5**M**–**O**).

ME7-infected *MloxP* mice showed moderate PrP accumulation at 8 wpi (Figure 5A1), more than in NFH-Cre/*MloxP* mice (Figure 5D1), whereas gliosis was similar (Figure 5B1,E1), and no spongiosis was present (Figure 5C1,F1). Terminally ill ME7-infected *MloxP* mice (16 wpi) showed much heavier PrP accumulation, gliosis and spongiosis than NFH-Cre-*MloxP* mice at the corresponding time point (Figure 5G1–L1). Terminally ill NFH-Cre-*MloxP* mice (28 wpi) showed strong abnormal PrP

accumulation and spongiosis in the LC, whereas the surrounding areas were almost spared from prion accumulation; gliosis was severe in the LC and surrounding nuclei (Figure 1C, Column J; Figure 5M1–O1).

The nucleus of the solitary tract (Figure 1, Column M; Figure 6)

At 6 wpi, the NTS of RML-inoculated *MloxP* mice was affected by mild abnormal PrP accumulation and gliosis (Figure 6**A**,**B**), whereas in NFH-Cre/*MloxP* mice there was less abnormal PrP accumulation but a similar degree of gliosis (Figure 6**D**,**E**). At 12 wpi, PrP deposition, spongiosis and gliosis had increased in *MloxP* mice but not

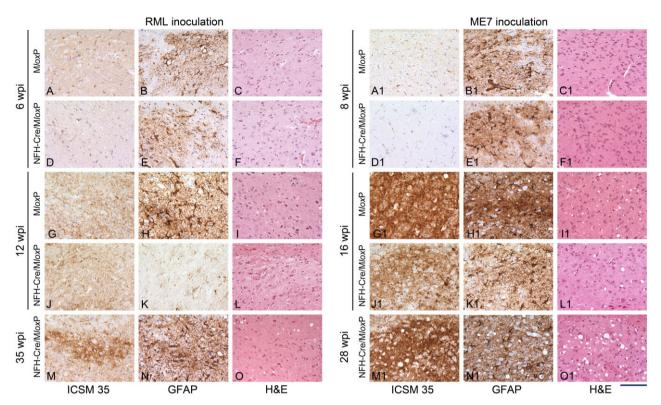

Figure 6. Progression of prion pathology in the nucleus of the solitary tract of RML- and ME7-inoculated *MloxP* and NFH-Cre/*MloxP* mice. Sections were immunostained with ICSM35 antibody for abnormal PrP deposition (left columns) anti-GFAP antibody for detection of astrocytosis (middle columns) and stained with haematoxylin and eosin (H&E) to assess spongiform changes (right columns). (**A–O**) RML inoculated *MloxP* mice (6 wpi) showed mild abnormal PrP accumulation, gliosis and no spongiosis (**A–C**). At the same time, NFH-Cre-*MloxP* mice showed a similarly mild pathology (**D–F**). At 12 wpi, terminally ill *MloxP* mice (**G–I**) showed more PrP accumulation, strong gliosis and minimal spongiosis. At the same time NFH-Cre/*MloxP* mice showed similar PrP accumulation but less gliosis and no spongiosis (**J–L**). Terminally ill NFH-Cre-*MloxP* mice showed stronger PrP accumulation, gliosis and spongiosis, similar to terminally ill *MloxP* mice (**G–I**). **A1–O1** ME7-inoculated mice showed minimal PrP deposition, no spongiosis and moderate gliosis at 8 wpi (**A1–F1**) and a rapid progression to a more severe pathology at 16 wpi, when *MloxP* mice are terminall (**G1–L1**). At end stage (**M1–O1**), NFH-Cre/*MloxP* mice showed severe pathology with abundant PrP, intense gliosis and moderate spongiosis. Scale bar = 160 µm.

in depleted NFH-Cre/*MloxP* mice (Figure 6G–L). In terminally ill NFH-Cre-*MloxP* mice (35 wpi), reactive gliosis (Figure 6N) was similar to that in terminally ill *MloxP* mice (Figure 6H), and abnormal PrP accumulation was even stronger than in *MloxP* mice (compare Figure 6M,G).

ME7-inoculated mice showed minimal granular deposition of abnormal PrP in the NTS at 8 wpi, a similar degree of gliosis and no spongiosis (Figure 6A1–F1). By 16 wpi, *Mlox*P mice showed a substantial aggravation of pathology, with severe PrP accumulation, gliosis and spongiosis, (Figure 6G1–I1), whereas NFH-Cre/*Mlox*P mice showed reduced pathology (Figure 6J1–L1). At the end stage (28 wpi), pathology in NFH-Cre/*Mlox*P mice (Figure 6M1–O1) was similar to 16 wpi *Mlox*P mice.

The PBC (Figure 1, Column O; Figure 7)

At 6 wpi, the PBC of RML-infected *MloxP* mice showed mild accumulation and gliosis and no spongiosis (Figure 7A–C). Almost no pathology was seen in NFH-Cre/*MloxP* mice (Figure 7E–G). Upon disease progression, the effect of recombination became more evident: at 12 wpi, when RML-infected *MloxP* mice were terminally ill and RML-infected NFH-Cre/*MloxP* mice were asymptomatic, *MloxP* mice had more prominent pathology than recombined NFH-Cre/*MloxP* mice (compare Figure 7I–K and M–O). Terminally ill NFH-Cre/*MloxP* mice (35 wpi) showed the same pathology (Figure 7Q–S) as terminal (12 wpi) *MloxP* mice (Figure 1F).

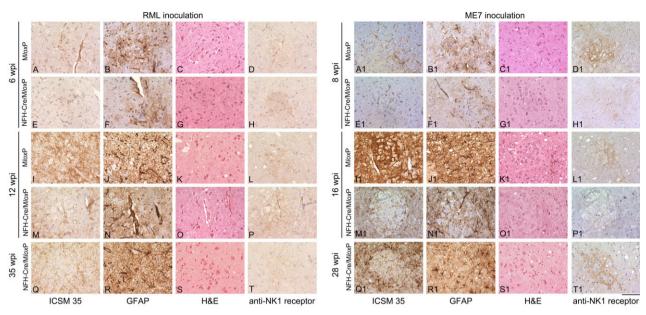

Figure 7. Progression of prion pathology in the pre-Bötzinger complex of RML-and ME7-inoculated *Mlox*P and NFH-Cre/*Mlox*P mice. Sections were immunostained with ICSM35 antibody for abnormal PrP deposition (left column) anti-GFAP antibody for detection of astrocytosis (second column) and stained with haematoxylin and eosin (H&E) to assess spongiform changes (third column) and NK1 Receptor (right column). A–T RML-inoculated *Mlox*P mice (6 wpi) showed mild to moderate abnormal PrP accumulation, gliosis and no spongiosis (A–C). At the same time, NFH-Cre/*Mlox*P mice showed a similarly mild pathology (E–G). At 12 wpi, terminally ill *Mlox*P mice (I–K) showed more PrP accumulation, strong gliosis and minimal spongiosis. At the same time NFH-Cre/*Mlox*P mice showed similar PrP accumulation but less gliosis and no spongiosis (M–O). Terminally ill NFH-Cre-*Mlox*P mice showed still a moderate PrP accumulation, gliosis and spongiosis, similar to terminally ill *Mlox*P mice (I–K). There is some inconsistency of progression, as the gliosis in (E) is stronger than that in (K), indicating a possible variance in transgene recombination efficacy. The right column demonstrates the NK1R immunolabelling of the pre-Bötzinger complex. A1–T1 ME7-inoculated *Mlox*P and NFH-Cre/*Mlox*P mice show minimal PrP deposition, no spongiosis and moderate gliosis at 8 wpi (A1–C1, E1–G1). At 16 wpi more severe pathology, with abundant PrP deposition, severe gliosis and spongiosis was observed in terminally sick *Mlox*P mice (I1–K1) but not asymptomatic NFH-Cre/*Mlox*P mice (M1–O1). At end stage (Q1–S1), NFH-Cre/*Mlox*P mice showed severe pathology with abundant PrP, intense gliosis and moderate spongiosis. Right column, NK1R immunolabelling to verify the pre-Bötzinger complex. Scale bar = 160 μm.

In ME7-infected MloxP mice, there was mild pathology, similar to NFH-Cre/MloxP mice (Figure 7A1–C1 and E1–G1). At 16 wpi, terminally ill MloxP mice showed strong prion protein deposition, gliosis and spongiosis (Figure 7I1–K1; Figure 1C, average PrP score 2.7), whereas NFH-Cre/MloxP mice showed only mild PrP deposition (Figure 7M1–O1; Figure 1A, average PrP score 1.5). Terminally ill NFH-Cre/MloxP mice (Figure 7Q1–S1) showed the effect of PrP depletion, with levels of reactive gliosis and spongiosis comparable with terminally ill MloxP mice but reduced PrP accumulation (Figure 1A, average PrP score 2.0).

In summary, in both RML- and ME7-inoculated MloxP and NFH-Cre/MloxP mice, the appearance of spongiosis in the LC, NTS and PBC, which were the first areas of pathology, correlate with the appearance of clinical signs. As neurodegeneration in these nuclei correspond to manifestation of clinical phenotype and because of their fundamental role in control of autonomic function, we speculate that these nuclei may represent clinical target areas of prion disease.

Analysis of recombination in the LC, the nucleus of the solitary tract and the PBC

PrP-depleted NFH-Cre/*MloxP* mice survive significantly longer than non-recombined *MloxP* mice but accumulate prion protein and infectivity (Figures 1,2,4–6). This is reflected in the heavy accumulation of prion protein in the brainstem of NFH-Cre/*MloxP* mice. At their asymptomatic stages, LC, NTS and PBC were the first areas to accumulate prion protein and to develop spongiform changes. Sustained survival of NFH-Cre/*MloxP* mice is due to PrP deletion in specific neuronal populations [26]. We there-

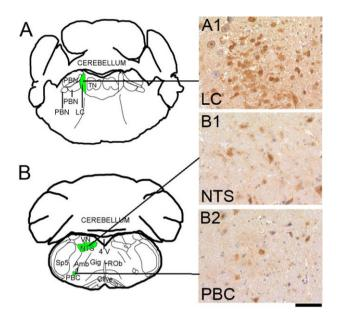

Figure 8. Cre-mediated recombination in the locus coeruleus (LC), the nucleus of the solitary tract (NTS) and the pre-Bötzinger complex (PBC) of NFH-Cre/ROSA26 mice. A,B schematic representations adapted from the Paxinos Mouse Atlas, coordinates -5.34 mm (A) and -6.84 mm (B) from Bregma. A1,B1,B2 β -galactosidase immunoreactivity in the LC (A1), the NTS (B1) and the PBC (B2) of NFH-Cre/ROSA26 mice. Immunostaining for β -galactosidase is characterized by a diffuse accumulation in the cytoplasm as well as few small intracellular cytoplasmic inclusions. In the LC, ca. half of the cells express β -galactosidase, indicating partial recombination (A1). In the nucleus of the solitary tract (B1) and in the pre-Bötzinger complex (B2), recombination was less widespread. Scale bar = 80 μ m.

fore analysed the Cre-mediated recombination in the brainstem, by crossing NFH-Cre mice with ROSA26^{lox} reporter mice, which express β -galactosidase upon Cremediated removal of a stop codon between the ROSA26 promoter and the lacZ gene [30]. Brainstem sections from NFH-Cre/ROSA26 mice encompassing the LC, the NTS and the PBC were stained with an anti- β -galactosidase antibody. In this reporter strain, β -galactosidase diffusely accumulates in the cytoplasm and typically also forms small intracellular cytoplasmic inclusions that can be visualized by immunostaining. In the LC, we found that approximately half of the cells accumulate β galactosidase, indicating partial recombination. In the NTS and PBC, recombination was less frequent but still evident (Figure 8A1-B2). These data suggest that Cremediated recombination in the target areas was incomplete, which could explain why the LC, NTS and PBC ultimately developed prion pathology.

Discussion

We studied the disease progression in the brainstem of prion-infected mice in PrP overexpressing MloxP and PrPdepleted NFH-Cre/MloxP mice to evaluate the clinical target areas of prion disease. Signs of functional impairment of the brainstem in humans are vertigo, nystagmus (inferior vestibular nucleus and inferior cerebellar peduncle), nausea and vomiting (area postrema), dysarthria and dysphonia (nucleus ambiguus), singultus (respiratory centre of the reticular formation), ipsilateral flaccid hypoglossal nerve palsy, hemiplegia (contralateral to lesion) with Babinski's sign (contralateral to lesion) and posterior column hypaesthesia (that is hypaesthesia to touch and pressure, with impaired position sense). Syndrome of the caudal base of the pons present with ipsilateral abducens palsy and nuclear facial palsy, analgesia, thermanaesthesia, and impairment of touch, position and vibration sense. Although only selected clinical signs can be monitored in mice with progressive prion disease, a number of key brainstem signs could be mapped to the nuclei that showed early and most progressive prion pathology, including early (clumsiness or lack of coordination, insomnia) and late symptoms in sporadic and iatrogenic CJD (visual deterioration and eventual blindness, myoclonus and paralysis, slurred speech, difficulty swallowing and incontinence). Here, prion pathology first occurs in the thalamus and brainstem in PrP overexpressing RML-inoculated [27] and ME7-inoculated mice (Figure S3) and subsequently spreads to other brain areas. The first brainstem target areas of prion pathology are the LC, NTS and PBC. Due to Cre-mediated recombination and removal of neuronal PrP^c, prion-infected NFH-Cre/MloxP mice survive two- to threefold longer than MloxP mice, depending on the prion strain (RML or ME7). Although still significantly prolonged, the survival in RML-inoculated NFH-Cre/MloxP mice was shorter than seen previously, thought to be caused by a shift of recombination efficiency and timing in this line over multiple generations [26]. However, ultimately, terminal ill mice all show severe spongiosis in the LC, NTS and PBC. The rate of progression of pathology in these nuclei is slower in NFH-Cre/MloxP mice because of partial neuronal PrP^c removal through Cre-mediated PrP excision. As determination of PrP^c via biochemical or immunohistochemical means would be inaccurate due to the variability between adjacent anatomical areas or even between individual cells in an area, we used a high-resolution histological assessment

of recombination using NFH-Cre mice crossed with the ROSA26^{LoxP} reporter mouse strain [30] to assess efficacy of recombination in the postulated target areas. Indeed, by determining the recombination using the surrogate marker β -galactosidase in NFH-Cre/ROSA26^{LoxP} mice, we show that Cre-mediated recombination is incomplete in these areas (Figure 8), and hence NFH-Cre/MloxP mice are not completely spared by prion pathology.

Key clinical target areas of prion disease have been defined as critical vulnerable areas, in which prion-induced neurodegeneration must occur for clinical disease to develop [23]. A strain associated tropism have been suggested and may explain the difference in PrP colonization dynamics and anatomical involvement in RML- and ME7inoculated mice [33,34]. The vital role of the LC, NTS and PBC in controlling autonomic functions suggests that neurodegeneration of these areas are likely to contribute to the development of clinical symptoms. The LC is implicated in autonomic activities, such as control of respiration [35-37] and cardiovascular function [38], in keeping with symptoms of terminally ill CID patients. Specifically, LC neurones participate in the central respiratory network [39] and exhibit chemosensitive signalling behaviour [40,41]. Pathological involvement of the LC is also known in Rett syndrome [42], and multiple system atrophy (MSA) [43].

The nucleus of the solitary tract is a relay nucleus for integration and modulation of autonomic activity. Many NTS neurones have respiratory-related activity and central respiratory modulation [44–46], detect changes in pCO2 in vivo, respond directly to acid in vitro [47] and respond to arterial baroreceptors [48–50]. It has been suggested that NTS neurones may have a role in impaired ventilator response MSA when activated by hypoxia [51]. The NTS is one of the first areas of prion accumulation in a model of oral infection, thought to ascend via the dorsal motor nucleus of the vagal nerve [52]. Our findings suggest that the NTS is also a particularly vulnerable area upon intracranial inoculation. Autonomic disturbances are key clinical signs in terminal CJD.

PBC neurones are characterized by neurokinin 1 receptor immunoreactivity [53]. We took advantage of this property to confirm the identity of the group of cells showing early abnormal PrP accumulation in the ventral medulla. The PBC is the centre of respiratory rhythm generation [54–58], and ex vivo studies of abolishing PBC function stops rhythm generation [58]. Impairment of

PBC function plays a role in Rett syndrome [59], sudden infant death syndrome [60] and MSA [51]. The role of these nuclei (LC, NTS and PBC) in controlling respiratory and cardiac activity and their early involvement in prion pathology suggest they could represent clinical target areas of prion disease. In both RML-and ME7-inoculated NFH-Cre/*MloxP* mice (that is mice with reduced PrP expression), LC and NTS showed severe PrP accumulation, spongiosis and gliosis. In our model, Cre-mediated recombination in the clinical target areas (LC, NTS and PBC) is incomplete, and this could explain that these nuclei ultimately succumb to prion pathology.

Although previous work investigated the kinetics of prion accumulation in the brain of hamsters and transgenic mice expressing hamster PrP [61], to our knowledge, this is the first detailed histopathological analysis of prion disease in the brainstem of experimental mice. However, prion disease-related pathology in nuclei involved in control of autonomic functions has been reported for different experimental and naturally occurring prion diseases. In hamsters, orally infected with 263K prions, the dorsal motor nucleus of the vagus nerve followed by the NTS were found to be the first target areas of prion pathology [52]. Involvement of the vagus nerve and the NTS has been reported also in natural and experimental cases of BSE in cattle, confirming the vagal parasympathetic fibre as a route for spreading of prion from periphery to the CNS [62,63]. Bradycardia, as an effect of increased vagal tone [64.65] and heart rate variability [66], has been reported in cattle orally challenged with BSE, but ECG variability does not correlate with evidences of heart disease [67]. In a murine model of BSE, early vulnerability of the central serotonergic system was supported by behavioural and anatomical-pathological observation [68]. Moreover, in BSE-infected cattle, spongiform lesions and abnormal PrP accumulation was reported in the auditory brainstem nuclei and associated with clinical dysfunction of the auditory system, providing a rationale to use auditory dysfunction as a test for antemortem BSE diagnosis [69].

In summary, we followed the progression of prion pathology in the motor and autonomic centres of the brainstem in mice intracerebrally inoculated with prions and found that LC, NTS and PBC are areas of early prion deposition. As their degeneration corresponds to the manifestation of the clinical phenotype and because of their fundamental role in control of autonomic function, we hypothesize that these nuclei play a role in target areas

of prion disease, in particular in the view of the significant overlap to neurological signs in human sporadic CJD.

Acknowledgements

This work was funded by the UK Medical Research Council. JC is a director and shareholder of D-Gen Limited (supplier of antibody ICSM35), an academic spin-out company working in the field of prion disease diagnosis, decontamination, and therapeutics. Part of the work was undertaken at UCLH/UCL who received funding from the Department of Health's NIHR Biomedical Research Centre's funding scheme (SB). The MRC Biological Service Facility provided excellent animal care and husbandry. We thank Jacqueline Linehan, Catherine O'Malley, Lorraine Spence and Caroline Powell for excellent histological assistance. We also thank Mr Ray Young for assistance with graphics.

Statement of authorship

Ilaria Mirabile: conducted, executed and analysed the experiments, prepared figures and drafted manuscript. Parmjit Jat: molecular biology support and expertise. Sebastian Brandner: histology analysis and expertise and wrote the manuscript. John Collinge: conception and hypothesis, general guidance and funding.

References

- 1 Bruce ME, McBride PA, Farquhar CF. Precise targeting of the pathology of the sialoglycoprotein, PrP, and vacuolar degeneration in mouse scrapie. *Neurosci Lett* 1989; 102: 1–6
- 2 Bruce ME. Serial studies on the development of cerebral amyloidosis and vacuolar degeneration in murine scrapie. *J Comp Pathol* 1981; **91**: 589–97
- 3 Liberski PP, Sikorska B, Hauw JJ, Kopp N, Streichenberger N, Giraud P, Boellaard J, Budka H, Kovacs GG, Ironside J, Brown P. Ultrastructural characteristics (or evaluation) of Creutzfeldt-Jakob disease and other human transmissible spongiform encephalopathies or prion diseases. *Ultrastruct Pathol* 2010; **34**: 351–61
- 4 Kovacs GG, Budka H. Prion diseases: from protein to cell pathology. *Am J Pathol* 2008; **172**: 555–65
- 5 Liberski PP, Ironside JW. An outline of the neuropathology of transmissible spongiform encephalopathies (prion diseases). *Folia Neuropathol* 2004; **42** (Suppl. B): 39–58
- 6 Laszlo L, Lowe J, Self T, Kenward N, Landon M, McBride T, Farquhar C, McConnell I, Brown J, Hope J, Mayer RJ. Lysosomes as key organelles in the pathogenesis of prion encephalopathies. *J Pathol* 1992; **166**: 333–41

- 7 Griffith JS. Self-replication and scrapie. *Nature* 1967; **215**: 1043–4
- 8 Prusiner SB. Novel proteinaceous infectious particles cause scrapie. *Science* 1982; **216**: 136–44
- 9 Collinge J, Clarke AR. A general model of prion strains and their pathogenicity. *Science* 2007; **318**: 930–6
- 10 Come JH, Fraser PE, Lansbury PT Jr. A kinetic model for amyloid formation in the prion diseases: importance of seeding. *Proc Natl Acad Sci U S A* 1993; 90: 5959–63
- 11 Brandner S, Isenmann S, Raeber A, Fischer M, Sailer A, Kobayashi Y, Marino S, Weissmann C, Aguzzi A. Normal host prion protein necessary for scrapie-induced neurotoxicity. *Nature* 1996; **379**: 339–43
- 12 Hill AF, Joiner S, Linehan J, Desbruslais M, Lantos PL, Collinge J. Species-barrier-independent prion replication in apparently resistant species. *Proc Natl Acad Sci U S A* 2000; **97**: 10248–53
- 13 Sandberg MK, Al-Doujaily H, Sharps B, Clarke AR, Collinge J. Prion propagation and toxicity in vivo occur in two distinct mechanistic phases. *Nature* 2011; 470: 540–2
- 14 Sandberg MK, Al-Doujaily H, Sharps B, De Oliveira MW, Schmidt C, Richard-Londt A, Lyall S, Linehan JM, Brandner S, Wadsworth JD, Clarke AR, Collinge J. Prion neuropathology follows the accumulation of alternate prion protein isoforms after infective titre has peaked. *Nat Commun* 2014; 5: 4347
- 15 Hill AF, Collinge J. Subclinical prion infection. Trends Microbiol 2003; 11: 578–84
- 16 Field EJ, Raine CS, Joyce G. Scrapie in the rat: an electronmicroscope study. I. Amyloid bodies and deposits. Acta Neuropathol (Berl) 1967; 8: 47–56
- 17 Liberski PP. Astrocytic reaction in experimental scrapie in hamsters. J Comp Pathol 1987; 97: 73–8
- 18 Manuelidis L, Tesin DM, Sklaviadis T, Manuelidis EE. Astrocyte gene expression in Creutzfeldt-Jakob disease. Proc Natl Acad Sci U S A 1987; 84: 5937–41
- 19 Merz GS, Schwenk V, Schuller Levis G, Gruca S, Wisniewski HM. Isolation and characterization of macrophages from scrapie-infected mouse brain. Acta Neuropathol (Berl) 1987; 72: 240–7
- 20 Williams AE, Lawson LJ, Perry VH, Fraser H. Characterization of the microglial response in murine scrapie. *Neuropathol Appl Neurobiol* 1994; 20: 47–55
- 21 Muramoto T, Kitamoto T, Tateishi J, Goto I. The sequential development of abnormal prion protein accumulation in mice with Creutzfeldt-Jakob disease. *Am J Pathol* 1992; **140**: 1411–20
- 22 Kimberlin RH. Invasion of the CNS by Scrapie Agent and Its Spread to Different Parts of the Brain, Paris: Masson, 1983
- 23 Kimberlin RH, Cole S, Walker CA. Pathogenesis of scrapie is faster when infection is intraspinal instead of intracerebral. *Microb Pathog* 1987; 2: 405–15
- 24 Kimberlin RH, Walker CA. Pathogenesis of scrapie (strain 263K) in hamsters infected intracerebrally, intraperitoneally or intraocularly. J Gen Virol 1986; 67: 255–63

[@] 2014 The Authors. Neuropathology and Applied Neurobiology published by John Wiley & Sons Ltd on behalf of British Neuropathological Society

- 25 Iwasaki Y, Hashizume Y, Yoshida M, Kitamoto T, Sobue G. Neuropathologic characteristics of brainstem lesions in sporadic Creutzfeldt-Jakob disease. *Acta Neuropathol* 2005; 109: 557–66
- 26 Mallucci G, Dickinson A, Linehan J, Klohn PC, Brandner S, Collinge J. Depleting neuronal PrP in prion infection prevents disease and reverses spongiosis. *Science* 2003; 302: 871–4
- 27 White MD, Farmer M, Mirabile I, Brandner S, Collinge J, Mallucci GR. Single treatment with RNAi against prion protein rescues early neuronal dysfunction and prolongs survival in mice with prion disease. *Proc Natl Acad Sci U S* A 2008; **105**: 10238–43
- 28 Mallucci GR, White MD, Farmer M, Dickinson A, Khatun H, Powell AD, Brandner S, Jefferys JG, Collinge J. Targeting cellular prion protein reverses early cognitive deficits and neurophysiological dysfunction in prion-infected mice. *Neuron* 2007; **53**: 325–35
- 29 Mallucci GR, Ratte S, Asante EA, Linehan J, Gowland I, Jefferys JG, Collinge J. Post-natal knockout of prion protein alters hippocampal CA1 properties, but does not result in neurodegeneration. *EMBO J* 2002; **21**: 202– 10
- 30 Soriano P. Generalized lacZ expression with the ROSA26 Cre reporter strain. *Nat Genet* 1999; **21**: 70–1
- 31 Sauer B. Manipulation of transgenes by site-specific recombination: use of Cre recombinase. *Methods Enzymol* 1993; **225**: 890–900
- 32 DeArmond SJ, Yang SL, Lee A, Bowler R, Taraboulos A, Groth D, Prusiner SB. Three scrapie prion isolates exhibit different accumulation patterns of the prion protein scrapie isoform. *Proc Natl Acad Sci U S A* 1993; **90**: 6449–53
- 33 Hannaoui S, Maatouk L, Privat N, Levavasseur E, Faucheux BA, Haik S. Prion propagation and toxicity occur in vitro with two-phase kinetics specific to strain and neuronal type. *J Virol* 2013; 87: 2535–48
- 34 Langevin C, Andreoletti O, Le Dur A, Laude H, Beringue V. Marked influence of the route of infection on prion strain apparent phenotype in a scrapie transgenic mouse model. *Neurobiol Dis* 2011; 41: 219–25
- 35 Biancardi V, Bicego KC, Almeida MC, Gargaglioni LH. Locus coeruleus noradrenergic neurons and CO2 drive to breathing. *Pflugers Arch* 2008; 455: 1119–28
- 36 Fabris G, Anselmo-Franci JA, Branco LG. Role of nitric oxide in hypoxia-induced hyperventilation and hypothermia: participation of the locus coeruleus. *Braz J Med Biol Res* 1999; **32**: 1389–98
- 37 Oyamada Y, Ballantyne D, Muckenhoff K, Scheid P. Respiration-modulated membrane potential and chemosensitivity of locus coeruleus neurones in the in vitro brainstem-spinal cord of the neonatal rat. *J Physiol* 1998; **513** (Pt 2): 381–98
- 38 Sved AF, Felsten G. Stimulation of the locus coeruleus decreases arterial pressure. Brain Res 1987; 414: 119– 32

- 39 Coates EL, Li A, Nattie EE. Widespread sites of brain stem ventilatory chemoreceptors. J Appl Physiol (1985) 1993; 75: 5–14
- 40 Elam M, Yao T, Thoren P, Svensson TH. Hypercapnia and hypoxia: chemoreceptor-mediated control of locus coeruleus neurons and splanchnic, sympathetic nerves. *Brain Res* 1981; **222**: 373–81
- 41 Filosa JA, Dean JB, Putnam RW. Role of intracellular and extracellular pH in the chemosensitive response of rat locus coeruleus neurones. *J Physiol* 2002; **541**: 493–509
- 42 Taneja P, Ogier M, Brooks-Harris G, Schmid DA, Katz DM, Nelson SB. Pathophysiology of locus ceruleus neurons in a mouse model of Rett syndrome. *J Neurosci* 2009; **29**: 12187–95
- 43 Benarroch EE, Schmeichel AM, Low PA, Sandroni P, Parisi JE. Loss of A5 noradrenergic neurons in multiple system atrophy. *Acta Neuropathol* 2008; 115: 629– 34
- 44 Bailey TW, Hermes SM, Andresen MC, Aicher SA. Cranial visceral afferent pathways through the nucleus of the solitary tract to caudal ventrolateral medulla or paraventricular hypothalamus: target-specific synaptic reliability and convergence patterns. *J Neurosci* 2006; **26**: 11893–902
- 45 Kubin L, Alheid GF, Zuperku EJ, McCrimmon DR. Central pathways of pulmonary and lower airway vagal afferents. *J Appl Physiol (1985)* 2006; **101**: 618–27
- 46 Weston M, Wang H, Stornetta RL, Sevigny CP, Guyenet PG. Fos expression by glutamatergic neurons of the solitary tract nucleus after phenylephrine-induced hypertension in rats. *J Comp Neurol* 2003; **460**: 525–41
- 47 Dean JB, Bayliss DA, Erickson JT, Lawing WL, Millhorn DE. Depolarization and stimulation of neurons in nucleus tractus solitarii by carbon dioxide does not require chemical synaptic input. *Neuroscience* 1990; **36**: 207–16
- 48 Paton JF. Pattern of cardiorespiratory afferent convergence to solitary tract neurons driven by pulmonary vagal C-fiber stimulation in the mouse. *J Neurophysiol* 1998; **79**: 2365–73
- 49 Paton JF. The Sharpey-Schafer prize lecture: nucleus tractus solitarii: integrating structures. *Exp Physiol* 1999; 84: 815–33
- 50 Rogers RF, Paton JF, Schwaber JS. NTS neuronal responses to arterial pressure and pressure changes in the rat. *Am J Physiol* 1993; **265**: R1355–68
- 51 Benarroch EE. Brainstem respiratory control: substrates of respiratory failure of multiple system atrophy. *Mov Disord* 2007; **22**: 155–61
- 52 Beekes M, McBride PA, Baldauf E. Cerebral targeting indicates vagal spread of infection in hamsters fed with scrapie. *J Gen Virol* 1998; **79** (Pt 3): 601–7
- 53 Gray PA, Rekling JC, Bocchiaro CM, Feldman JL. Modulation of respiratory frequency by peptidergic input to rhythmogenic neurons in the pre-Botzinger complex. *Science* 1999; **286**: 1566–8

[@] 2014 The Authors. Neuropathology and Applied Neurobiology published by John Wiley & Sons Ltd on behalf of British Neuropathological Society

- 54 Funk GD, Smith JC, Feldman JL. Generation and transmission of respiratory oscillations in medullary slices: role of excitatory amino acids. *J Neurophysiol* 1993; 70: 1497–515
- 55 Koshiya N, Smith JC. Neuronal pacemaker for breathing visualized in vitro. *Nature* 1999; **400**: 360–3
- 56 Ramirez JM, Richter DW. The neuronal mechanisms of respiratory rhythm generation. *Curr Opin Neurobiol* 1996; 6: 817–25
- 57 Rekling JC, Feldman JL. PreBotzinger complex and pacemaker neurons: hypothesized site and kernel for respiratory rhythm generation. *Annu Rev Physiol* 1998; 60: 385–405
- 58 Smith JC, Ellenberger HH, Ballanyi K, Richter DW, Feldman JL. Pre-Botzinger complex: a brainstem region that may generate respiratory rhythm in mammals. *Science* 1991; **254**: 726–9
- 59 Mironov SL, Skorova E, Hartelt N, Mironova LA, Hasan MT, Kugler S. Remodelling of the respiratory network in a mouse model of Rett syndrome depends on brain-derived neurotrophic factor regulated slow calcium buffering. *J Physiol* 2009; **587**: 2473–85
- 60 Pena F. PACAP modulates the respiratory rhythm generated in the brainstem slice preparation. *Adv Exp Med Biol* 2010; **669**: 119–22
- 61 Hecker R, Taraboulos A, Scott M, Pan KM, Yang SL, Torchia M, Jendroska K, DeArmond SJ, Prusiner SB. Replication of distinct scrapie prion isolates is region specific in brains of transgenic mice and hamsters. *Genes Dev* 1992; 6: 1213–28
- 62 Casalone C, Caramelli M, Crescio MI, Spencer YI, Simmons MM. BSE immunohistochemical patterns in the brainstem: a comparison between UK and Italian cases. *Acta Neuropathol* 2006; **111**: 444–9
- 63 Hoffmann C, Ziegler U, Buschmann A, Weber A, Kupfer L, Oelschlegel A, Hammerschmidt B, Groschup MH. Prions spread via the autonomic nervous system from the gut to the central nervous system in cattle incubating bovine spongiform encephalopathy. *J Gen Virol* 2007; **88**: 1048–55
- 64 Austin AR, Pawson L, Meek S, Webster S. Abnormalities of heart rate and rhythm in bovine spongiform encephalopathy. *Vet Rec* 1997; **141**: 352–7
- 65 Little CJ, Julu PO, Hansen S, Mellor DJ, Milne MH, Barrett DC. Measurement of cardiac vagal tone in cattle: a possible aid to the diagnosis of BSE. *Vet Rec* 1996; **139**: 527–8
- 66 Pomfrett CJ, Glover DG, Bollen BG, Pollard BJ. Perturbation of heart rate variability in cattle fed BSE-infected material. *Vet Rec* 2004; **154**: 687–91
- 67 Konold T, Bone GE, Simmons MM. Time and frequency domain analysis of heart rate variability in cattle affected by bovine spongiform encephalopathy. *BMC Res Notes* 2011; 4: 259
- 68 Vidal C, Herzog C, Haeberle AM, Bombarde C, Miquel MC, Carimalo J, Launay JM, Mouillet-Richard S, Lasmezas C, Dormont D, Kellermann O, Bailly Y. Early dysfunction of

central 5-HT system in a murine model of bovine spongiform encephalopathy. *Neuroscience* 2009; **160**: 731–43

69 Fukuda S, Okada H, Arai S, Yokoyama T, Mohri S. Neuropathological changes in auditory brainstem nuclei in cattle with experimentally induced bovine spongiform encephalopathy. *J Comp Pathol* 2011; **145**: 302–7

Supporting information

Additional Supporting Information may be found in the online version of this article at the publisher's web-site:

Figure S1. Scoring system used to evaluate prion pathology in the brainstem of prion inoculated animals. Spongiosis was scored considering the ratio between healthy tissue and vacuoles in a given nucleus, observed by H&E staining, as mild = 1 (A), intermediate = 2 (B) or severe = 3 (C). Abnormal PrP accumulation was scored according to synaptic density of abnormal PrP deposits (D, E, F) or granularity (G, H, I), as observed by ICSM 35 antibody staining. Synaptic density was scored as mild (D), intermediate = 2 (E) or severe = 3 (F); granularity was scored as mild = 1 (G), intermediate = 2 (H) or severe = 3 (I). Gliosis was scored taking into account proportion of reactive cells and the intensity of GFAP staining, as mild = 1 (J), intermediate = 2 (K) or severe = 3 (L). Scale bar = 160 μ m.

Figure S2. Abnormal PrP accumulation in the cranial nerves and in the Virchow-Robin space of RML and ME7 inoculated NFH-Cre/*Mlox*P mice. In RML and ME7 inoculated NFH-Cre/*Mlox*P mice PrP deposition was also found in areas spared in RML inoculated *Mlox*P mice, like the tracts of the cranial nerves (A, B, C, D) and the Virchow-Robin spaces (A, B, E, F), suggesting that the prolonged survival allows the spread of prions in areas not primarily targeted by the infection, and highlighted the similarity in the lesion profiles of RML and ME7 inoculated NFH-Cre/*Mlox*P mice. Scale bar = 2 mm (A, B); 60 µm (C–F).

Figure S3. Progression of abnormal PrP deposition in the brains of ME7 inoculated *MloxP* and NFH-Cre/*MloxP* mice. (A) It has been previously shown that in RML inoculated *MloxP* mice abnormal PrP deposition accumulates at 6 wpi in the brainstem. By 8 wpi it spreads to the hippocampus and the thalamus, than to the cortex (10 wpi) and by terminal stage it is diffuse in the whole brain (adapted from [30]). (B) ME7 inoculated *MloxP* and NFH-Cre/*MloxP* mice were time culled at different times post inoculation (wpi). 3 brains per group were analysed.

Abnormal PrP deposition in ME7 inoculated *MloxP* mice was first found at 8 wpi, in the thalamus and the brainstem; by 10 wpi it spread to the cortex and hippocampus and became more intense in the thalamus and brainstem; by 16 wpi it involved the cerebellum. At the end stage of the disease, (approximately 17 wpi) abnormal PrP accumulation was widespread in all brain areas, with maximal intensity in the thalamus and brainstem. In NFH-Cre/*MloxP* mice, the pattern of PrP deposition at 8 wpi was similar to that observed in *MloxP* mice, but at 10 wpi the abnormal PrP deposition was milder. At 12 wpi, intense staining was localized in the thalamus and brainstem; at approximately 16 wpi deposition spread to cerebellum, striatum, and cortex, but the thalamic nuclei, which were the first area of accumulation, and the hippocampus were spared. At 20 wpi the areas of maximal accumulation were: cortex, caudoputamen, frontal thalamus, posterior hippocampus, brainstem, and cerebellum. At the end stage of disease frontal hippocampus and ventral thalamic nuclei showed milder abnormal accumulation compared to end stage *MloxP* mice. Brains were stained with antibody ICSM35, scale bar = 1.7 mm for brains labelled with *; 2.2 mm for all the other brains.

> Received 28 May 2014 Accepted after revision 10 October 2014 Published online Article Accepted on 13 October 2014