A)

Parvocellular reticular nucleus in the brainstem



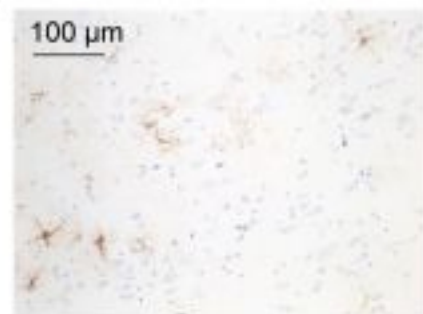

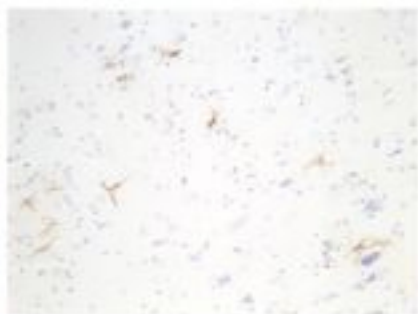

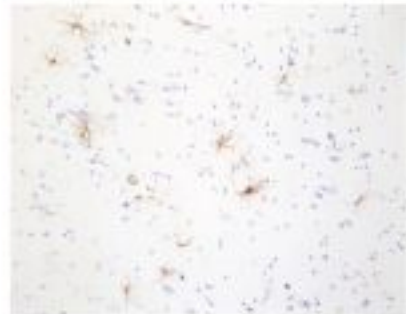

B)

Striatum



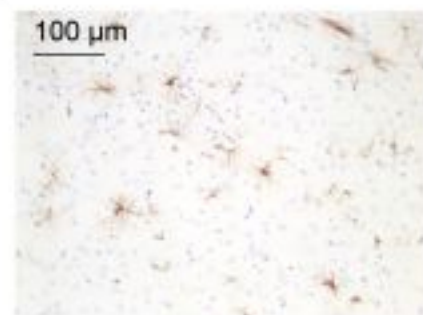

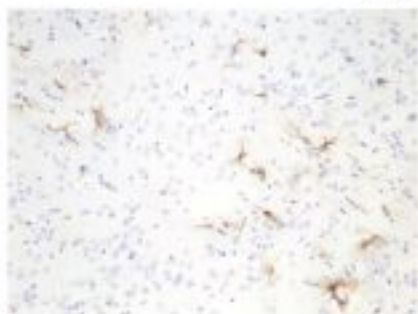

C)

Substantia nigra

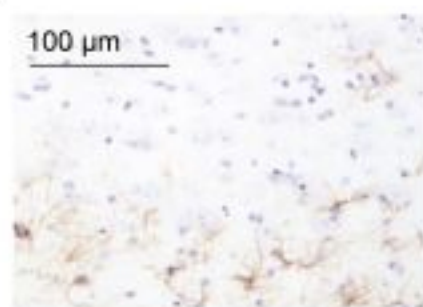

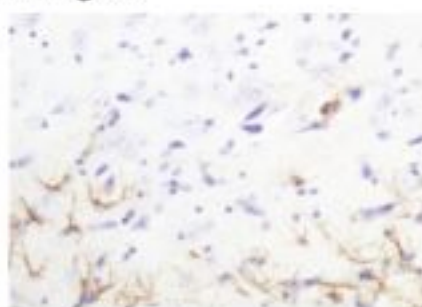

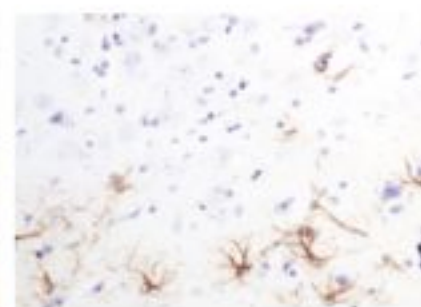

+/+ (for *L444P*/+)*L444P*/++/+ (for *KO*/+)*KO*/+