## Assessment of retinal vascular calibers as a biomarker of disease activity in

# **Birdshot chorioretinopathy**

Rupesh Agrawal<sup>1, 2, 3</sup> Nichole Joachim<sup>4</sup> Ling-Jun Li<sup>5, 6</sup> Jiaying Lee<sup>3</sup> Aniruddha Agarwal<sup>7</sup> Dawn A. Sim<sup>1, 2</sup> Pearse A. Keane<sup>1, 2</sup> Gerald Liew<sup>1, 4</sup> Carlos E. Pavesio<sup>1, 2</sup>

- 1. Moorfields Eye Hospital, NHS Foundation Trust, London, UK
- 2. Biomedical Research Centre, UCL Institute of Ophthalmology, London, UK
- 3. National Healthcare Group Eye Institute, Tan Tock Seng Hospital, Singapore
- 4. Center for Vision Research, Westmead Millennium Institute, University of Sydney, Sydney, Australia
- 5. Singapore Eye Research Institute, Singapore National Eye Centre, Singapore
- 6. Duke-NUS Graduate Medical School, Singapore
- Stanley M. Truhlsen Eye Institute, University of Nebraska Medical Center, Omaha, Nebraska.

## Corresponding author:

Mr. Carlos Pavesio,

Consultant,

Moorfields Eye Hospital,

Old Street, London EC1V 2PD

Email: <a href="mailto:carlos.pavesio@moorfields.nhs.uk">carlos.pavesio@moorfields.nhs.uk</a>

# **Keywords:**

Birdshot Chorioretinopathy (BCR);

Chorioretinitis;

Propensity score (PS);

Retinal vessel caliber;

Uveitis;

Vasculitis

**Summary statement:** This study describes vascular involvement in BCR and suggests vascular caliber measurements as a potential tool for BCR staging and activity.

#### Abstract

**Purpose:** Birdshot chorioretinopathy (BCR) is a potentially blinding ocular disorder involving the retinal vasculature and choroid without any systemic manifestations. The objective of the study was to describe vascular caliber changes in BCR and analyze the possibility of this optical biomarker for staging and monitoring disease activity in BCR.

Methods: This retrospective case-control study at a tertiary referral eye center in the UK included 33 eyes from 21 patients with BCR and equal number of eyes from control subjects. Diagnosis of BCR was confirmed on fundus fluorescein and indocyanine green angiography. Vascular calibers were measured using validated semi-automated software. Covariates adjusted propensity score was calculated. Results: BCR patients had smaller retinal venular calibers (CRVE) than controls (211.32 μm versus 227.93 μm, p = 0.008). After adjusting for variables, the difference between the two groups for CRVE remained statistically significant based on two different analysis methods. CRVE was lower at the six months follow up visit (206.25 μm versus 213.84 μm, p value=0.03) and arteriole to venule ratio (AVR) was larger (0.74 vs. 0.71, p=0.04). Arteriolar caliber (CRAE) remained the same.

Conclusion: This study provides novel insight into the pattern of vascular involvement in BCR. CRVE and AVR could potentially be used as non-invasive markers for disease prognosis and as a follow up parameter. More studies are needed to correlate this data with visual function and to validate the findings.

### Introduction:

Birdshot chorioretinopathy (BCR) is a well-known, yet poorly understood form of posterior uveitis, characterized by multiple distinctive hypo-pigmented choroidal lesions, and strongly associated with human leukocyte antigen (HLA)-A29.(Levinson et al. 2006) Early inflammatory signs of the disease may be detected on fundus fluorescein angiography (FFA) and/or indocyanine green angiography (ICGA) without clinical evidence of the disease.(Reddy et al. 2015, Shah et al. 2005) Early cases may be missed absence of characteristic fundus lesions proposed by the revised diagnostic criteria by Levinson in 2006.(Levinson et al. 2006)

Gass has reported diffuse narrowing of retinal vessels and less frequently vascular tortuosity, perivascular hemorrhages and optic disc swelling among patients with BCR.(Gass 1981) However, the vascular caliber changes in BCR and the pattern and extent of these vascular changes during the disease progression has not yet been characterized. Currently FFA, ICGA, electroretinogram (ERG) and visual fields are the investigative tools available for both diagnosis and monitoring of BCR. (Arya et al. 2015, Gordon et al. 2007, Tzekov & Madow 2015) However, while FFA and ICGA are invasive in nature, ERG is resource intensive and these tests hence have hence inherent limitations.

Recent advances in imaging including autofluorescence have provided greater insights into ocular inflammatory disorders, and may provide better insight into prognosis and potentially treatment response.(Rothova et al. 2004, Piffer et al. 2014) Previous studies have shown that retinal vascular caliber is altered in systemic diseases such as hypertension and diabetes, which may reflect early

microcirculatory alterations prior to the onset of clinically significant complications such as retinopathy, nephropathy, stroke and myocardial infarction. (Crosby-Nwaobi, Heng & Sivaprasad 2012, Ding et al. 2012, Grauslund et al. 2009, Islam et al. 2009, Klein et al. 2006, Sun et al. 2009) Retinal image analysis offers substantial promise as a novel non-invasive measurement of early changes in the microvasculature, not detectable on routine clinical examination, to identify individuals at risk of developing cardio-metabolic diseases. (Ding et al. 2012) Furthermore, studies have shown retinal vascular caliber changes in inflammatory conditions such as systemic vasculitis including Kawasaki disease and auto-immune disorders such as rheumatoid arthritis. (Liew et al. 2015, Van Doornum et al. 2011) However, there are no reported studies in the literature regarding retinal vascular caliber changes for ocular diseases such as BCR without any systemic involvement.

Our current study aims to characterize the retinal vascular caliber in patients with BCR in comparison to healthy controls. The objective of this pilot study was to understand the nature of vasculopathy in BCR and ascertain whether retinal vascular imaging could be utilised as a potential tool for diagnosis, staging and monitoring disease activity in BCR.

## Methodology:

Study population and design: This was a retrospective hospital-based case-control study of patients with BCR seen at uveitis clinic at a tertiary referral eye care centre in central London over a three year period from 2011-2013. Subjects with no known

ocular or systemic disease (controls) were recruited. Data for control groups were obtained from the same Caucasian population as in the retina vasculitis study published by Liew et al. (Liew et al. 2015) Approval for retrospective review of medical records and fundus image analysis was obtained from the hospital review board and adhered to the tenets set forth in the Declaration of Helsinki.

All cases with BCR who had no past medical history of diabetes or hypertension and were diagnosed by a senior uveitis consultant (CP) based on clinical examination and supported ancillary investigations such as FFA, ICGA and HLA-A29 were recruited for the study. Baseline demographic characteristics, systolic (SBP) and diastolic blood pressure (DBP), visual acuity and intraocular pressure (IOP) were recorded for all the study subjects. Details about the treatment (oral corticosteroids and/or immunosuppressive agents) was recorded in the datasheet. Mean arterial pressure (MAP) was computed using the formula: MAP = DBP + 1/3 (SBP-DBP) and mean ocular perfusion pressure (MOPP) was calculated using the formula: 2/3 (MAP-IOP).

Fundus images: Photographic images were obtained with a Topcon digital retinal camera (Topcon TRC 501X; Topcon Medical Systems Inc., Paramus). Best quality disc centred fundus images were retrieved from the imaging database for all the patients recruited under the study (**Figure 1**). The fundus images were anonymized and electronically transferred on an encrypted disc to the Center for Vision Research, Sydney, Australia, for retinal vascular caliber assessment by one trained grader. Fundus images with poor image quality were excluded from the study analysis, as variability in camera focus by the photographer can increase apparent vessel calibers.

Fundus Image Analysis: A grader (NJ) masked to participant identity and characteristics performed the retinal vessel measurements on right and left eyes of each subject, from each examination. Retinal vessel caliber was estimated using a validated and highly reproducible computer-assisted grading method, (Sherry et al. 2002) used in the previous clinic and population-based studies. (Liew et al. 2008. McGeechan et al. 2009, Wong et al. 2004) Briefly, this semi-automated imaging program (IVAN vessel measurement system, version 1.0, University of Wisconsin, Madison, USA) was used to measure the diameter of all retinal vessels in a zone 0.5 to 1.0 disc diameter away from the optic disc margin (Figure 2). Retinal vascular caliber was measured based on the revised Knudtson-Parr-Hubbard protocol.(Li et al. 2011, Tan et al. 2013)The central retinal arteriolar and venular equivalents were recorded, representing the average arteriolar and venular calibers of each eye. Geometric parameters of the retinal vasculature were measured and characterized from retinal photographs collected from this study population at baseline and at three to six months follow up post treatment. Average values for retinal arteriolar and venular caliber (termed the central retinal arteriolar equivalent (CRAE) and central retinal venular equivalent (CRVE), respectively) for each eye were calculated, and the arteriole-to-venule ratio (AVR) was defined as the ratio of mean arteriolar to venular calibers. Similar image analysis was done for the study subjects at follow up visits.

Statistical analysis: The comparison of age, IOP, MAP, MOPP between groups was performed using the independent sample t-test, while gender comparison was done using chi-square test. The measurements on vascular calibers CRAE, CRVE and AVR, also referred to as outcome variables, were obtained for all the subjects from

the two groups. For study subjects, in addition to the baseline data before treatment, single point follow-up (at six months) measurement while on treatment with oral corticosteroids with or without immunosuppressive was obtained. Vascular risk factors (diabetes, hypertension) that could be confounders to retinal vascular calibers were taken into consideration. The baseline comparison of crude measurements of vascular calibers was performed between groups using the generalized estimating equation (GEE) model. The paired t-test was used to compare the variables between right eyes for study (n=21) and control (n=21) groups to avoid sampling bias. Moreover, assuming that covariates age, gender, IOP. MOPP are associated with caliber measurements, relative effect estimates that quantify the impact of confounding on outcome due to each covariate were obtained. The adjustment was performed using linear regression (univariate regression) of outcome on covariates. The covariates with large confounding impact were considered in the propensity score (PS) based models to address the bias in baseline profiles of two groups. PS attempts to reduce the bias due to confounding variables such as gender, IOP and age. The score is estimated for each subject independently using logistic regression model with group status regressed on observed baseline characteristics. All analyses were performed using the 'nonrandom' library in R (version 3.0.0) programming language, and the statistical significance was evaluated at the 5% level.

### Results:

A total of 66 eyes from 21 controls (33 eyes) and 21 patients (33 eyes) with BCR were analyzed for the study. **Table 1** provides the descriptive statistics for baseline characteristics of subjects based on the various possible confounding factors. The

mean age of patients in study group was  $56.28 \pm 13.78$  years, while that of control group was  $45 \pm 17.83$  years (p=0.03). Gender and IOP showed insignificant differences between the two groups. MAP for study group was  $97.6 \pm 17.02$  (82.33-113.33) mm of Hg and MOPP was  $54.47 \pm 4.99$  (46.22 - 67.55) mm of Hg. The relative effects describing the extent to which these covariates confound the outcome variables (vascular calibers) are shown in the **Table 1**. It is evident that covariate *age* has the highest confounding effect on all the three vascular calibers. Also, IOP exerted a considerable effect on *CRAE* and *CRVE*. Gender showed relatively smaller confounding effect on these outcome variables. There was confounding effect of MOPP on any of the three vascular calibers. Prior to adjusting the biomarkers with the above confounding covariates, crude estimates for each vascular caliber were obtained for study and control groups and evaluated for statistical significance. **Table 2** shows significantly smaller mean *CRVE* in the study group as compared to control group (p=0.003).

To adjust for the effect of confounding covariates like age, gender and IOP on the outcome variables, PS analysis was performed. The score was determined for each subject from study and control groups referring to logistic regression. Stratification of propensity scores was performed into three mutually exclusive subsets using cut-offs 0.33 and 0.66. For age, the stratum-wise mean age of subjects for study and control groups has been illustrated in bar chart (**Figure 3**). It is evident that strata 2 and 3 were nearly balanced for age; however, an imbalance was observed in stratum 1 due to single subject of 48 years, and the mean age of 24.69 years for control group. On similar lines, the balance was achieved with another covariate IOP (Data not shown).

There was good intra-class correlation coefficient (ICC) between right and left eyes of study subjects (ICC for CRAE 0.71, 95% CI, 0.31-0.87, ICC for CRVE 0.83, 95% CI, 0.60-0.92). As there was good ICC between right and left eye in our study cohort, we used GEE model to analyze the outcome variables for only one eye (right eye) of each patient in study and control group to eliminate the sampling bias of two eyes per patient. **Table 3** represents the data for 21 control and 21 study eyes (right eye) and shows a statistically significant difference between CRVE in the two groups.

After stratification (using weighted regression), the difference in the PS based adjusted means of vascular calibers was again evaluated for statistical significance. The difference in the mean values, standard error of difference and the 95% CI for the difference were obtained for each outcome variable as shown in **Table 4.** It shows that the post-stratified differences of mean CRAE between two groups was statistically insignificant, while the mean CRVE indicated significant difference between groups with p-value 0.03 (p < 0.05) respectively. The third marker, AVR, differed insignificantly between two groups. Thus, only CRVE was significantly different in study group as compared to control group, both without (**Table 2**) and with adjustment (**Table 4**) of covariates through stratification.

Linear regression analysis found no significant effect of the MAP, MOPP and small number of patients with vascular risk factors (diabetes and hypertension) on the vascular calibers; hence, these factors were not taken into further statistical analysis.

Furthermore to determine the effect of treatment on study sample, the post-treatment measures on the vascular calibers were obtained through follow up. All the follow-up images were retrieved from the six month follow up visit and all the patients were on treatment with systemic corticosteroids ± immunosuppressive (varying dose) at time of follow up. The observations were available on 23 out of 33 eyes included in the study sample. The means before and after treatment were evaluated for statistical significance of difference using *paired t-test* with the results shown in **Table 5**. AVR values increased (0.74 vs 0.71 respectively, p=0.04) as a result of decrease in mean CRVE value to 206.25 ± 29.39 (p=0.03), while for *CRAE* the changes were statistically insignificant.

#### Discussion:

Digital retinal photography and new semi-automated image analysis tools have enabled more precise documentation of subtle and early retinal microvascular changes such as retinal arteriolar narrowing. (Liew et al. 2008) Retinal microvasculature is unique in that it reflects the systemic vasculature in health and disease elsewhere in the body and allows for non-invasive assessment of the systemic microcirculation and the study of its structural and pathologic changes. In the present study, we analyzed the vascular caliber changes in patients with localized ocular inflammatory disease with a prototype disease model of BCR without any systemic chronic vascular diseases such as hypertension, diabetes and other diseases. We found a narrower CRVE and a larger AVR in this particular subtype of retinal vascular inflammatory disease. CRVE continue to decline in patients with BCR despite being on treatment.

Retinal vascular caliber measurements may provide an additional tool in the follow up and management of patients with BCR, and clinic visits may entail a simple image capture of the retinal vasculature to calculate vessel calibers in order for the clinician to monitor progress objectively. However, this needs to be further validated in larger studies with longer follow up and correlated to other accepted monitoring tools including ERG, FFA, ICG and visual fields.

Previously, the main reason for treating patients with BCR was loss of central vision attributable to cystoid macula oedema. (Trinh et al. 2009) An important development in the management of BCR has been the recognition that early initiation of therapy before central vision deterioration is crucial, as peripheral retinal abnormalities may be well advanced by the time visual acuity suffers a decline. (Menezo & Taylor 2013) This change in treatment strategy is important because early and aggressive management may reverse these abnormalities before they become chronic and permanent. Current validated modalities for charting retinal function such as ERG and visual field testing reflects changes in retinal function during the intervening months or years since the last test but do not provide real-time measures of disease activity.(AndreaD. Birnbaum, Amani A. Fawzi, Alfred Rademaker 2015) Piffer et al have documented the application of wide field autofluorescence in patients with BCR. The authos have shown presence of chorioretinal lesion using autofluorescence in 80% of the subjects and have established direct correlation of lesion with the visual status. In addition, they have also presence of macular hypoautofluorescence lesion in patients with drop in vision (Piffer et al. 2014).

It is possible that retinal vascular changes might potentially serve as additional cost-

effective, useful non-invasive markers of early disease activity, which in our study manifests as decreased CRVE on diagnosis.

The progressively decreasing venular calibers at follow-up is in line with the existing knowledge that retinal function continues to decline, resulting in progressive peripheral retinal dysfunction. (Tomkins-Netzer, Taylor & Lightman 2014) According to immunogenetic studies, patients with BCR exhibit increased levels of IL-17 related cytokines and pathogenic T cells. ('Birdshot Chorioretinopathy' 2014, Kuiper et al. 2015) The narrowed retinal venular caliber in patients with BCR, hence can be explained by progressive vascular inflammation, affecting veins more than the arteries.(Talat, Lightman & Tomkins-netzer 2014) Interestingly AVR is larger for patients with BCR, which could be a reason why retinal ischemia and neovascularization is not a feature of BCR. (Talat, Lightman & Tomkins-netzer 2014) In contrast to BCR, in Behcet's disease there is inflammation of both arteries and veins with narrowing of arteries in late stages as a consequence of occlusive vasculitis, which results in peripheral retinal ischemia and neovascularisation. (Talat, Lightman & Tomkins-netzer 2014) The results from our current study suggest that there is predominant venular involvement in BCR and complements Gass observation about diffuse narrowing of retinal vessels in patients with BCR.9

The study was inherently limited by small sample size and due to its retrospective nature we could not re-photograph patients with fundus images of suboptimal quality resulting in an inability to grade 20% of images. Also, the control group for this study was chosen a priory, which was not age matched, further affecting the conclusions from this study. The findings from this study provides a pilot data about the

characteristic vascular caliber changes in BCR and it will be interesting to correlated these changes with HVF and ERG in the subsequent studies. Despite the limitations, the significantly larger AVR over time shows promise for future development of a monitoring system for BCR. Large multicenter prospective studies are needed to determine if retinal vascular caliber measurement can help in the management of patients with ocular inflammation and BCR.

In summary, venular calibers are affected in BCR and our results show significant remained throughout the course of BCR despite treatment. This result suggests vessel caliber can be a potentially useful tool for monitoring patients with BCR. Further studies are needed to validate the findings and link them to retinal function based on ERGs and visual fields.

## **Funding support:**

The project was not funded by any grant. RA was on NMRC overseas research training fellowship at Institute of Ophthalmology and Moorfields Eye Hospital, London. There are no competing interests for any of the authors in this study and there is no funding for this project.

### Financial disclosure:

None.

## Other acknowledgements:

This work was supported by the National Institute for Health Research (NIHR) Biomedical Research Centre based at Moorfields Eye Hospital NHS Foundation Trust and UCL Institute of Ophthalmology. The views expressed are those of the author(s) and not necessarily those of the NHS, the NIHR or the Department of Health.

### Authors' contribution:

RA had written the first draft of the manuscript and was involved in study design, data collection, analysis and intellectual inputs. NJ did the image segmentation using semi-automated software. LJL did critical data analysis and provided intellectual inputs. JL, AA did the editing and the finalizing of the manuscript. DS conceptualized the study design for semi-automated software analysis of the fundus images of patients with BCR. GL, PK, AA & CP provided critical inputs and mentored the author for this study. GL helped in image analysis. All authors reviewed the manuscript and provided their inputs.

### References

- AndreaD. Birnbaum, Amani A. Fawzi, Alfred Rademaker DAG (2015): Correlation Between Clinical Signs and Optical Coherence Tomography With Enhanced Depth Imaging Findings in Patients With Birdshot Chorioretinopathy. JAMA Ophthalmol **60611**: 929–935.
- Arya B, Westcott M, Robson AG, Holder GE & Pavesio C (2015): Pointwise linear regression analysis of serial Humphrey visual fields and a correlation with electroretinography in birdshot chorioretinopathy. Br J Ophthalmol **99**: 973–978.
- Birdshot Chorioretinopathy (2014):Curr Opin Ophthalmol. **25**:488–494.
- Crosby-Nwaobi R, Heng LZ & Sivaprasad S (2012): Retinal vascular calibre, geometry and progression of diabetic retinopathy in type 2 diabetes mellitus. Ophthalmologica **228**: 84–92.
- Ding J, Ikram MK, Cheung CY & Wong TY (2012): Retinal vascular calibre as a predictor of incidence and progression of diabetic retinopathy. Clin Exp Optom. 290–296.
- Gasch AT, Smith JA & Whitcup SM (1999): Birdshot retinochoroidopathy. Br J Ophthalmol **83**: 241–9.
- Gass JD (1981): Vitiliginous chorioretinitis. Arch Ophthalmol 99: 1778–1787.
- Gordon LK, Monnet D, Holland GN, Brézin AP, Yu F & Levinson RD (2007): Longitudinal Cohort Study of Patients with Birdshot Chorioretinopathy. IV. Visual Field Results at Baseline. Am J Ophthalmol **144**: 829-837.
- Grauslund J, Hodgson L, Kawasaki R, Green A, Sjølie AK & Wong TY (2009): Retinal vessel calibre and micro- and macrovascular complications in type 1 diabetes. Diabetologia **52**: 2213–2217.
- Islam FMA, Nguyen TT, Wang JJ, et al. (2009): Quantitative retinal vascular calibre changes in diabetes and retinopathy: the Singapore Malay eye study. Eye (Lond) **23**: 1719–1724.
- Klein R, Klein BEK, Moss SE, Wong TY & Sharrett AR (2006): Retinal Vascular Caliber in Persons with Type 2 Diabetes. The Wisconsin Epidemiological Study of Diabetic Retinopathy: XX. Ophthalmology **113**: 1488–1498.
- Kuiper J, Rothova A, Boer J De & Radstake T (2015): Progress in Retinal and Eye Research The immunopathogenesis of birdshot chorioretinopathy; a bird of many feathers. Prog Retin Eye Res **44**: 99–110.
- Levinson RD, Brezin A, Rothova A, Accorinti M & Holland GN (2006): Research criteria for the diagnosis of birdshot chorioretinopathy: Results of an international consensus conference. Am J Ophthalmol (Vol. 141). 185–187.

- Li L-J, Cheung CY-L, Liu Y, et al. (2011): Influence of blood pressure on retinal vascular caliber in young children. Ophthalmology **118**: 1459–65.
- Liew G, Tufail A, Cosatto VF, et al. (2015): Retinal vessel caliber changes in vasculitis. Retina **35**: 803–8.
- Liew G, Wang JJ, Mitchell P & Wong TY (2008): Retinal vascular imaging: a new tool in microvascular disease research. Circ Cardiovasc Imaging. 156–161.
- McGeechan K, Liew M.Med GBS, Macaskill P, et al. (2009): Meta-analysis: Retinal Vessel Caliber and Risk for Coronary Heart Disease. Ann Intern Med **151**: 404–413.
- Menezo V & Taylor SRJ (2013): Birdshot uveitis: Current and emerging treatment options. Clin Ophthalmol 8: 73–81.
- Oh KT, Christmas NJ & Folk JC (2002): Birdshot retinochoroiditis: Long term followup of a chronically progressive disease. Am J Ophthalmol **133**: 622–629.
- Piffer AL, Boissonnot M, Gobert F, et al. (2014). Relevance of wide-field autofluorescence imaging in Birdshot retinochoroidopathy: descriptive analysis of 76 eyes. Acta Ophthalmol **92**: 463-9.
- Reddy AK, Gonzalez MA, Henry CR, Yeh S, Sobrin L & Albini TA (2015): Diagnostic Sensitivity of Indocyanine Green Angiography for Birdshot Chorioretinopathy. JAMA Ophthalmol **133**: 8–11.
- Rothova A, Berendschot TTJM, Probst K, Van Kooij B & Baarsma GS (2004): Birdshot chorioretinopathy: Long-term manifestations and visual prognosis. Ophthalmology **111**: 954–959.
- Shah KH, Levinson RD, Yu F, et al. (2005): Birdshot chorioretinopathy. Surv Ophthalmol **50**: 519–541.
- Sherry LM, Wang JJ, Rochtchina E, Wong TY, Klein R, Hubbard LD & Mitchell P (2002): Reliability of computer-assisted retinal vessel measurement in a population. Clin Exp Ophthalmol (Vol. 30). 179–182.
- Sobrin L, Lam BL, Liu M, Feuer WJ & Davis JL (2005): Electroretinographic monitoring in birdshot chorioretinopathy. Am J Ophthalmol **140**: 52-64.
- Sun C, Wang JJ, Islam FM, Heckbert SR, Klein R, Siscovick DS, Klein BEK & Wong TY (2009): Hypertension genes and retinal vascular calibre: the Cardiovascular Health Study. J Hum Hypertens 23: 578–584.
- Talat L, Lightman S & Tomkins-netzer O (2014): Ischemic Retinal Vasculitis and Its Management. J Ophthalmol **2014**: 13.

- Tan PB, Hee OK, Cheung C, et al. (2013): Retinal vascular parameter variations in patients with human immunodeficiency virus. Invest Ophthalmol Vis Sci **54**: 7962–7.
- Tomkins-Netzer O, Taylor SRJ & Lightman S (2014): Long-term clinical and anatomic outcome of birdshot chorioretinopathy. JAMA Ophthalmol **132**: 57–62.
- Trinh L, Bodaghi B, Fardeau C, Monin C, Labetoulle M, Soubrane G & Lehoang P (2009): Clinical Features, Treatment Methods, and Evolution of Birdshot Chorioretinopathy in 5 Different Families. Am J Ophthalmol **147.**:
- Tzekov R & Madow B (2015): Visual Electrodiagnostic Testing in Birdshot Chorioretinopathy. J Ophthalmol **2015**: 9.
- Van Doornum S, Strickland G, Kawasaki R, Xie J, Wicks IP, Hodgson LAB & Wong TY (2011): Retinal vascular calibre is altered in patients with rheumatoid arthritis: a biomarker of disease activity and cardiovascular risk? Rheumatology (Oxford) **50**: 939–943.
- Wong TY, Knudtson MD, Klein R, Klein BEK, Meuer SM & Hubbard LD (2004): Computer-assisted measurement of retinal vessel diameters in the Beaver Dam Eye Study: Methodology, correlation between eyes, and effect of refractive errors. Ophthalmology **111**: 1183–1190.

### Legends:

**Figure 1:** Disc centered color fundus photograph of right eye of a patient with Birdshot retinochoroidopathy (BCR) at baseline (A) and at six months follow up (B).

**Figure 2:** Computer-assisted measurement of retinal vessel caliber from a digital retinal photograph with control panel showing image adjustment and vessel measurement tools. The magnified image inset shows numerous bars along each vessel segment between the middle and outer circle of the grading grid (red depicts arterioles and blue depicts venules). Each vessel caliber measurement is derived from an average of widths, measured by the series of bars.

**Figure 3:** The stratum-wise mean age of subjects for study and control groups has been depicted through bar charts. It is evident that strata 2 and 3 are nearly balanced for *age*; however, an imbalance was observed in stratum 1 due to single subject of 48 years, and the mean age of 24.69 years for control group.

Tables:-

Table 1: Baseline characteristics for study and control groups (based on number of patients)

Baseline Characteristics	Study group	Control group	P-value	Relative effect (%)		t (%)
	(n=21)	(n=21)		CRAE	CRVE	AVR
Age (years)[Mean ± SD]	56.28 ± 13.78	45 ± 17.83	0.03*	12.98	10.91	39.84
Female [%]	16 (76.19)	15 (71.42)	0.99 †	3.90	0.63	2.62
IOP [Mean ± SD]	15 ± 2	15 ± 1	0.75	8.27	4.65	1.86

\*t-test for independent samples between study and control groups; †: Chi-square test; S: Significant; NS: Not significant; CRAE: central retinal arteriolar equivalent, CRVE: central retinal venular equivalent, AVR: arteriole to venule ratio

Table 2: Retinal vascular calibers between study eyes and control eyes at baseline using Generalised Estimating Equation (GEE) model (based on number of eyes)

Vascular	Mean ± SD [95% CI]		
caliber	Study group (n=33 eyes)	Control group (n=33 eyes)	P-value*
CRAE	152.89 ± 23.63 [144.51-161.27]	158.25 ± 19.05 [151.49-165.00]	0.26
CRVE	211.32 ± 22.56 [203.32-219.32]	227.93 ± 26.68 [218.46-237.39]	0.003
AVR	0.72 ± 0.1 [0.68-0.76]	0.69 ± 0.06 [0.67-0.71]	0.22

\*t-test for independent samples between study and control groups; CRAE: central retinal arteriolar equivalent, CRVE: central retinal venular equivalent, AVR: arteriole to venular ratio

Table 3: Retinal vascular calibers between one eye (right eye) per study and control group at baseline (based on number of subjects and one eye per subject)

Vascular	Mean ± SD [95% CI]			
caliber	Study group (n=21 subjects)	Control group (n=21 subjects)	P-value*	
CRAE	151.874 ± 24.02 [140.80-162.67]	157.75 ± 17.22 [149.91-165.59]	0.36	
CRVE	211.41 ± 23.51 [200.71-222.12]	227.61± 26.60 [215.50-239.72]	0.04	
AVR	0.72 ± 0.1 [0.67-0.76]	0.69 ± 0.07 [0.67-0.71]	0.42	

<sup>\*</sup>t-test for independent samples between study and control groups;

Table 4: Difference in the mean values of vascular calibers between study (n=33 eyes) and control groups (n=33 eyes) after stratification based on propensity scores

Vascular caliber	Stratification*				
	Regression based estimates†				
	Difference	SE(Difference) [95%CI]	P-value		
CRAE	-6.05	5.89 [-17.61, 5.51]	0.31		
CRVE	-14.8	6.77 [-28.07, -1.53]	0.03		
AVR	0.016	0.02 [-0.029, 0.06]	0.47		

<sup>\*</sup>Based on propensity score considering age, gender and IOP as covariates †Weighted sum of difference of outcome regressed on covariate age across strata

Table 5: Descriptive statistics for each biomarker before and after treatment (based on number of eyes; n=23 eyes)

	Mean ± SD		
Vascular caliber	Before treatment	After treatment	P-value†
CRAE	150.92 ± 25.29	153.38 ± 26.56	0.69
CRVE	213.84 ± 24.63	206.25 ± 29.39	0.03
AVR	0.71 ± 0.1	$0.74 \pm 0.09$	0.04

†Obtained using paired t test



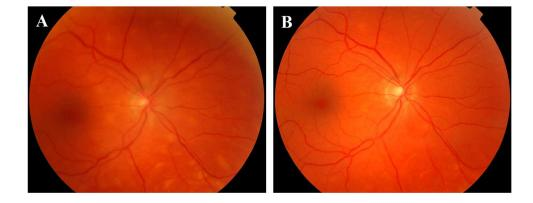

Disc centered color fundus photograph of right eye of a patient with Birdshot retinochoroidopathy (BCR) at baseline (A) and at six months follow up (B).  $142 \times 58 \text{mm} \ (300 \times 300 \ \text{DPI})$ 

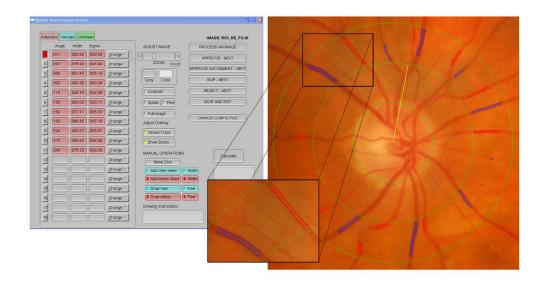

Computer-assisted measurement of retinal vessel caliber from a digital retinal photograph with control panel showing image adjustment and vessel measurement tools. The magnified image inset shows numerous bars along each vessel segment between the middle and outer circle of the grading grid (red depicts arterioles and blue depicts venules). Each vessel caliber measurement is derived from an average of widths, measured by the series of bars.

160x83mm (250 x 250 DPI)

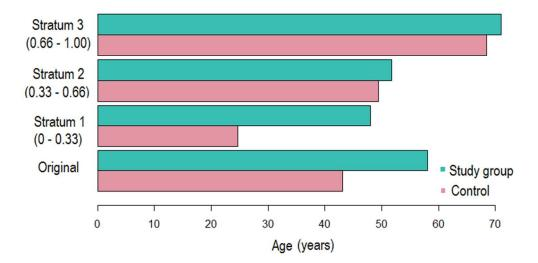

The stratum-wise mean age of subjects for study and control groups has been depicted through bar charts. It is evident that strata 2 and 3 are nearly balanced for age; however, an imbalance was observed in stratum 1 due to single subject of 48 years, and the mean age of 24.69 years for control group.