CASE REPORT

Testicular ischemia in deficiency of adenosine deaminase 2 (DADA2)

Katherine Clarke^{1*}, Cathy Campbell¹, Ebun Omoyinmi², Ying Hong², Muthana Al Obaidi¹, Neil Sebire³ and Paul A. Brogan^{1,3}

Abstract

Background: Deficiency of adenosine deaminase 2 (DADA2) is a rare autosomal recessive autoinflammatory condition. Recognised features include vasculitis predominantly affecting medium sized vessels, livedoid skin rash, central and peripheral nervous system involvement, variable degrees of immunodeficiency, and marrow failure, amongst other clinical presentations. We present the case of a six year old male with DADA2 who presented with acute testicular ischaemia secondary to vasculitis, the first such description in DADA2.

Case presentation: A six year old male presented acute right-sided testicular pain. His history included transient infantile neutropenia, resolved hepatosplenomegaly, and longstanding livedo racemosa, leading to screening and confirmation of DADA2 caused by homozygous c.139G > C (p.G47R) mutation of ADA2. As his only clinical feature was that of mild livedo racemosa with normal laboratory parameters at diagnosis, he was being actively monitored prior to starting any treatment. At a routine clinic follow-up a 24 h history of testicular pain was noted on systems review. He was afebrile, and his only physical signs were that of moderate livedo racemosa, and tenderness of the right testicle. Laboratory parameters revealed C-reactive protein (CRP) 8 mg/L (reference range [RR] < 20 mg/L); erythrocyte sedimentation rate (ESR) 28 mm/hr. (RR < 10); and serum amyloid A (SAA)5 mg/L (RR < 10). Ultrasoundscan of the scrotum revealed significantly reduced perfusion of the right testes, without torsion. Surgical scrotal exploration confirmed testicular ischaemia without torsion. Histology demonstrated ischaemic seminiferous tubules with intervening haemorrhage and acute inflammatory cells, consistent with vasculitis of the testis as the cause. He was treated with high dose intravenous methyl-prednisolone followed by a weaning course of oral prednisolone, and subcutaneous adalimumab (anti-tumour necrosis factor alpha, anti-TNFa). Repeat ultrasound-scan 3 weeks later revealed good testicular perfusion, with a small area of focal infarction. At last follow-up (11 months post-event) he remained asymptomatic, on treatment with adalimumab.

Conclusion: The phenotype of DADA2 continues to expand, and we add testicular infarction to the features of DADA2. CRP and SAA cannot be relied on as reliable biomarkers to predict tissue ischaemia and hence who to target for anti-TNFa therapy in DADA2, since these remained steadfastly normal before, during, and after testicular infarction in this case.

Keywords: Deficiency of adenosine deaminase 2, DADA2, Testicular infarction, Vasculitis, Anti-tumour necrosis factor alpha, Aspirin, Biomarker, Child

* Correspondence: katherine.clarke2@nhs.net

¹Department of Paediatric Rheumatology, Great Ormond Street Hospital NHS Foundation Trust, London, UK

Full list of author information is available at the end of the article

© The Author(s), 2019 Open Access This article is distributed under the terms of the Creative Commons Attribution 4.0 International License (http://creativecommons.org/licenses/by/4.0/), which permits unrestricted use, distribution, and reproduction in any medium, provided you give appropriate credit to the original author(s) and the source, provide a link to the Creative Commons license, and indicate if changes were made. The Creative Commons Public Domain Dedication waiver (http://creativecommons.org/publicdomain/zero/1.0/) applies to the data made available in this article, unless otherwise stated.







Open Access

Background

Deficiency of adenosine deaminase 2 (DADA2) is a recently described recessive genetic autoinflammatory disease [1, 2], with variable clinical penetration and severity, even in families with individuals sharing the same mutation [3]. Commonly encountered clinical features include systemic inflammation, recurrent fevers, various vasculitic features resembling polyarteritis nodosa (PAN) including livedo racemosa, vasculitic ulcers, and various other cutaneous vasculitic phenomena; and systemic vasculitis affecting virtually any organ in the body but particularly the neurological system with propensity to strokes (both lacunar and haemorrhagic) [1, 2, 4, 5], and also the peripheral nervous system [3]. DADA2 is also associated with varying degrees of immunodeficiency (immunoglobulin deficiency) [3], marrow failure, ranging from single cell lines affected (pure red cell aplasia mimicking Diamond-Blackfan anaemia; or neutropenia), through to complete marrow failure [4, 6]. Lymphoproliferation mimicking Castleman's disease has also been described [7]. Whilst designated an autoinflammatory disease, autoimmunity has also been described in DADA2 [8]. Asymptomatic (sometimes referred to as "pre-symptomatic") adults with DADA2 detected on genetic screening of index cases are also recognised, further emphasising the lack of genotype/ phenotype correlation [3].

Bi-allelic loss-of-function mutation in ADA2 located on chromosome 22q11.1 results in loss of enzyme activity of adenosine deaminase 2 (ADA2) [1, 2], a dimeric 57 kDa extracellular isoform of adenosine deaminase 1 (ADA1: deficiency of which causes severe combined immunodeficiency) [1, 9, 10]. Despite its name, the adenosine deaminase enzyme activity of ADA2 is 100-fold lower than ADA1, although this rises at higher temperatures and acid pH [9]. Whilst the function of ADA2 is still poorly understood, this is an area of intense ongoing research. The current consensus view is that although the receptor for ADA2 has not yet been identified [11], the main role of ADA2 is probably that of a growth factor influencing the haematopoietic system, a function which is possibly independent of its adenosine deaminase enzymatic activity [1, 9]. Patients with DADA2 demonstrate skewing towards pro-inflammatory M1 macrophage populations, with relative paucity of antiinflammatory M2 macrophages [1]. These M1 macrophages produce several pro-inflammatory cytokines, and interact with endothelium to initiate vasculitis [1, 10].

There has never been a randomised, controlled therapeutic clinical trial for the treatment of DADA2. Despite that, there is a very strong prevalent clinical experience suggesting therapeutic benefit for TNF blockade (anti-TNF; often combined with corticosteroids at therapy initiation), with no reports of cardiovascular events occurring in patients treated with adequate doses of anti-TNF [2–4, 12]. Although almost certainly a poly-cytokine disease, the same is not true of IL-6 blockade, since patients have been described with vasculitic events (including stroke) whilst on tocilizumab [3]. Likewise, interleukin-1 blockade anecdotally is not effective for inflammatory sequelae of DADA2, although canakinumab might be effective for AA amyloidosis secondary to DADA2 [13]. Allogeneic haematopoietic stem cell transplantation (HSCT) can be effective for selected patients with marrow failure and/ or severe immunodeficiency; vasculitic and other autoinflammatory features also respond completely to HSCT [14].

We present the first description of vasculitic testicular infarction in a child with DADA2, thus expanding the phenotype even further, and highlight controversies and current unmet needs for this newly described genetic autoinflammatory disease.

Case presentation

A six year old Indian male born to non-consanguineous parents presented for routine outpatient review for monitoring of deficiency of adenosine deaminase 2 (DADA2) . On systems review, he had a 24-h history of nausea and vomiting, followed by acute, moderate right-sided testicular pain, without fever.

His past medical history included an isolated episode of transient neutropenia as an infant, in association with hepatosplenomegaly which was considered at the time to be due to intercurrent viral infection. These features resolved completely, but at the age of 5 years he was referred to our centre with lower limb rash considered to be cutaneous PAN. Examination revealed typical livedo racemosa mainly involving the lower limbs, with no other abnormalities detected on full examination of all systems. Consequently, genetic screening of ADA2 and assessment of serum ADA2 enzyme activity was undertaken. These revealed homozygous c.139G > C mutation (p.G47R) of ADA2, and absent (i.e. undetectable) serum ADA2 enzyme activity, detected as part of routine care, as previously described by our group [3], confirming the diagnosis of DADA2. His parents were heterozygous for the same mutation; a 3 year old female sibling was biallelic wild type for ADA2; and there was no family history of vasculitis, autoimmunity or immunodeficiency. Investigations performed prior to the acute presentation as part of general workup for DADA2 revealed: normal complete blood count (including normal differential white cell counts); normal renal and liver function; serum amyloid A (SAA) 8.2 mg/L (reference range [RR] <10 mg/L); C-reactive protein (CRP) < 5 mg/L (RR < 20 mg/L); erythrocyte sedimentation rate (ESR) < 10 mm/ hour (RR < 10 mm/hour); normal coagulation screen; negative viral hepatitis screen; normal immunoglobulin G, A, and M levels; negative screening for coeliac disease; negative autoantibody screening (Anti-nuclear antibodies (ANA) double-stranded deoxyribonucleic acid (DNA), ANCA (Anti-neutrophil cytoplasmic antibodies) rheumatoid factor, and thyroid peroxidase antibodies); and normal brain and brainstem magnetic resonance imaging, and magnetic resonance angiography. Since his only clinical feature was mild cutaneous involvement, and he was otherwise completely asymptomatic and with completely normal laboratory and imaging workup, he was kept under close surveillance without treatment, since it is known that DADA2 can vary considerably in clinical severity, with adult asymptomatic cases described previously [3].

At the acute presentation, he was afebrile and haemodynamically stable. Systemic examination including full neurological examination was normal except for livedo racemosa on his lower limbs (Fig. 1). He was also noted to have a mildly swollen and tender right testicle, but without typical clinical features of torsion. Repeat laboratory workup revealed a normal full blood count (haemoglobin 125 g/L; total white cell count 6.56 $X10^9/L$ [RR 5-15]; platelets 306 X10⁹/L [RR150-450]); normal liver, renal and coagulation profile. ESR was mildly elevated at 28 mm/hr. [RR < 10]; CRP of 17 mg/L [RR < 20]; and SAA 5 mg/L (RR < 10). Screening for antiphospholipid syndrome was negative for lupus anticoagulant (normal direct Russell Viper venom test; and negative anticardiolipin IgG autoantibodies). Ultrasound-scan (USS) of the testes showed significantly reduced perfusion of the right testes compared to the left (Fig. 2), with no suspicion of torsion. He underwent an urgent surgical exploration and testicular biopsy. There was no evidence of testicular torsion found intraoperatively. Histology showed ischaemic seminiferous tubules with intervening haemorrhage and acute inflammatory cells which was consistent with an underlying vasculitic process, although no vessels were visible in the specimen Page 3 of 7

to confirm that definitively (Fig. 3). Post-operatively, he was pulsed with intravenous methyl-prednisolone (30 mg per kilogram for 3 consecutive days); followed by 2 mg per kilogram of daily oral prednisolone tapering off over 6 weeks; adalimumab 20 mg subcutaneously every 2 weeks (dose-banded, based on weight of 27.4Kg); and anti-aggregant dose of aspirin, 75 mg daily. He recovered well from the surgery and was discharged on postoperative day 3. Repeat USS at three weeks showed good perfusion of the testicular parenchyma on the right, with a small area of focal infarction. At last follow-up (11 months after the acute presentation) he remains well on 40 mg of adalimumab every 2 weeks (weight now 32 kg), and daily aspirin. Apart from the mild elevation of ESR detected on the day of presentation with testicular ischaemia, all blood tests including CRP and SAA have remained steadfastly within the reference range before, during, and after testicular infarction (Fig. 4).

Discussion and conclusions

We present the first description of vasculitic testicular infarction in a child with DADA2, thus expanding the phenotype even further. Our case highlights a number of important ongoing controversies and challenges regarding the management of DADA2, namely: lack of any biomarker to monitor patients for risk of vasculitic events, and hence when to initiate (arguably, lifelong) treatment with anti-TNF; controversies around the use of aspirin in DADA2; and lack of routine availability and reimbursement for anti-TNF treatment in patients with DADA2 in some countries.

DADA2 is heterogeneous in its severity with distinct lack of genotype/ phenotype correlation, and reports of adult patients with typical mutations and absence of ADA2 enzyme activity without any symptoms or signs. It has hitherto been assumed that presence of systemic inflammation would be an obvious indicator of need for

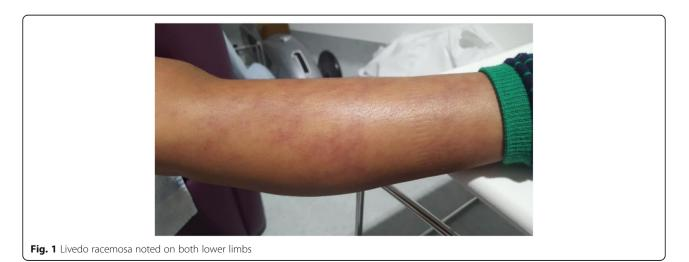

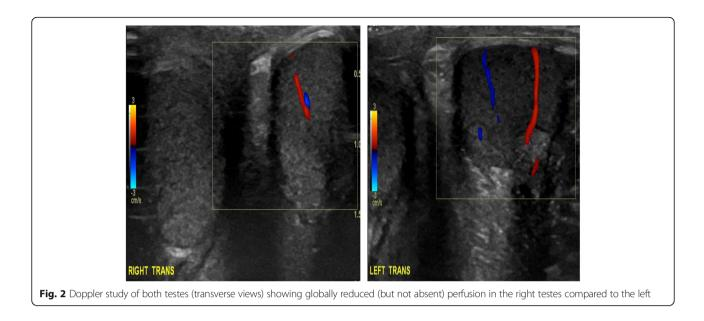

treatment, and also other haematological and immunological manifestations such as marrow failure or immunodeficiency. This case illustrates that patients with absolutely normal laboratory parameters may also be at risk of developing acute ischaemic events, with apparently no obvious clinical triggers. Thus the negative predictive value for ischaemic events of CRP or SAA would be suggested to be low based on this case, since these were steadfastly within the normal reference range before, during, and after acute testicular infarction. We observed a transient rise of ESR on the day of tissue infarction, perhaps secondary to tissue injury. This indicates that conventional acute phase reactants are not necessarily predictive of disease activity and hence risk of severe events such as tissue infarction. In the future, this might be offered by peripheral blood cytokine analyses, peripheral blood cell transcription signals such as type I interferon regulated gene expression [15], recently suggested as a biomarker of disease activity in DADA2 [16], novel proteomics, or even some as yet undescribed biomarker derived from experience in other vasculitides such as circulating endothelial cells or endothelial microparticles [17–19].

Lack of a robust prognostic or disease activity biomarker predictive of adverse clinical outcomes makes therapeutic decisions for DADA2 difficult. One approach is to offer treatment with anti-TNF to all patients DADA2 upon diagnosis, even without any evidence of

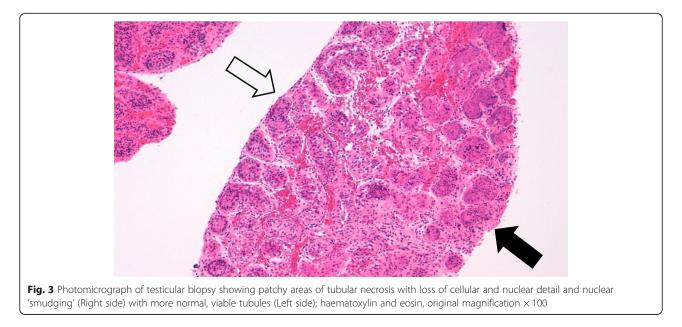

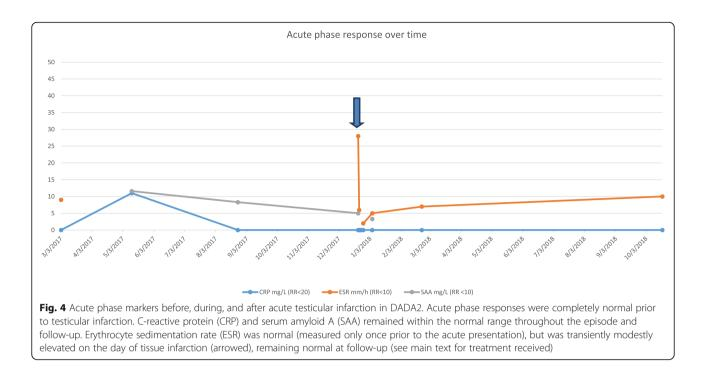

severe systemic vasculitis or autoinflammation. Arguably, in this case, this approach might have prevented testicular infarction. The downside is that this would result in initiation of expensive and lifelong immunosuppressive treatment for some patients who may never experience a clinical event, or who's clinical event may be decades henceforth.

There has never been a randomised control therapeutic trial for DADA2, perhaps unsurprising since the disease was only first described in March 2014 [1, 2], and only approximately 200 cases are known about worldwide according to a recent patient registry curated by the DADA2 Foundation (http://www.dada2.org). Emphasising the rarity of the condition, and therefore the difficulties that would be encountered when considering performing a randomised controlled trial of frequentist statistical design. Consequently, anti-TNF is not routinely available for patients with DADA2 in the UK, even for those with severe symptoms.

Thus, countries which currently do not have policies for the routine prescribing and reimbursement of anti-TNF for patients with DADA2 need to consider an increasingly compelling "real-world" evidence in relation to the therapeutic benefit of anti-TNF in DADA2 particularly in relation to the prevention of stroke events. Recently, Ombrello et al. described outcomes in relation to anti-TNF treatment in their cohort of DADA2 patients at the National Institute of Health [12]. Pre-anti-TNF initiation, 55 strokes were observed in 15 patients over 2077 patient months. This fell to 0 stroke events over 733 patient months post anti-TNF initiation, a highly statistically significant finding clearly illustrating the benefit of anti-TNF for the prevention of strokes in DADA2 in a real-world setting. No hard data favour the use of one anti-TNF agent over another [3], although some physicians advocate the use of monoclonal antibodies against TNF rather than etanercept or etanerceptbiosimilars, possibly based on suboptimal outcomes using etanercept in clinical trials for other vasculitides [20].

Two other important therapeutic points require some commentary. Our patient received corticosteroids and antiplatelet doses of aspirin. The rationale for corticosteroids to treat acute ischaemic events in DADA2 is to switch off vasculitis as quickly as possible, since the pathology is that of vascular occlusion secondary to vasculitis, often with platelet and endothelial activation in the context of systemic vasculitic inflammation, as previously described for other vasculitides [21-24]. Luminal arterial occlusion leading to reduced organ perfusion (Fig. 2), occurs from thrombotic occlusion, with or without a background of chronic luminal narrowing from vascular remodelling from chronic vasculitis, as seen in PAN [25]. Whilst the use of corticosteroids in DADA2 is based on experience gleaned from the treatment of other vasculitides [26–29], the additional therapeutic benefit of this approach versus anti-TNF alone is uncertain. Regarding aspirin, the rationale for this is again target the aforementioned platelet activation, with contribution to thrombus formation and luminal occlusion, as is the case for other vasculitides such as Kawasaki disease [30]. The particular concern of this approach, however, is that patients with DADA2 may present with haemorrhagic

stroke (with or without thrombocytopenia) and thus aspirin would be contraindicated in that situation; or in the case of lacunar stroke, that the use of aspirin might result in haemorrhagic extension and clinical deterioration. In this case, with clear demonstration of acute testicular ischaemia and reduced perfusion, judicious use of anti aggregant dose of aspirin with careful monitoring for haemorrhagic extension seemed logical and safe, as borne out by the favourable clinical outcome.

Our case highlights the ever-expanding phenotype of DADA2, and highlights current therapeutic challenges. Improvements in our understanding of the pathogenesis will ultimately lead to better biomarkers, better treatments, and ultimately even cure using gene therapy based on the favourable clinical outcomes of patients undergoing allogeneic HSCT thus far.

Conclusion

This is the first reported case of testicular ischaemia in the context of ADA-2 deficiency.

Abbreviations

ADA2: Adenosine deaminase 2; ANA: Antinuclear antibody; ANCA: Antineutrophil cytoplasmic antibody; Anti-TNF: Anti-tumour necrosis factor alpha; DADA2: Deficiency of adenosine deaminase 2; ESR: Erythrocyte sedimentation rate; HSCT: Haematopoietic stem cell transplantation; IgG: Immunoglobulin G; IL 6: Interleukin 6; SAA: Serum amyloid A

Acknowledgements

Nil.

Authors' contributions

KC was involved in the clinical care of the case, collected the primary data, and wrote the first draft of the manuscript. CC collected the primary data, and contributed to the drafting of the manuscript. EO undertook the non-routine genetic studies leading to the diagnosis of DADA2 in this case, and contributed to drafting of the manuscript. YH performed the non-routine adenosine deaminase 2 enzyme activity assay, and contributed to drafting of the manuscript. MAO helped with primary data collection, was involved in the clinical care of the case, and contributed to drafting the manuscript. NS performed the histological studies and contributed to the first and all subsequent drafts of the manuscript, including approval of the final draft ready for submission.

Authors' information

Nil.

Funding

This work was supported in part by a grant from Rosetrees. PAB also acknowledges support from Great Ormond Street Hospital Children's Charity. All research at Great Ormond Street Hospital NHS Foundation Trust and UCL Great Ormond Street Institute of Child Health is made possible by the NIHR Great Ormond Street Hospital Biomedical Research Centre. The views expressed are those of the author(s) and not necessarily those of the NHS, the NIHR or the Department of Health.

Availability of data and materials

This report contains anonymised data and material gleaned from routine clinical care and also ethically approved, research. No further sharing of clinical data is permitted since this would compromise patient privacy and anonymity.

Ethics approval and consent to participate

All non-routine studies (genetic screening for DADA2; and ADA2 enzyme activity) were performed with full written consent from parents, and child assent, including consent to publish this case, with full institutional ethics committee approval (Ethics number: 08H071382; R&D number 12RU11).

Consent for publication

Written consent for publication obtained from parents.

Competing interests

PAB acknowledges financial support for unrelated projects from: Novartis, SOBI, Roche, and Novimmune.

Author details

¹Department of Paediatric Rheumatology, Great Ormond Street Hospital NHS Foundation Trust, London, UK. ²Infection Inflammation and Rheumatology Section, University College London Great Ormond Street Institute of Child Health, London, UK. ³Department of Histopathology, Great Ormond Street Hospital NHS Foundation Trust, London, UK.

Received: 8 January 2019 Accepted: 28 May 2019 Published online: 10 July 2019

References

- Zhou Q, Yang D, Ombrello AK, Zavialov AV, Toro C, Zavialov AV, et al. Earlyonset stroke and vasculopathy associated with mutations in ADA2. N Engl J Med. 2014;370(10):911–20.
- Navon Elkan P, Pierce SB, Segel R, Walsh T, Barash J, Padeh S, et al. Mutant adenosine deaminase 2 in a polyarteritis nodosa vasculopathy. N Engl J Med. 2014;370(10):921–31.
- Nanthapisal S, Murphy C, Omoyinmi E, Hong Y, Standing A, Berg S, et al. Deficiency of adenosine deaminase type 2 (DADA2): a description of phenotype and genotype in 15 cases. Arthritis Rheumatol. 2016.
- Caorsi R, Penco F, Schena F, Gattorno M. Monogenic polyarteritis: the lesson of ADA2 deficiency. Pediatr Rheumatol Online J. 2016;14(1):51.
- Westendorp WF, Nederkoorn PJ, Aksentijevich I, Hak AE, Lichtenbelt KD, Braun KP. Unexplained early-onset lacunar stroke and inflammatory skin lesions: consider ADA2 deficiency. Neurology. 2015;84(20):2092–3.
- Ben-Ami T, Revel-Vilk S, Brooks R, Shaag A, Hershfield MS, Kelly SJ, et al. Extending the clinical phenotype of adenosine Deaminase 2 deficiency. J Pediatr. 2016;177:316–20.
- Van Eyck L, Liston A, Wouters C. Mutant ADA2 in vasculopathies. N Engl J Med. 2014;371(5):480.
- Skrabl-Baumgartner A, Plecko B, Schmidt WM, Konig N, Hershfield M, Gruber-Sedlmayr U, et al. Autoimmune phenotype with type I interferon signature in two brothers with ADA2 deficiency carrying a novel CECR1 mutation. Pediatr Rheumatol Online J. 2017;15(1):67.
- Zavialov AV, Engstrom A. Human ADA2 belongs to a new family of growth factors with adenosine deaminase activity. The Biochemical journal. 2005; 391(Pt 1:51–7.
- Moens L, Hershfield M, Arts K, Aksentijevich I, Meyts I. Human adenosine deaminase 2 deficiency: a multi-faceted inborn error of immunity. Immunol Rev. 2019;287(1):62–72.
- Kaljas Y, Liu C, Skaldin M, Wu C, Zhou Q, Lu Y, et al. Human adenosine deaminases ADA1 and ADA2 bind to different subsets of immune cells. Cellular and molecular life sciences : CMLS. 2017;74(3):555–70.
- Ombrello AK, Qin J, Hoffmann PM, Kumar P, Stone D, Jones A, et al. Treatment strategies for deficiency of adenosine Deaminase 2. N Engl J Med. 2019;380(16):1582–4.
- Kisla Ekinci RM, Balci S, Bisgin A, Hershfield M, Atmis B, Dogruel D, et al. Renal amyloidosis in deficiency of adenosine Deaminase 2: successful experience with Canakinumab. Pediatrics. 2018;142(5).
- Hashem H, Kumar AR, Muller I, Babor F, Bredius R, Dalal J, et al. Hematopoietic stem cell transplantation rescues the hematological, immunological, and vascular phenotype in DADA2. Blood. 2017;130(24): 2682–8.
- Belot A, Wassmer E, Twilt M, Lega JC, Zeef LA, Oojageer A, et al. Mutations in CECR1 associated with a neutrophil signature in peripheral blood. Pediatr Rheumatol Online J. 2014;12:44.

- Insalaco A, Moneta GM, Pardeo M, Caiello I, Messia V, Bracaglia C, et al. Variable clinical phenotypes and relation of interferon signature with disease activity in ADA2 deficiency. J Rheumatol. 2019;46(5):523–6.
- Clarke LA, Hong Y, Eleftheriou D, Shah V, Arrigoni F, Klein NJ, et al. Endothelial injury and repair in systemic vasculitis of the young. Arthritis Rheum. 2010;62(6):1770–80.
- Eleftheriou D, Ganesan V, Hong Y, Klein NJ, Brogan PA. Endothelial injury in childhood stroke with cerebral arteriopathy: a cross-sectional study. Neurology. 2012;79(21):2089–96.
- Eleftheriou D, Ganesan V, Hong Y, Klein NJ, Brogan PA. Endothelial repair in childhood arterial Ischaemic stroke with cerebral Arteriopathy. Cerebrovasc Dis Extra. 2015;5(2):68–74.
- 20. Wegener's GETW. Etanercept plus standard therapy for Wegener's granulomatosis. N Engl J Med. 2005;352(4):351.
- Hong Y, Eleftheriou D, Hussain AA, Price-Kuehne FE, Savage CO, Jayne D, et al. Anti-neutrophil cytoplasmic antibodies stimulate release of neutrophil microparticles. J Am Soc Nephrol. 2012;23(1):49–62.
- 22. Brogan PA, Dillon MJ. Endothelial microparticles and the diagnosis of the vasculitides. Intern Med. 2004;43(12):1115–9.
- Brogan PA, Shah V, Brachet C, Harnden A, Mant D, Klein N, et al. Endothelial and platelet microparticles in vasculitis of the young. Arthritis Rheum. 2004; 50(3):927–36.
- Woywodt A, Streiber F, de GK, Regelsberger H, Haller H, Haubitz M. Circulating endothelial cells as markers for ANCA-associated small-vessel vasculitis. Lancet. 2003;361(9353):206–10.
- Dillon MJ, Eleftheriou D, Brogan PA. Medium-size-vessel vasculitis. Pediatr Nephrol. 2009.
- Yates M, Watts RA, Bajema IM, Cid MC, Crestani B, Hauser T, et al. EULAR/ ERA-EDTA recommendations for the management of ANCA-associated vasculitis. Ann Rheum Dis. 2016.
- Eleftheriou D, Dillon MJ, Tullus K, Marks SD, Pilkington CA, Roebuck DJ, et al. Systemic polyarteritis nodosa in the young: a single-center experience over thirty-two years. Arthritis Rheum. 2013;65(9):2476–85.
- Eleftheriou D, Levin M, Shingadia D, Tulloh R, Klein NJ, Brogan PA. Management of Kawasaki disease. Arch Dis Child. 2014;99(1):74–83.
- Eleftheriou D, Varnier G, Dolezalova P, McMahon AM, Al-Obaidi M, Brogan PA. Takayasu arteritis in childhood: retrospective experience from a tertiary referral Centre in the UK. Arthritis research & therapy. 2015;17(1):545.
- McCrindle BW, Rowley AH, Newburger JW, Burns JC, Bolger AF, Gewitz M, et al. Diagnosis, treatment, and long-term Management of Kawasaki Disease: a scientific statement for health professionals from the American Heart Association. Circulation. 2017;135(17):e927–e99.

Publisher's Note

Springer Nature remains neutral with regard to jurisdictional claims in published maps and institutional affiliations.

Ready to submit your research? Choose BMC and benefit from:

- fast, convenient online submission
- thorough peer review by experienced researchers in your field
- rapid publication on acceptance
- support for research data, including large and complex data types
- gold Open Access which fosters wider collaboration and increased citations
- maximum visibility for your research: over 100M website views per year

At BMC, research is always in progress.

Learn more biomedcentral.com/submissions

