Title:	Long Term Outcomes of Trabeculectomy Augmented with Mitomycin-C Undertaken within the First Two Years of Life	
Running Head:	MMC Trabeculectomy within the First Two Years of Life	
Authors:	Hari Jayaram PhD FRCSEd ^{1,2,3} , Richard Scawn FRCOphth ¹ , Francisco Pooley MD ^{1,4} , Mark Chiang MB BS FRANZCO ^{1,2,5} , Catey Bunce BSc (Hons), MSc, DSc ^{2,6} , Nicholas G Strouthidis PhD FRCOphth ^{1,2,7,8} , Peng Tee Khaw PhD FRCOphth ^{1,2} , Maria Papadopoulos MB BS FRANZCO FRCOphth ^{1,2}	
Institutions:	 ¹Glaucoma Service, Moorfields Eye Hospital, London, United Kingdom ²NIHR Biomedical Research Centre for Ophthalmology, UCL Institute of Ophthalmology & Moorfields Eye Hospital, London, United Kingdom ³Casey Eye Institute, Portland, OR, USA ⁴Glaucoma Department, Fundación Oftalmológica Los Andes, Santiago, Chile ⁵Queensland Eye Institute & City Eye Centre, Brisbane, Australia ⁶London School of Hygiene & Tropical Medicine ⁷Singapore Eye Research Institute, Singapore ⁸Discipline of Clinical Ophthalmology and Eye Health, University of Sydney, Australia 	

Address for Reprints:

Miss Maria Papadopoulos Consultant Ophthalmic Surgeon Glaucoma Service Moorfields Eye Hospital 162 City Road London EC1V 2PD United Kingdom. Phone: +44 (20) 7566 2989 Fax: +44 (20) 7566 2334 Email: maria.papadopoulos@moorfields.nhs.uk

Conflict of Interest

No conflicting relationship exists for any author and all have no proprietary or commercial interest in any materials discussed.

Financial Disclosure(s)

HJ, CB, NGS, PTK and MP acknowledge a proportion of their financial support from the UK Department of Health through the award made by the National Institute for Health Research to Moorfields Eye Hospital NHS Foundation Trust and UCL Institute of Ophthalmology for a Biomedical Research Centre for Ophthalmology. Our work with Childhood Glaucoma is also supported in part by the Moorfields Special Trustees, Moorfields Eye Charity, Lady Helen Hamlyn, Michael and Ilsa Katz, Ron and Liora Moskovitz. HJ is currently supported by a fellowship awarded by the Fulbright Commission in association with Fight for Sight. The views expressed in this publication are those of the authors and not necessarily those of the UK Department of Health.

Précis

Contemporary pediatric trabeculectomy technique with mitomycin-C in phakic infants with glaucoma can be associated with long term IOP control off medications and with satisfactory visual outcomes.

Abstract

Purpose: To evaluate the long-term effectiveness and safety of mitomycin-C (MMC) augmented trabeculectomy undertaken within the first two years of life for the surgical management of glaucoma.

Design: Retrospective, consecutive, non-comparative case series.

Participants: All children who underwent MMC augmented trabeculectomy within two years of birth between May 2002 and November 2012.

Methods: The medical records of 40 consecutive eyes of 26 children who underwent surgery by a single surgeon were reviewed. Data collected during routine clinical care were analyzed.

Main Outcome Measures: Assessment of clinical outcomes included intraocular pressure (IOP), final visual acuity, bleb morphology, surgical complications (early and late), postoperative interventions and further glaucoma surgery performed. Surgical success was defined as $5mmHg \le final IOP \le 21mmHg$, with anti-glaucoma medications (qualified success) and without (complete success), stable ocular dimensions and optic disc cupping, no further glaucoma surgery (including needling) or loss of light perception. Surgical outcomes were evaluated using Kaplan-Meier life-table analysis.

Results: 40 eyes of 26 children were studied over a mean follow up period of 62.8 months. The majority of cases (80%) were primary congenital glaucomas following failed goniotomy surgery. Cumulative probabilities of survival at 1, 5 & 7 years were 78%, 67% and 60% respectively. Of eyes regarded as successful, 96% (25/26 eyes) had controlled IOP off topical medication, and 44% achieved visual acuity of 20/40 or better. Only one of the 40 eyes developed a cystic avascular bleb with all the other eyes being non-cystic in nature (diffuse and elevated or flat) at final follow up. Sixty-four percent (9/14 eyes) of cases regarded as failures ultimately underwent glaucoma drainage device implantation.

Conclusions: Contemporary pediatric trabeculectomy technique augmented with MMC is an effective procedure in the management of glaucoma within the first two years of life, as shown by the successful long-term outcomes and low incidence of sight threatening complications. Trabeculectomy, following failed goniotomy surgery, or as a primary surgical intervention may offer a phakic infant with glaucoma an excellent opportunity to achieve long-term control of intraocular pressure off medications and be associated with optimal visual outcomes.

1 Introduction

2 Childhood glaucoma is an uncommon disorder characterized by elevated intraocular 3 pressure (IOP) related damage to the eye that can be caused by a diverse group of conditions. The ultimate therapeutic goal in children with glaucoma is to provide a lifetime of 4 5 vision, for which successful control of IOP is crucial. Medical therapy plays an important role 6 in controlling IOP but the mainstay of treatment is surgery, which usually needs to be 7 repeated¹⁻⁴. Surgical intervention is often the case for glaucoma presenting in infancy, that is 8 within the first two years of life. The surgical procedure of choice is largely determined by the 9 type of glaucoma and may be further influenced by factors such as corneal clarity and the surgeon's experience and practice. The outcomes and longevity of surgical interventions 10 may have a significant impact upon the future quality of life of both children and their 11 12 families⁵.

13

Primary congenital glaucoma (PCG) is the commonest glaucoma in infancy^{1, 4} for which 14 angle surgery (goniotomy or trabeculotomy) is widely regarded as the primary surgical 15 intervention of choice⁶ due to successful reported outcomes⁷⁻⁹. Poorer outcomes from angle 16 surgery are usually reported for secondary childhood glaucomas^{10, 11}. Traditionally, 17 trabeculectomy was indicated following failed angle surgery. However, trabeculectomy 18 surgery in children is especially challenging as it is less successful when compared to 19 adults^{12, 13} because of a vigorous healing response¹⁴. This has necessitated the use of 20 adjunctive anti-scarring agents such as mitomycin-C (MMC) but at the cost of an increased 21 risk of potentially serious complications such as hypotony and bleb related problems. ¹⁵⁻¹⁹ 22 However even with MMC, the literature suggests disappointing outcomes for trabeculectomy 23 in infants (especially less than one year of age) when compared to older children^{15, 16, 18, 20} 24 and also when compared to glaucoma drainage devices (GDD)²¹. GDD in children carry a 25 significant risk of tube related problems such as tube-cornea touch in up to 26% cases²¹⁻²³ 26 and tube migration or extrusion often necessitating the need for further tube related surgery 27

in up to a third of cases^{3, 21}. Consequently, there is no consensus on the optimum surgery
 following failed angle surgery⁶.

30

31 Contemporary trabeculectomy techniques involving fornix-based conjunctival dissection, 32 releasable sutures and a wide area of anti-scarring application (a technique often described as the Moorfields Safer Surgery System)^{24, 25} have evolved over the past 15 years with the 33 34 aim of encouraging posterior aqueous flow and the development of diffuse drainage blebs. These changes were developed to reduce the high incidence of sight threatening 35 complications, particularly bleb related problems, in children and subsequently applied to 36 adult surgery. ^{26, 27} The aim of this study was therefore to evaluate the long-term safety and 37 effectiveness of this surgical technique in infants undergoing trabeculectomy within the first 38 39 two years of life.

40

41 Patients and Methods

The protocol for this project was granted institutional review board approval by the Clinical 42 43 Audit Assessment Committee of Moorfields Eye Hospital. A retrospective case note review 44 was performed on the records of all children aged two years or younger that underwent 45 MMC augmented trabeculectomy by a single surgeon (MP) between May 2002 and November 2012. Some children underwent sequential surgery to both eyes but no 46 simultaneous bilateral surgery was performed. In these situations, each individual eye was 47 48 regarded as a separate data entity for the purpose of analysis. All cases had a minimum of 49 12 months of follow up.

50

51 Standard Surgical Technique

52 The surgical procedure involved the creation of a superior fornix-based conjunctival peritomy 53 and a rectangular (5mm x 4mm) lamellar scleral flap with a crescent blade at the 12 o' clock 54 position. Due to the very elastic nature of the infantile sclera, only short radial cuts were

55 made which enabled tight closure without the need to suture the radial edge of the flap whilst also encouraging posterior aqueous flow. A wide area of subconjunctival space 56 57 (approximately 3 clock hours) was then treated with MMC soaked Merocel corneal shields 58 (Beaver Visitec, UK), as was the undersurface of the scleral flap with a tear film strip (Snostrips, Chauvin Pharmaceuticals Limited, UK) cut to size. MMC was applied at 59 60 concentrations varying between 0.1-0.5mg/ml (at surgeon's discretion dependent upon risk factors for failure) for 3 minutes before irrigation with 20ml of balanced salt solution. 10-0 61 62 nylon (Alcon, UK) was used to preplace intralamellar scleral sutures, with a fixed suture at each corner and two releasable sutures at the posterior edge of the scleral flap. Following 63 insertion of an anterior chamber (AC) maintainer (Lewicky, Beaver Visitec UK), the AC was 64 entered at the anterior edge of the scleral bed. A 500µm sclerostomy was created with a 65 Khaw Descemet membrane punch 7-101 (Duckworth & Kent, UK) followed by a surgical 66 iridectomy. Further sutures were placed in the scleral flap, as required, with the aim of 67 68 achieving no aqueous flow through the flap at the end of procedure. Tenonectomy was not performed. The conjunctiva was closed with 10-0 nylon sutures and in most cases a small 69 volume of viscoelastic (usually Provisc® (Alcon, UK)) and sterile air were injected into the 70 71 AC. Subconjunctival injections of steroid (Betamethasone) and antibiotic (Cefuroxime) were 72 given at the end of the case. All eves were patched overnight.

73

Postoperatively, all patients received daily intensive steroid drops (dexamethasone 0.1%) every 2-3 hours and ointment at night (Maxitrol – dexamethasone, neomycin sulfate and polymyxin b sulfate ointment). Topical steroids were gradually weaned over 3-5 months as dictated by the degree of conjunctival inflammation. Antibiotic drops (Chloramphenicol) four times a day were usually stopped within 2-3 weeks of surgery once all exposed sutures were removed. Cycloplegics were not routinely administered. Parents were advised to tape a plastic shield over the operated eye at night time for the first month after surgery.

81

82 **Postoperative Management**

83 All children were examined at 1 day, 1 week, three weeks and six weeks after surgery, with subsequent outpatient visits dependent upon clinical progress. Examination under Ketamine 84 anesthesia (EUA) took place at 1, 3 and 6 weeks after surgery when releasable sutures 85 86 were loosened or removed and subconjunctival steroid and/or 5-fluorouracil (5-FU) injections 87 (0.2-0.3ml of 50mg/ml solution) administered depending upon the characteristics of the bleb 88 and the degree of bleb inflammation. Measurements of corneal diameter and axial length 89 were also performed. Subsequently, additional glaucoma surgery was undertaken in eyes 90 uncontrolled by glaucoma medications.

91

Visual acuity, IOP, slit lamp biomicroscopy examining bleb morphology, anterior chamber
depth, wound status and lens clarity were routinely performed along with evaluation of the
optic nerve and retina at each postoperative visit. Quantitative visual acuity was measured
when the child's age and developmental abilities allowed. IOP measurements were obtained
using either Perkins applanation tonometry under Ketamine anesthesia, rebound tonometry
(Icare, Finland) or Goldmann applanation tonometry as the children became older.
Amblyopia was appropriately treated with refractive correction and a patching regime.

99

100 Outcome Measures

101 Surgical success was defined as IOP \leq 21mmHg and \geq 5mmHg either with (gualified success) or without (complete success) topical glaucoma medications, no further glaucoma surgery 102 (including bleb needling which was considered a failure), no devastating complications or the 103 104 loss of light perception vision and stable ocular dimensions (axial length, corneal diameter) and optic disc cupping. Manipulation of the scleral flap (bleb massage), removal/adjustment 105 of releasable sutures were not considered as criteria for failure, as these comprise routine 106 107 post-surgical care with the technique employed. Complications and details of postoperative interventions following the initial trabeculectomy were noted. 108

109

110 Statistical Methods

111 Data analysis was performed using Graphpad Prism (Graphpad, USA). Demographic data were reported as the mean ± standard error with the range specified. Surgical success was 112 evaluated by Kaplan-Meier life-table analysis. Survival curves between subgroups were 113 compared using the log-rank (Mantel-Cox) test with Chi-Squared significance test. 114 115 Parameters between the groups designated success and failure were compared using either a two-tailed unpaired *t*-test with Welch's correction or else by a Mann-Whitney Test, 116 depending on whether the populations fitted a Gaussian distribution as shown by the 117 118 D'Agostino & Pearson normality test. Retrospective contingency table analysis was 119 performed using a two-tailed Fishers Exact Test. Statistical significance was considered for 120 values at p < 0.05.

121

122 **Results**

123 Patient Demographics and Preoperative Clinical Status

Forty consecutive eyes of twenty-six children were identified as having undergone MMC 124 125 augmented trabeculectomy before two years of age within the designated study period. The full patient record was available for all the cases identified and the baseline demographic 126 127 data of the group studied are summarized in Table 1. Children ranged in age from 1 to 19 128 months with a mean of 9.0 ± 0.8 months. All eyes were phakic and most had PCG that had undergone previous angle surgery in the form of goniotomy with a mean of 1.1 ± 0.1 129 130 procedures. Three eyes with PCG due to corneal edema and four eyes with secondary childhood glaucoma (2, AR anomaly and 2 aniridia) did not have goniotomies. Forty-one 131 percent of infants with PCG had goniotomy repeated when the first goniotomy had reduced 132 the IOP but to an unsatisfactory level. None of the secondary glaucoma cases had angle 133 surgery repeated. The mean preoperative IOP was 24.2 ± 0.7 mmHg using an average of 134 2.1 ± 0.2 glaucoma medications, with no children receiving pre-operative acetazolamide. 135 The population was predominantly white but 23% were of black descent. 136

137

138 Surgical Procedure and Follow-up Period

There was a standard surgical approach in all cases as detailed above, with intraoperative MMC administered at a mean concentration of 0.22 ± 0.02 mg/ml (range, 0.1 - 0.5mg/ml). Eighty-three percent of cases had either 0.1 - 0.2 mg/ml concentration of MMC during surgery. Higher doses of MMC, ie. 0.5mg/ml, were used in children of Black or Middle Eastern descent only. The mean duration of follow up in successful cases was 72.9 ± 5.7 months (range, 26-129 months) and failure was observed at a mean of 29.0 ± 8.2 months (range, 1-90).

146

147 Surgical outcomes

A summary of the postoperative care and outcomes at the final follow up for groupsdesignated as success or failure is shown in Table 2.

150

Twenty-six of forty eyes (65.0%) were considered successful at the time of last follow up, of 151 which 62.5% (25/40 cases) were regarded as a complete success and 2.5% (1/40 cases) a 152 qualified success with the use of topical medication. The mean postoperative IOP at the last 153 154 follow up visit for all successful eyes was 11.9 ± 0.7 mmHg with a mean reduction of 48.8% \pm 4.0% from the preoperative baseline. Eyes classed as failures had a mean IOP of 23.4 \pm 155 1.2 mmHg at the time of failure and achieved a mean final IOP of 14.5 ± 1.0 mmHg with a 156 38.4% ± 5.1% reduction from baseline after additional surgery. In addition to the IOP 157 reading, glaucoma progression was determined by clinical signs and biometric parameters. 158 Nine out of the fourteen failures had releasable sutures removed within the first 6 weeks and 159 in seven this was also associated with needling. There was no significant difference 160 between the dose of MMC, duration of postoperative topical steroids, the number of EUAs, 161 162 5-fluorouracil (5-FU) or steroid injections administered to those deemed successful and those considered failures. 163

164

165 Kaplan-Meier life-table analysis (Figure 1) demonstrated a mean cumulative probability of success (95% confidence interval) at 6 months and 12 months (1 year) of 0.80 (0.64-0.89) 166 and 0.78 (0.61-0.88) respectively. The cumulative probabilities of success at 60 months (5 167 168 years) (modelled on 18 eyes) and at 87 months (7.3 years) (modelled on 9 eyes) after 169 surgery were 0.67 (0.49-0.80) and 0.60 (0.38-0.76) respectively. When analyzed according 170 to age at surgery, there was a trend towards greater success rates at the end of follow up observed in those twelve months or younger (70.4%) compared to of those over twelve 171 172 months of age (53.8%). There was no difference in underlying diagnosis between the two 173 groups. Life-table analysis comparing outcomes of cases of primary congenital glaucoma to 174 those with secondary childhood glaucoma showed no significant difference in survival 175 between these etiologies over the course of follow up (Figure 2).

176

177 Data from all eyes (including 14 children with both eyes included in the study) were used for analysis. There is potential for introducing bias by analyzing fellow eyes as independent 178 entities. In order to address this, we performed Cox Regression allowing for clustering, 179 180 which produced similar results to those found ignoring non independence. Of the 14 children 181 who had two eyes included in the study, failure was observed in both eyes in 2 children, 182 success was observed in both eyes in 5 children. The remaining children failed in one eye but were successful in their fellow eye. A test for symmetry was conducted (p=0.7) indicating 183 little evidence of an association (albeit with low power). These observations would suggest 184 that our findings are robust to non-independence and justify the inclusion of data from all 185 eyes in the analyses presented. 186

187

Final visual acuity in all eyes studied was 0.69 ± 0.1 with 34.2% achieving the equivalent of 20/40 or better, 89.5% seeing 20/200 or better and with no cases of loss of light perception. Almost half the children with successful outcomes had visual of acuity of 20/40 or better.

191

192 Surgical Complications and Postoperative Interventions

193 There were no recorded cases of hyphema, flat AC, early or late bleb leak, chronic hypotony, endophthalmitis or retinal detachment observed in this series. Choroidal effusions 194 in the presence of a shallow AC and low IOP were observed in four cases (10%) with B-scan 195 196 ultrasound routinely performed at one week after surgery. Only one of the cases was with 197 the use of MMC 0.5mg/ml. Two cases resolved following intracameral viscoelastic injection, 198 one case did not resolve following intracameral viscoelastic injection and underwent re-199 suturing of the scleral flap and the fourth resolved with conservative management. All four 200 cases went on to have a successful outcome.

201

Only one of the 40 eyes developed a cystic avascular bleb with all the other eyes being noncystic in nature (diffuse and elevated or flat). This specific case also suffered blebitis ten
years after trabeculectomy although it responded well to topical and systemic antibiotic
treatment alone with no change in IOP control or visual acuity. Diffuse, elevated bleb
morphology was noted in 63% of eyes (25 eyes) and 35% (14 eyes) had a flat appearance,
of which 86% (12 eyes) were observed in eyes classes as failures.

208

209 The presence of cataract, usually a small posterior subcapsular cataract, was noted in 20% 210 (8/40) of all eyes across the study group. The presence of cataract was observed in 11.5% (3/26) eyes) in the group deemed to be successful at the end of follow up at a mean of 33.7 211 \pm 14.4 months after trabeculectomy surgery. None of these patients required cataract 212 surgery as their vision was not thought to have been significantly impacted by the cataract to 213 warrant surgery (one case had visual acuity of 0.1 and the other 2 cases were unchanged at 214 215 0.8 and 0.9). The majority of observed cataract formation (5/8 cases), including a single case that required surgery, occurred in the failure group at a mean of 56.4 ± 10.5 months 216 after trabeculectomy surgery. In these cases, cataract development occurred after further 217 glaucoma surgeries in all cases (3 cases of needling followed by Baerveldt tube insertion, 1 218

case of needling followed by repeat trabeculectomy with MMC 0.5mg/ml adjacent to theoriginal, 1 case of needling followed by cyclodiode laser).

221

222 Reasons for Failure

223 Postoperative interventions across the study group are summarized in Table 3. The fourteen eyes that failed all did so because of uncontrolled IOP requiring further intervention. All eyes 224 that were considered as failures, were due to bleb needling being performed. These were 225 226 performed at a mean 28.2 ± 7.5 months after trabeculectomy with an average of two needlings performed per eve. Needling alone controlled the IOP in only 21.4% (3/14 eves) of 227 cases. Ultimately, after failed needlings (11/14 eyes), eight eyes underwent Baerveldt 228 229 implant insertion, one eye underwent a repeat trabeculectomy with MMC 0.5 mg/ml, one eye 230 required cyclodiode laser treatment and one eye underwent cyclodiode laser followed by 231 Baerveldt implant insertion. There was a significant association with bleb needling and further glaucoma surgery being performed (p < 0.0001). However despite this group being 232 regarded as failures, they did achieve a mean final IOP of 14.5±1.0 mmHg with a mean 38.4 233 234 \pm 5.1% reduction of IOP from baseline with no loss of light perception vision, indicating that 235 needling procedures and subsequent surgeries were largely successful in the restoration of 236 intraocular pressure control.

237

238 **Discussion**

Trabeculectomy has traditionally been the procedure of choice after failed angle surgery to control IOP in children. But in contrast to adults, trabeculectomy surgery in children is associated with poorer outcomes^{12, 13} due to a more aggressive healing response¹⁴ and the potential challenges of reduced compliance and lack of co-operation with examination. Nonetheless, success of MMC trabeculectomy in children has been reported to be 59-95% (IOP \leq 21mmHg) with short follow up of 2 years or less^{15-18, 20, 28} reducing to 55% after 6 years mean follow up²⁹. All these studies are retrospective which makes comparison difficult

as success is influenced potentially by a number of factors such as: definition of success,
patient's age and race, case mix (primary and secondary glaucomas), inclusion of non
phakic patients, previous surgery, surgical technique, dose and duration of MMC, use of 5FU post operatively and duration of follow up.

250

251 In a number of studies, infancy has been shown to be a significant risk factor for failure. 252 Reported outcomes of trabeculectomy in infants less than one year of age vary between 15- $43\%^{15, 16, 18, 20}$. Beck *et al*²⁰ reported that being aged less than 1 year at the time of surgery 253 254 was associated with almost a six-fold risk of failure. For infants less than 2 years of age, Beck et $a \ell^{1}$ reported a cumulative success rate of 36% (IOP < 23mmHg with medications) in 255 256 24 eyes at 1 year which dropped to only 19% at 6 years in a group with both primary and secondary childhood glaucoma which included aphakic and pseudophakic patients. In a 257 258 larger series, AI Hazmi et al described a success rate of 39% (IOP < 21mmHg without topical medications) in 66 eyes (unreported follow up) in a study population mostly of PCG 259 260 patients from the Middle East¹⁵.

261

In comparison, our long-term outcomes of trabeculectomy with MMC for glaucoma
presenting in infants less than 2 years of age are more encouraging, with a cumulative
probability of success at one and seven years of 78% and 60% respectively. Almost all
successful cases (25/26; 96%) were not using topical IOP lowering medications at final
follow up. In infants less than one year of age, 70% were successful at the end of follow up.

The significant difference in outcomes of our study compared to published reports may
relate to a number of factors. Our study group was predominantly white, PCG cases and
included no patients with aphakia /pseudophakia or previous surgery involving the
conjunctiva, both known to be significant risk factors for trabeculectomy failure^{13, 20, 30-33}.
The pre-operative IOP in our series was lower than in comparable series which may have
contributed to improved outcomes. Furthermore surgical technique, namely MMC treatment

under the scleral flap also performed by other authors^{15, 18} and close post-operative 274 management with further subconjunctival 5-FU and steroid may have also played a role. It is 275 likely the intensive post-operative bleb management achieved early diffuse posterior 276 277 aqueous flow, which contributed to successful long-term outcomes. Although it could be 278 argued that a significant number of EUAs were necessary, this has to be seen within the 279 context of overall results and that in successful cases (65%) one operation was all that was 280 necessary to achieve glaucoma stability over the duration of follow up. In comparison, Taylor 281 and colleagues¹ describe children with PCG (117 patients) requiring on average of 4.3 ± 3.8 (range 0-23) operations over a 20 year observation period to manage their glaucoma. 282

283

Trabeculectomy surgery in young children has fallen out of favor not only because of 284 reported poor outcomes but also because of the association with significant surgical 285 complications including flat anterior chambers (10%), choroidal effusions (22%), 286 287 suprachoroidal hemorrhage, retinal detachments and phthisis^{18, 20}. In particular, thin avascular, cystic blebs commonly occurred,^{16,18} predisposing to bleb related infection such 288 as endophthalmitis (5-8%)^{20, 29}, and chronic late, bleb leaks (23%)¹⁶. As a consequence, 289 contemporary pediatric trabeculectomy techniques have evolved in recent years from those 290 291 used by comparative papers (e.g. limbus-based conjunctival flap and fixed sutures) with the aim of reducing the burden of complications.^{24, 25,27} All cases in this series were performed 292 using a standardized technique based on the Moorfields Safer Surgery System ^{24, 25} aimed at 293 achieving posteriorly directed aqueous flow. Specific modifications for pediatric 294 295 trabeculectomies include limited radial cuts to avoid anterior limbal flow and excessive flow 296 through the flap, MMC treatment under the scleral flap as well as the subconjunctival tissue and the use of an AC maintainer in all cases. 297 298

In our study the commonest early complication was choroidal effusion at one week after
surgery in 10% (4/40 eyes), which is lower than the published literature which ranges from

17-23%.^{16, 20, 21} Susanna *et al.*¹⁸ reported a 5% rate of choroidal detachment but suspected it
was higher some eyes with shallow anterior chambers were not fully dilated when examined.
Our observed rate of cataract development in the cohort with successful outcome (11.5% none requiring surgery) was comparable to the existing literature for the same duration of
follow up²¹.

306

The accepted alternative to trabeculectomy following failed angle surgery is the insertion of a 307 308 glaucoma drainage device (GDD). Only a few studies specifically evaluate the performance of GDD in the infant population. Success rates at one year are reported at 74-87%^{21, 34} with 309 53% survival at 6 years after surgery²¹. Our trabeculectomy outcomes are comparable 310 although direct comparison is difficult due to the presence of aphakic glaucoma cases in 311 312 these populations. However the major difference between our findings and those reported 313 following tube surgery is the significant associated complications often requiring surgical revision. Beck et al reported 45.7% of eyes with a GDD required one or more operations due 314 to a complication related to the implant (most commonly tube corneal touch and exposure), 315 316 in contrast to 12.5% of eyes in trabeculectomy group²¹. Tube malposition, erosion and 317 endophthalmitis are consistently reported with greater frequency in the pediatric compared to adult population ³. Tube malposition requiring further surgery has been reported in 26-318 35% of cases^{21, 34}. These studies also reported corneal decompensation (9%), vitreous 319 320 hemorrhage (7%), endophthalmitis (7%) and retinal detachment (7%) following GDD surgery. Overall, complications in our series were fewer than reported in comparable 321 literature following trabeculectomy and glaucoma drainage device surgery. This is important 322 as the technique is simple and does not require expensive special equipment. Furthermore 323 of significance, the need for medications appears to be higher following GDD compared to 324 trabeculectomy.²⁰ In one study, only 14% of infants undergoing GDD surgery achieved IOP 325 control without topical medications³⁴ compared to 62.5% (25/40) of our trabeculectomy 326 327 cases.

328

Criteria for success in glaucoma are largely based on IOP related parameters and the absence of serious complications. However, the preservation of visual function is the goal in these children and is influenced by factors other than IOP, such as corneal clarity, refractive status and amblyopia which must also be addressed. In our study, final overall visual acuity outcomes of 34.2% seeing 20/40 or better, 89.5% seeing 20/200 or better and no cases of loss of light perception were very encouraging and comparable to other published reports.³⁵

This study is limited by the retrospective nature of the analysis and with the study population comprising predominantly cases of primary congenital glaucoma. A randomized, multicentre trial comparing MMC trabeculectomy and GDD would be of interest, as would a study on the optimal MMC application method, concentration and duration.

340

341 In conclusion, this study demonstrates that MMC augmented trabeculectomy using simple contemporary trabeculectomy techniques is an effective option in the management of 342 glaucoma within the first two years of life, as shown by the successful long-term outcomes 343 344 and low incidence of sight threatening complications. After failed goniotomy surgery or as 345 primary surgery for phakic secondary childhood glaucoma cases, trabeculectomy may offer an infant with glaucoma an excellent opportunity to achieve long-term control of intraocular 346 pressure off medications and optimal visual outcomes. The close post-operative monitoring 347 and need for regular EUA required to achieve these results in comparison to GDD surgery is 348 balanced by the significantly lower surgical re-intervention rate and dependence on 349 350 medication for IOP control. Should failure occur later in life, the opportunity for GDD still exists and the potential complications of such surgery will be delayed, perhaps beyond the 351 more critical period of visual maturation. 352

353

354 **References**

355

Taylor RH, Ainsworth JR, Evans AR, Levin AV. The epidemiology of pediatric
 glaucoma: the Toronto experience. J aapos 1999;3(5):308-15.

Aponte EP, Diehl N, Mohney BG. Medical and surgical outcomes in childhood
 glaucoma: a population-based study. J aapos 2011;15(3):263-7.

360 3. Chen TC, Chen PP, Francis BA, et al. Pediatric glaucoma surgery: a report by the 361 american academy of ophthalmology. Ophthalmology 2014;121(11):2107-15.

Papadopoulos M, Cable N, Rahi J, Khaw PT. The British Infantile and Childhood
 Glaucoma (BIG) Eye Study. Invest Ophthalmol Vis Sci 2007;48(9):4100-6.

364 5. Zhang XL, Du SL, Ge J, et al. [Quality of life in patients with primary congenital
365 glaucoma following antiglaucoma surgical management]. Zhonghua Yan Ke Za Zhi
366 2009;45(6):514-21.

Papadopoulos M, Edmunds B, Chiang M, et al. Glaucoma Surgery in Children. In:
 Weinreb RN, Grajewski AL, Papadopoulos M, et al., eds. WGA Consensus Series 9-

369 Childhood Glaucoma Amsterdam: Kugler Publications, 2013.

370 7. Anderson DR. Trabeculotomy compared to goniotomy for glaucoma in children.
371 Ophthalmology 1983;90(7):805-6.

McPherson SD, Jr., McFarland D. External trabeculotomy for developmental
 glaucoma. Ophthalmology 1980;87(4):302-5.

Russell-Eggitt IM, Rice NS, Jay B, Wyse RK. Relapse following goniotomy for
 congenital glaucoma due to trabecular dysgenesis. Eye (Lond) 1992;6 (Pt 2):197-200.

10. Luntz MH. Congenital, infantile, and juvenile glaucoma. Ophthalmology1979;86(5):793-802.

11. Rice NSC. The Surgical Management of the Congenital Glaucomas. Australian
Journal of Opthalmology 1977;5(3):174-9.

380 12. Gressel MG, Heuer DK, Parrish RK, 2nd. Trabeculectomy in young patients.
381 Ophthalmology 1984;91(10):1242-6.

13. Inaba Z. Long-term results of trabeculectomy in the Japanese: an analysis by lifetable method. Jpn J Ophthalmol 1982;26(4):361-73.

14. Beauchamp GR, Parks MM. Filtering surgery in children: barriers to success.

385 Ophthalmology 1979;86(1):170-80.

al-Hazmi A, Zwaan J, Awad A, et al. Effectiveness and complications of mitomycin C
use during pediatric glaucoma surgery. Ophthalmology 1998;105(10):1915-20.

Freedman SF, McCormick K, Cox TA. Mitomycin C-augumented trabeculectomy with
 postoperative wound modulation in pediatric glaucoma. J AAPOS 1999;3(2):117-24.

390 17. Sidoti PA, Belmonte SJ, Liebmann JM, Ritch R. Trabeculectomy with mitomycin-C in
391 the treatment of pediatric glaucomas. Ophthalmology 2000;107(3):422-9.

- Susanna R, Jr., Oltrogge EW, Carani JC, Nicolela MT. Mitomycin as adjunct
 chemotherapy with trabeculectomy in congenital and developmental glaucomas. J
 Glaucoma 1995;4(3):98151-7.
- Waheed S, Ritterband DC, Greenfield DS, et al. Bleb-related ocular infection in
 children after trabeculectomy with mitomycin C. Ophthalmology 1997;104(12):2117-20.
- Beck AD, Wilson WR, Lynch MG, et al. Trabeculectomy with adjunctive mitomycin C
 in pediatric glaucoma. Am J Ophthalmol 1998;126(5):648-57.
- Beck AD, Freedman S, Kammer J, Jin J. Aqueous shunt devices compared with
 trabeculectomy with Mitomycin-C for children in the first two years of life. Am J Ophthalmol
 2003;136(6):994-1000.
- 402 22. Englert JA, Freedman SF, Cox TA. The Ahmed valve in refractory pediatric
 403 glaucoma. Am J Ophthalmol 1999;127(1):34-42.
- 404 23. Fellenbaum PS, Sidoti PA, Heuer DK, et al. Experience with the baerveldt implant in
 405 young patients with complicated glaucomas. J Glaucoma 1995;4(2):91-7.
- 406 24. Khaw PT, Chiang M, Shah P, et al. Enhanced trabeculectomy: the Moorfields Safer
 407 Surgery System. Dev Ophthalmol 2012;50:1-28.
- 408 25. Khaw PT, Wilkins MR, Shah P. Glaucoma Surgery. In: Easty D, Sparrow J, eds.
- 409 Oxford Textbook of Ophthalmology: Oxford University Press, 1999.
- 410 26. Solus JF, Jampel HD, Tracey PA, et al. Comparison of limbus-based and fornix-
- 411 based trabeculectomy: success, bleb-related complications, and bleb morphology.
- 412 Ophthalmology 2012;119(4):703-11.
- 413 27. Wells AP, Cordeiro MF, Bunce C, Khaw PT. Cystic bleb formation and related
- complications in limbus- versus fornix-based conjunctival flaps in pediatric and young adult
- trabeculectomy with mitomycin C. Ophthalmology 2003;110(11):2192-7.
- 416 28. Mandal AK, Walton DS, John T, Jayagandan A. Mitomycin C-augmented
- trabeculectomy in refractory congenital glaucoma. Ophthalmology 1997;104(6):996-1001;discussion 2-3.
- 419 29. Giampani J, Jr., Borges-Giampani AS, Carani JC, et al. Efficacy and safety of
- trabeculectomy with mitomycin C for childhood glaucoma: a study of results with long-term
- 421 follow-up. Clinics (Sao Paulo) 2008;63(4):421-6.
- 422 30. Azuara-Blanco A, Wilson RP, Spaeth GL, et al. Filtration procedures supplemented
 423 with mitomycin C in the management of childhood glaucoma. Br J Ophthalmol
- 424 1999;83(2):151-6.
- 425 31. Mandal AK, Bagga H, Nutheti R, et al. Trabeculectomy with or without mitomycin-C
- 426 for paediatric glaucoma in aphakia and pseudophakia following congenital cataract surgery.
- 427 Eye (Lond) 2003;17(1):53-62.

- 32. Broadway DC, Grierson I, Hitchings RA. Local effects of previous conjunctival
 incisional surgery and the subsequent outcome of filtration surgery. Am J Ophthalmol
 1998;125(6):805-18.
- 33. Dietlein TS, Jacobi PC, Krieglstein GK. Prognosis of primary ab externo surgery for
 primary congenital glaucoma. Br J Ophthalmol 1999;83(3):317-22.
- 433 34. Almobarak F, Khan AO. Complications and 2-year valve survival following Ahmed
- 434 valve implantation during the first 2 years of life. Br J Ophthalmol 2009;93(6):795-8.
- 435 35. Biglan AW. Glaucoma in children: are we making progress? J AAPOS 2006;10(1):7-

436 21.

437

Tables and Figures

440	Table 1. Baseline Demographic Information		
441			
442	Patients	26	
	Eyes	40	
443	Age (range (mean ± SE))	1 – 19 months (9.0 ± 0.8 months)	
	Number of previous goniotomies (mean, SE)	1.1 ± 0.1	
444	Diagnosis (n, %)		
445	Primary Congenital Glaucoma	32 (80%)	
	Axenfeld-Rieger Anomaly	4 (10%)	
446	Aniridia	2 (5%)	
-	Naevus of Ota	1 (2.5%)	
447	Cutis Marmorata Telangectasia	1 (2.5%)	
448	Ethnicity/Race (n, %)		
	White	26 (65%)	
449	Black	9 (22.5%)	
	Asian	3 (7.5%)	
450	Middle Eastern	1 (2.5%)	
	Mixed	1 (2.5%)	
451	Number of topical pre-operative medications	2.1 ± 0.2	
452	(mean, SE)		
	Pre-operative IOP (mean, SE)	24.2mmHg ± 0.7	
453	SE= standard error IOP= intraocular pressure		
454	·		

Table 2. Summary of Final Follow up					
	Total	Success	Failure		
Eyes	40	26 (65%)	14 (35%)		
Time to final follow up	62.8 ± 5.7	72.9 ± 5.7	29.0 ± 8.2 (†***)		
(months)	(Range 1-129)	(Range 26-129)	(Range 1-90)		
Mean concentration of MMC	0.22 (range 0.1-	0.22 (range 0.1-	0.23 (range 0.1-		
(mg/ml)	0.5)	0.5)	0.5)		
Number of EUAs	3.6 ± 0.2	3.5 ±0.2	3.9 ± 0.3		
Number of Needlings	0.7 ± 0.2	0	1.9 ± 0.2(†**)		
Releasable Sutures Removed/Adjusted	11/40 (27.5%)	2/26 (7.7%)	9/14 (64.3%)		
Number of Steroid Injections	2.0 ± 0.2	1.8 ± 0.2	2.5 ± 0.4		
Number of 5-FU injections	2.1 ± 0.2	1.8 ± 0.2	2.6 ± 0.4		
Duration of postoperative topical steroids (months)	3.2 ± 0.3	3.1 ± 0.3	3.4 ± 0.5		
IOP at Failure (mmHg)			23.4 ± 1.2		
Final IOP (mmHg)	12.8 ± 0.6	11.9 ± 0.7	14.5 ± 1.0 (‡*)		
Mean % IOP Reduction	45.2% ± 3.2	48.8% ± 4.0	38.4% ± 5.1(†*)		
from Baseline					
Final VA (logMAR)	0.69 ± 0.1	0.41 ± 0.1	1.2 ± 0.3 (†**)		
20/40 or better	34.2% (13/38)	44.0% (11/25)	15.4% (2/13)		
20/200 or better	89.5% (34/38)	92.0% (23/25)	69.2% (9/13)		

457 Data shown as mean ± standard error

Table 2. Summary of data at final follow up denoting observations of the total sample (40460eyes), eyes classified as having successful outcomes and eyes classified as failure. The461populations of successful eyes and those classified a failure were tested for normality using462the D'Agostino & Pearson normality test and compared with a two-tailed unpaired t-test with463Welch's correction (‡) if normality was shown else with a Mann-Whitney test (†). Observed464significant differences are indicated in the table (*** *p*<0.0004; ** *p*<0.0032; * *p*<0.04).</td>465(EUA = Examination under anesthesia; 5-FU = 5-Fluorouracil; MMC = Mitomycin-C; VA =

466 visual acuity; IOP = intraocular pressure)

467	Table 3. Post-ope	Table 3. Post-operative Surgical Interventions			
468	Scleral flap resuture	1/40 (2.5%)			
469	Bleb needling	12/40 (30.0%)			
470	Repeat Trabeculectomy	1/40 (2.5%)			
	Cyclodiode Laser	2/40 (5.0%)			
471	Aqueous Shunt Insertion	9/40 (22.5%)			
472					
Table 3 . Summary of postoperative procedures performed across all eyes during the follow					
474	up period. A single case of early hypotony unresponsive to an anterior chamber injection of				
475	viscoelastic required scleral flap re-suture and went on to be a success.				
476					
477					
478					

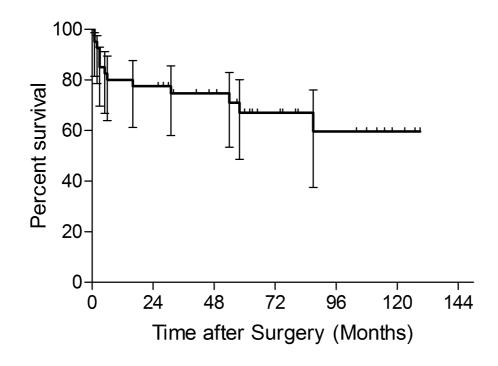

Figure 1. Cumulative surgical success after Mitomycin augmented trabeculectomy in infants
by Kaplan-Meier life-table analysis. Plotted is the probability of success vs follow-up time
(error bars represent the 95% confidence interval). Mean cumulative probabilities of success
(95% confidence interval) at 6 months and 12 months (1 year) were 0.80 (0.64-0.89) and
0.78 (0.61– 0.88) respectively. The cumulative probabilities of success at 60 months (5
years) and at 87 months (7.3 years) after surgery were 0.67 (0.49–0.80) and 0.60 (0.38–
0.76) respectively.

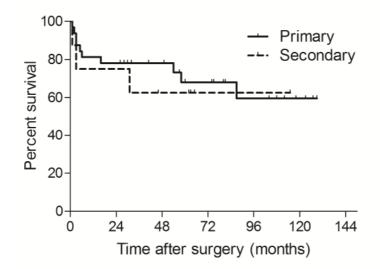

Figure 2. Cumulative surgical success by etiology after Mitomycin augmented

492 trabeculectomy in infants by Kaplan-Meier life-table analysis. Plotted is the probability of

493 success vs follow-up time for primary congenital glaucoma (solid line) and secondary

494 glaucomas (dotted line). The two curves were not significantly different when compared

495 using the log-rank (Mantel-Cox) test.